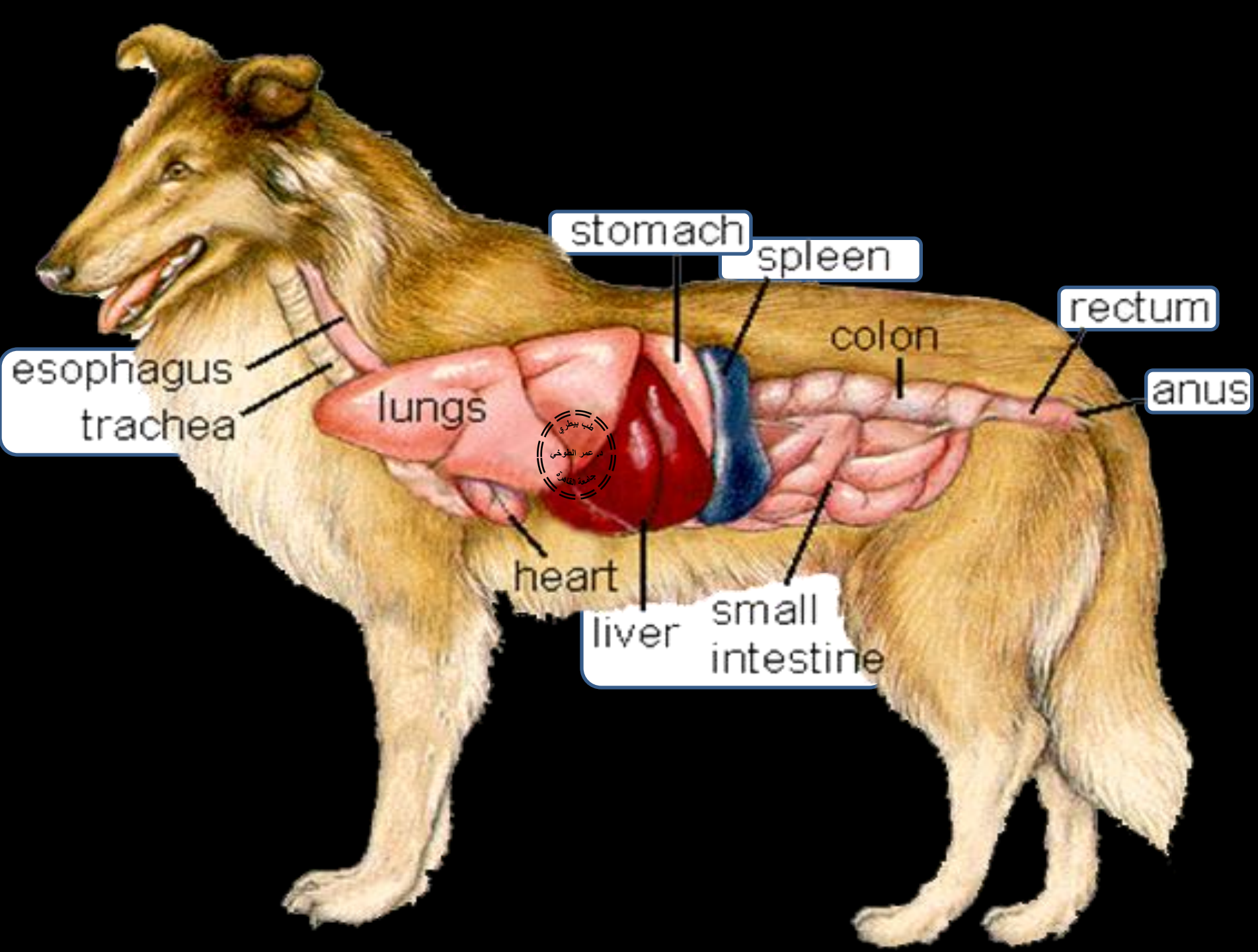
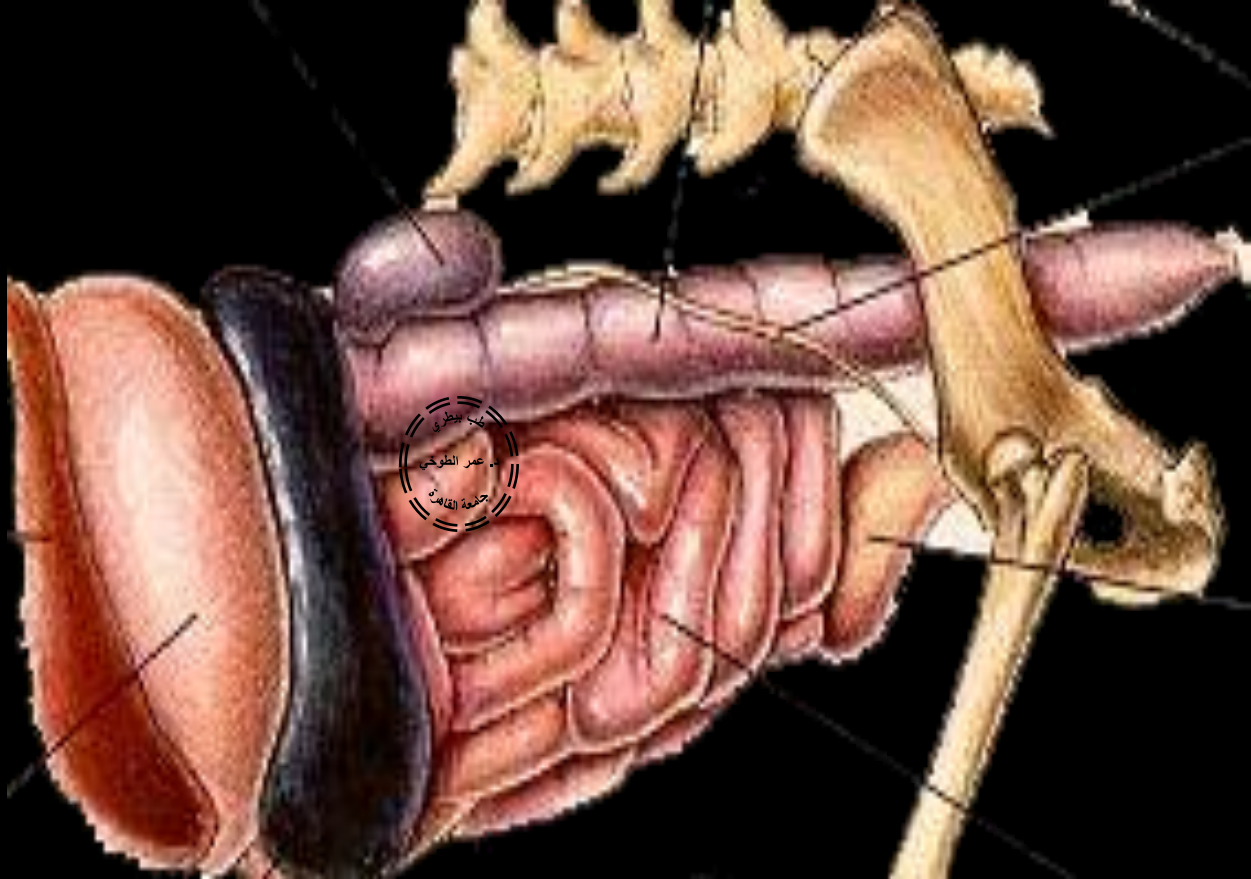
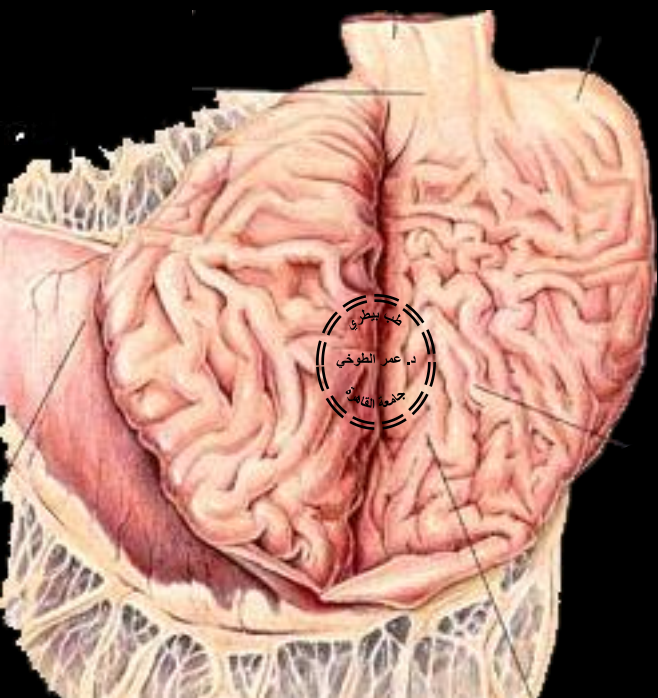
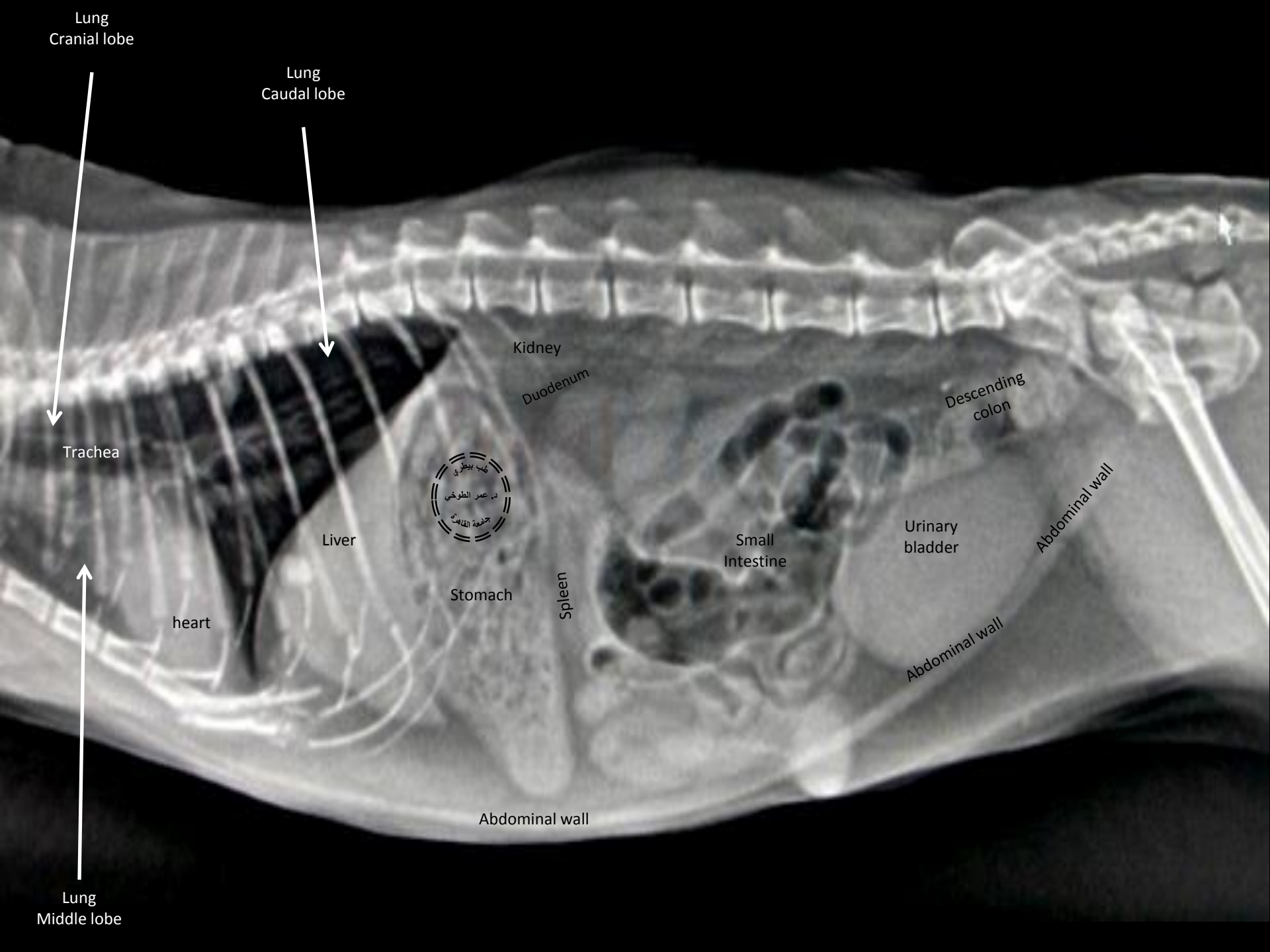








Lung
Cranial lobe

Lung
Caudal lobe

Trachea

Liver

heart

Kidney

Duodenum

Stomach

Spleen

Small
Intestine

Descending
colon

Urinary
bladder

Abdominal wall

Abdominal wall

Abdominal wall

Lung
Middle lobe

Esophagus





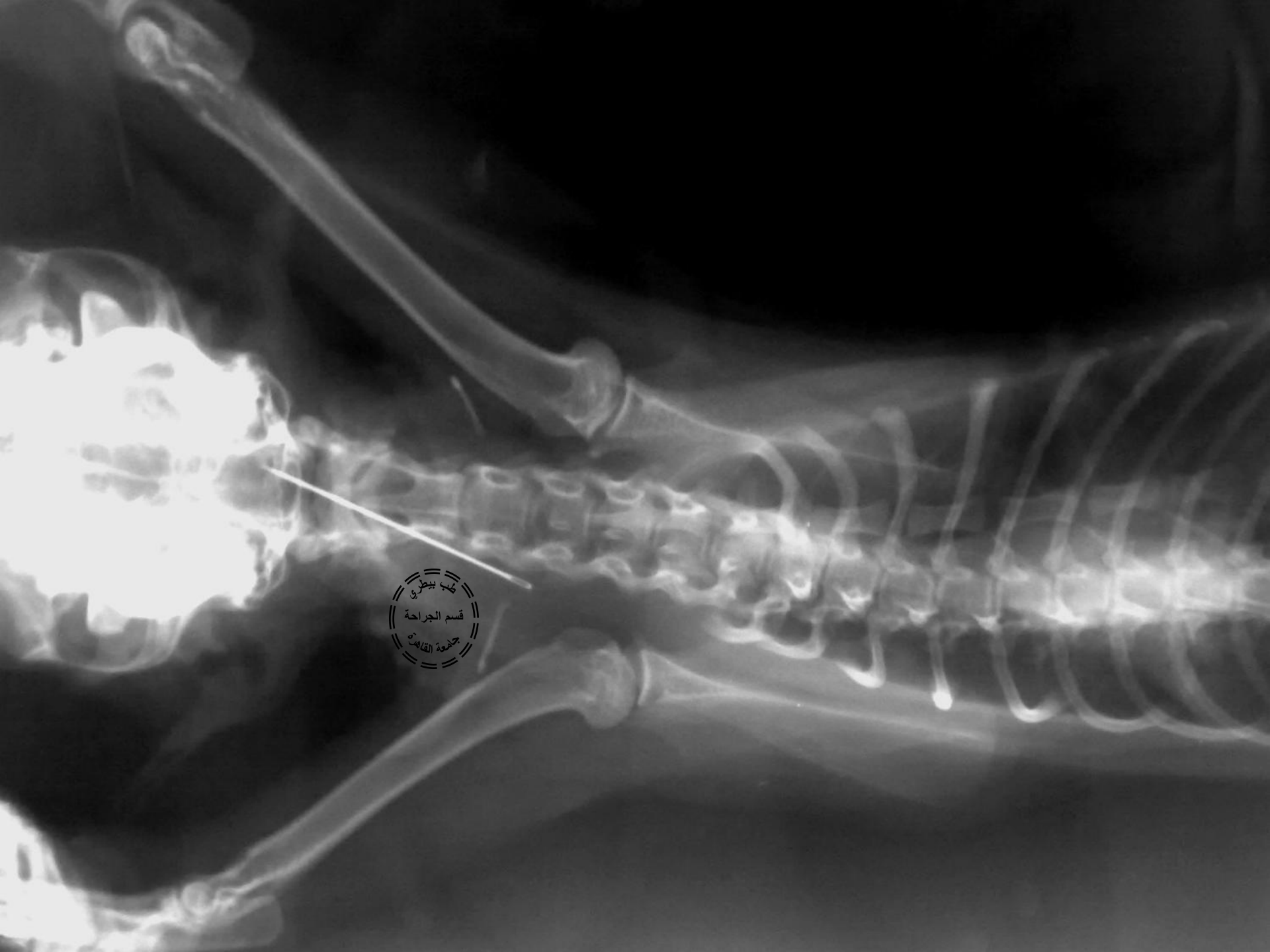

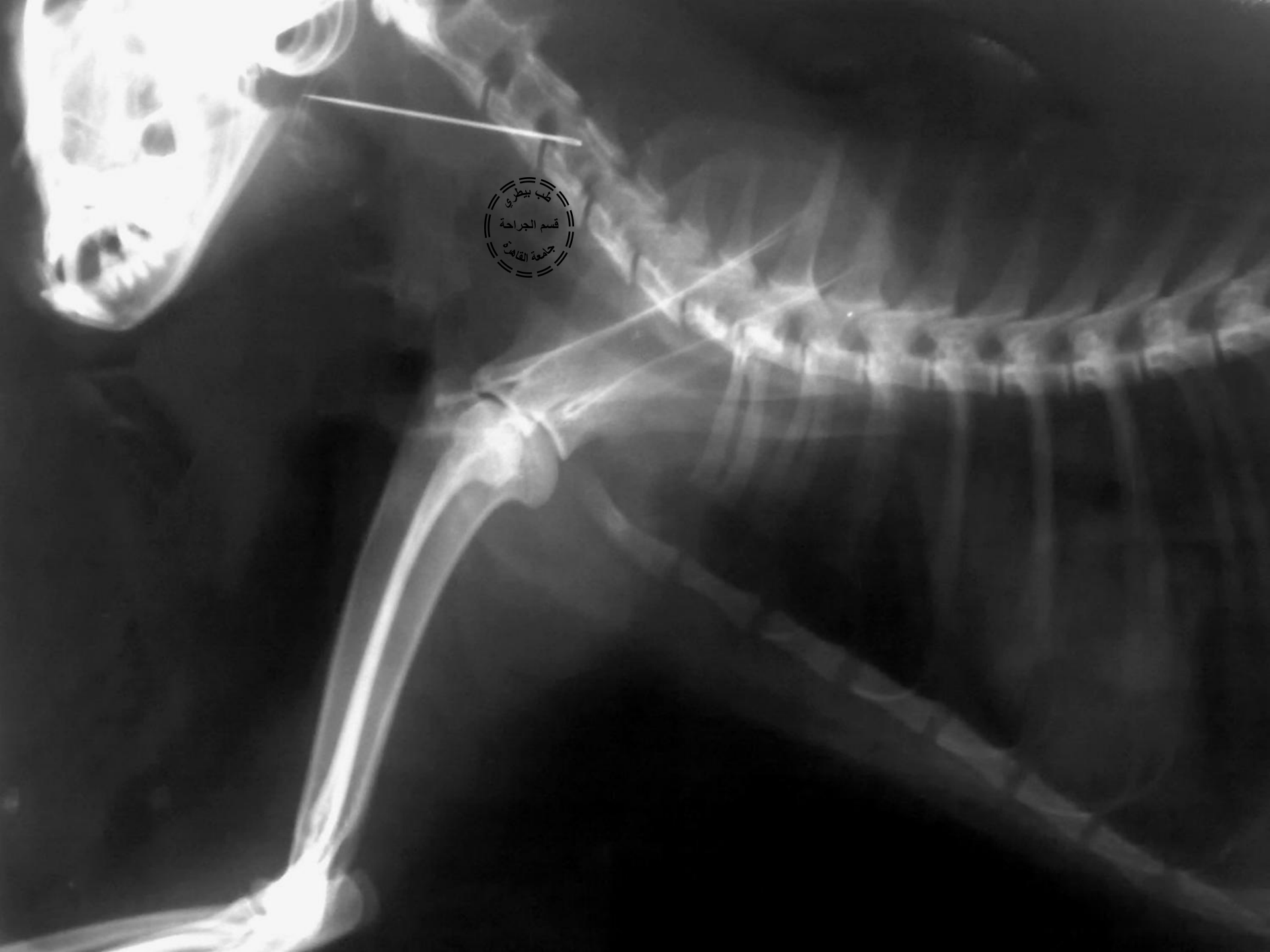

كلية بيطرية
قسم الجراحة
جامعة القاهرة





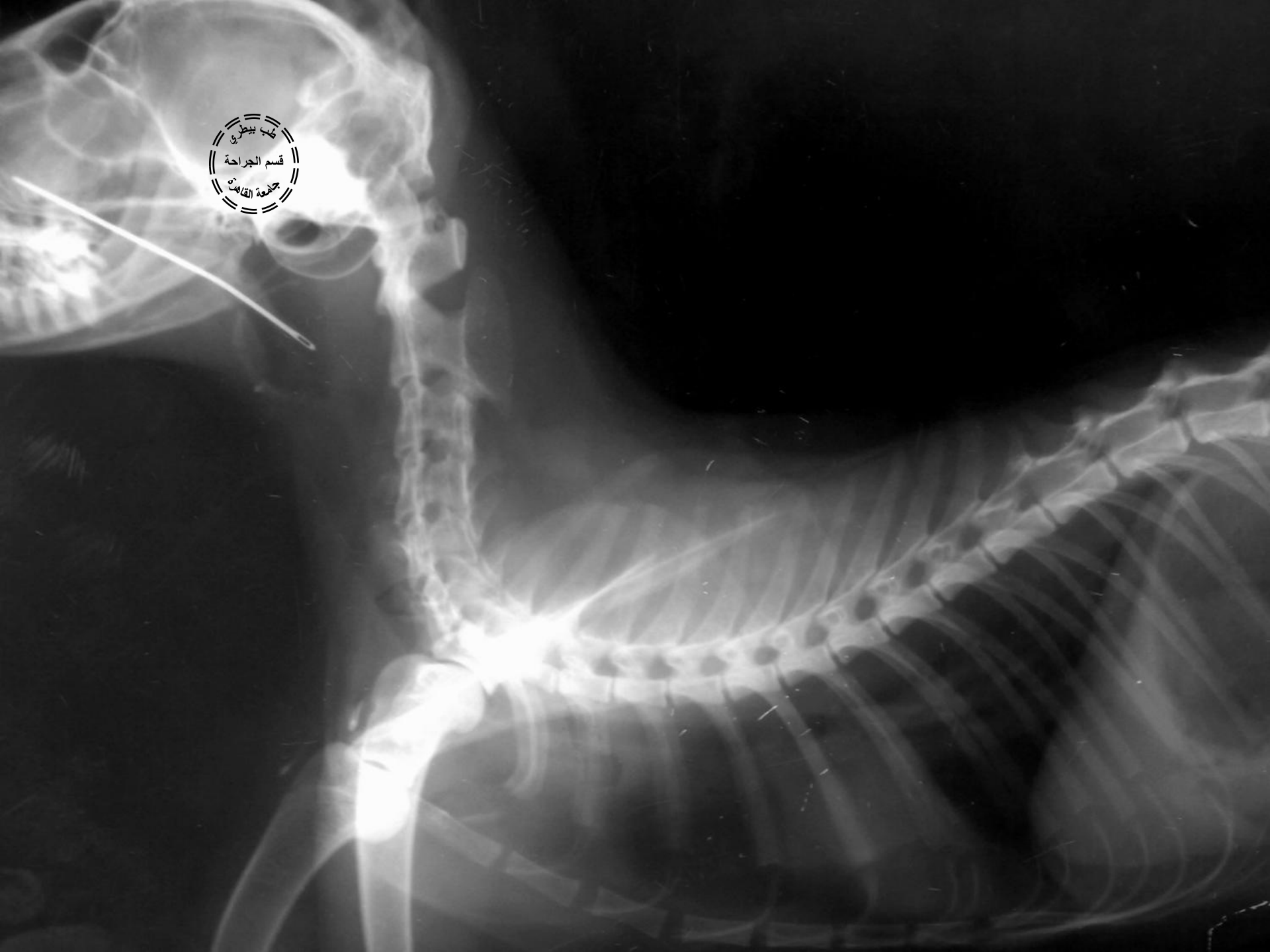

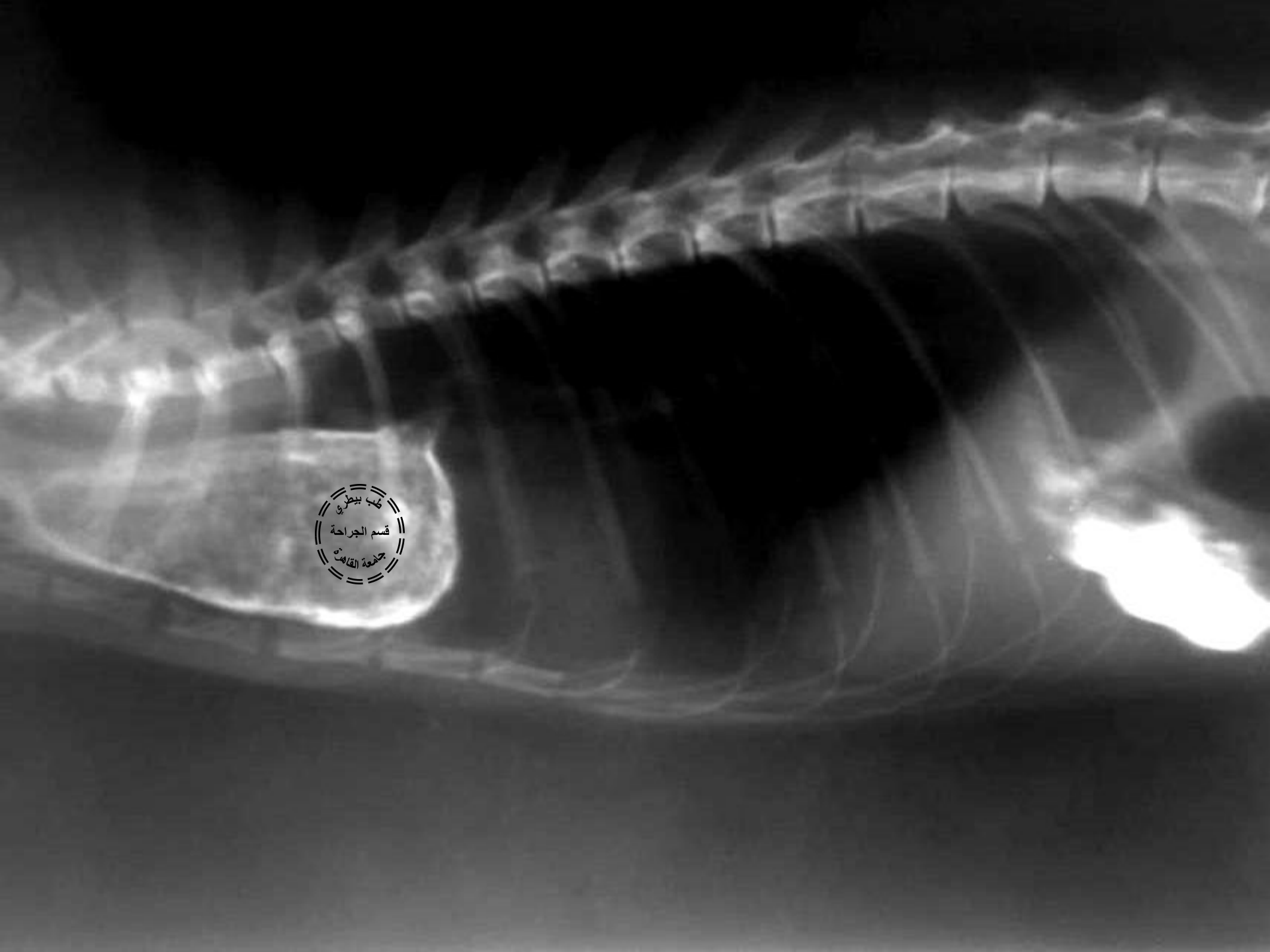

كلية بيطرية
قسم الجراحة
جامعة القاهرة

Trachea

Collapse



Collapse



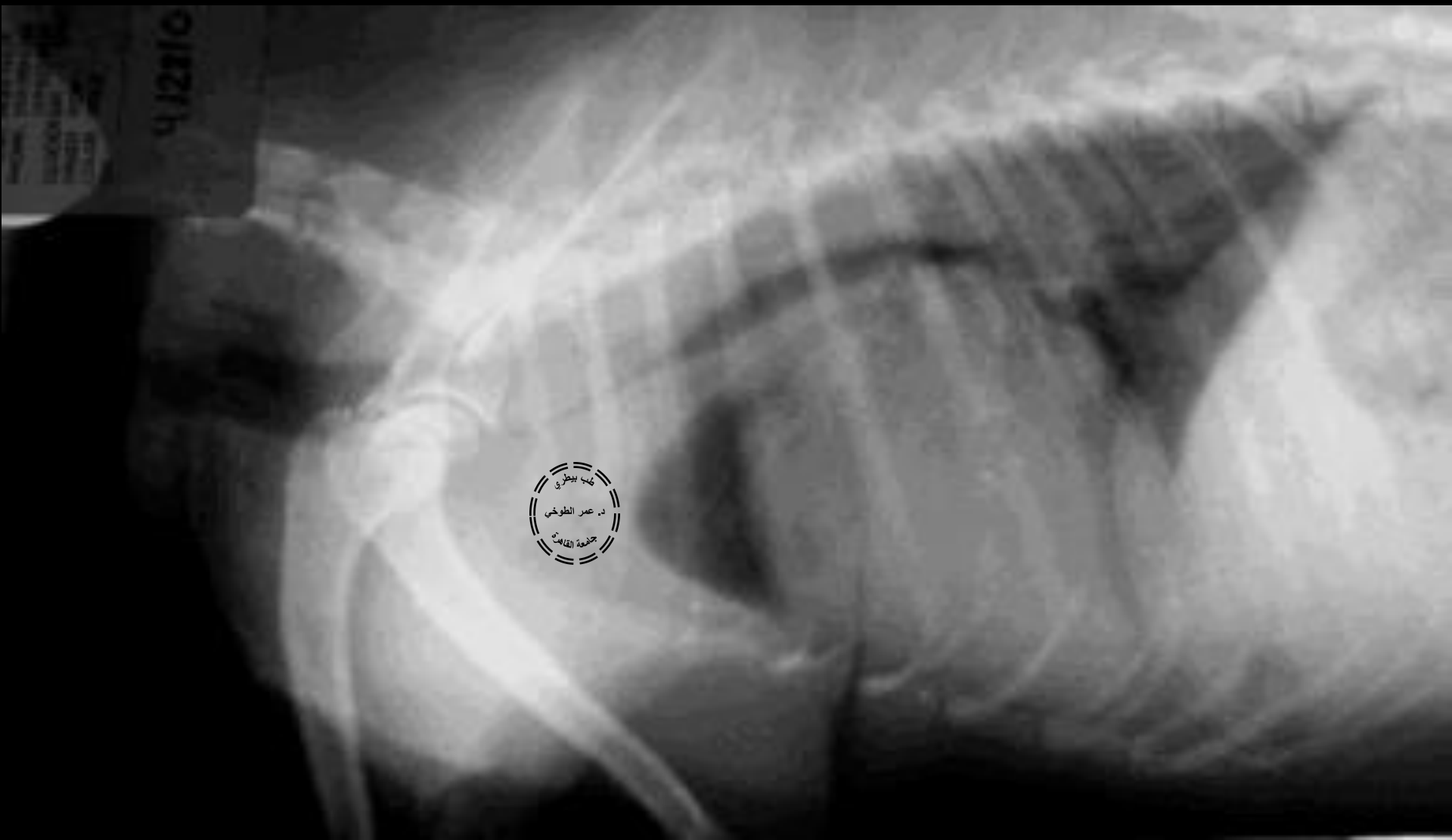

Collapse



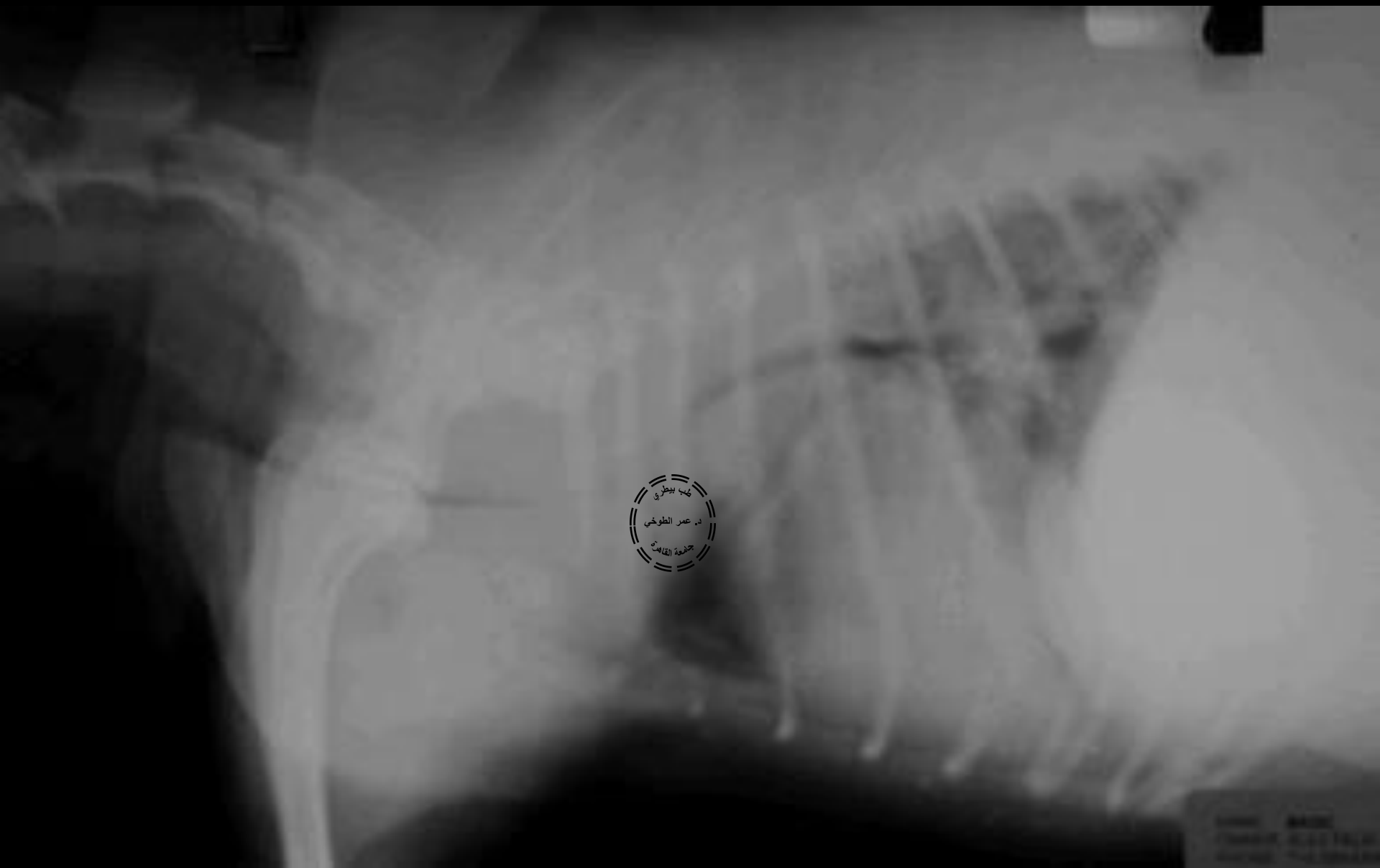

Tracheal Stent









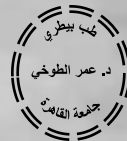

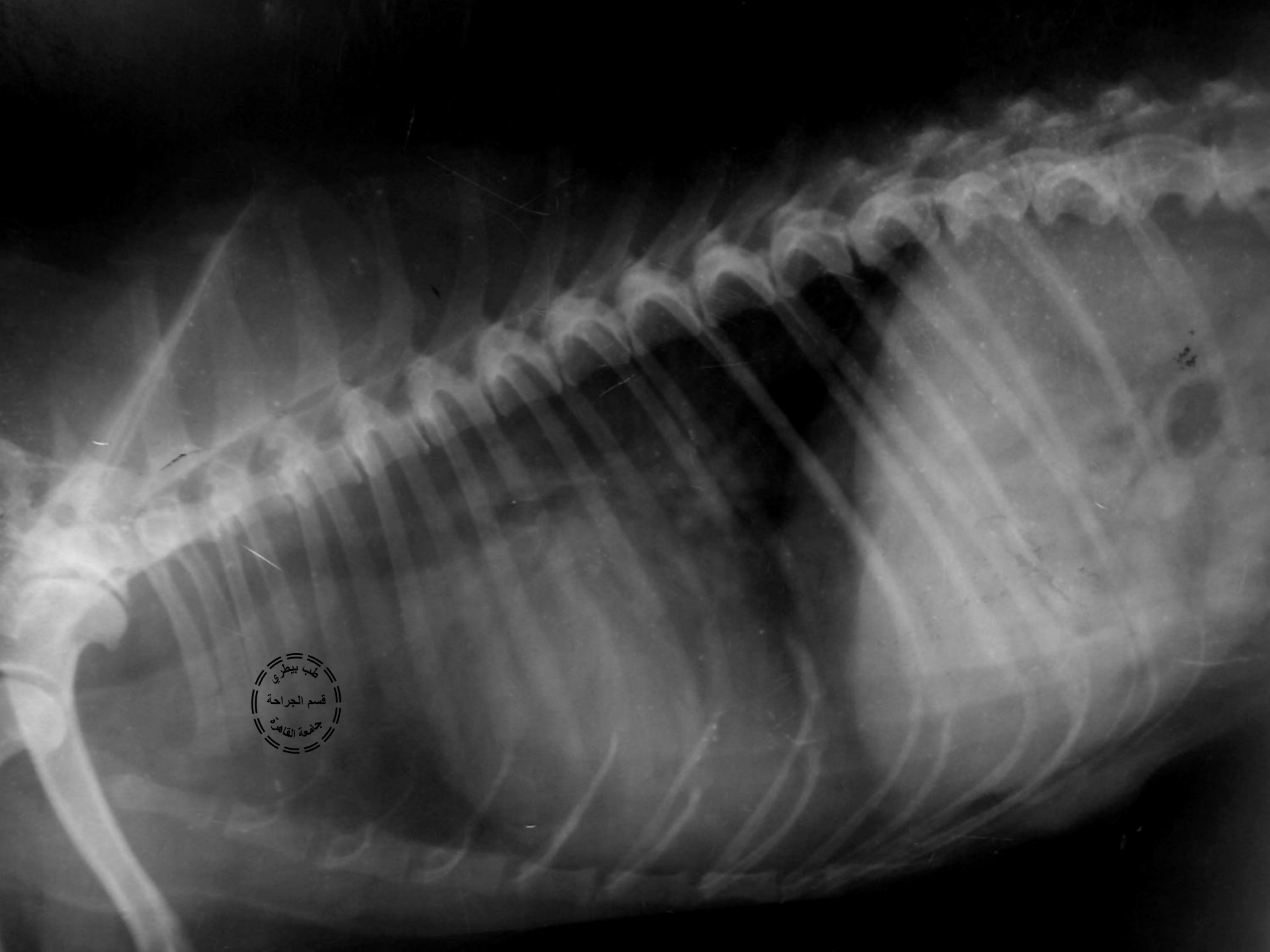

Thymic
Tumor



Heart

Lungs





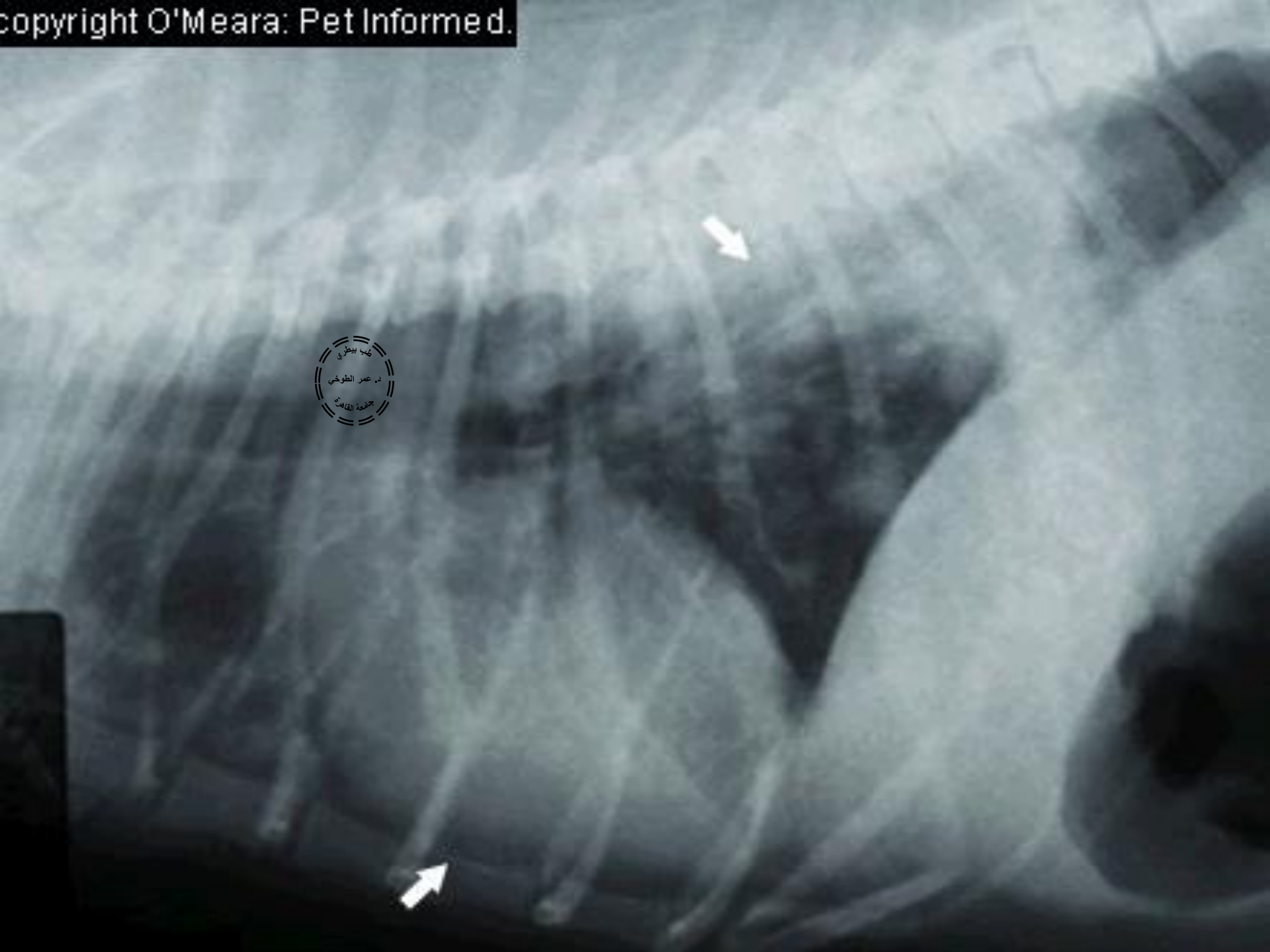

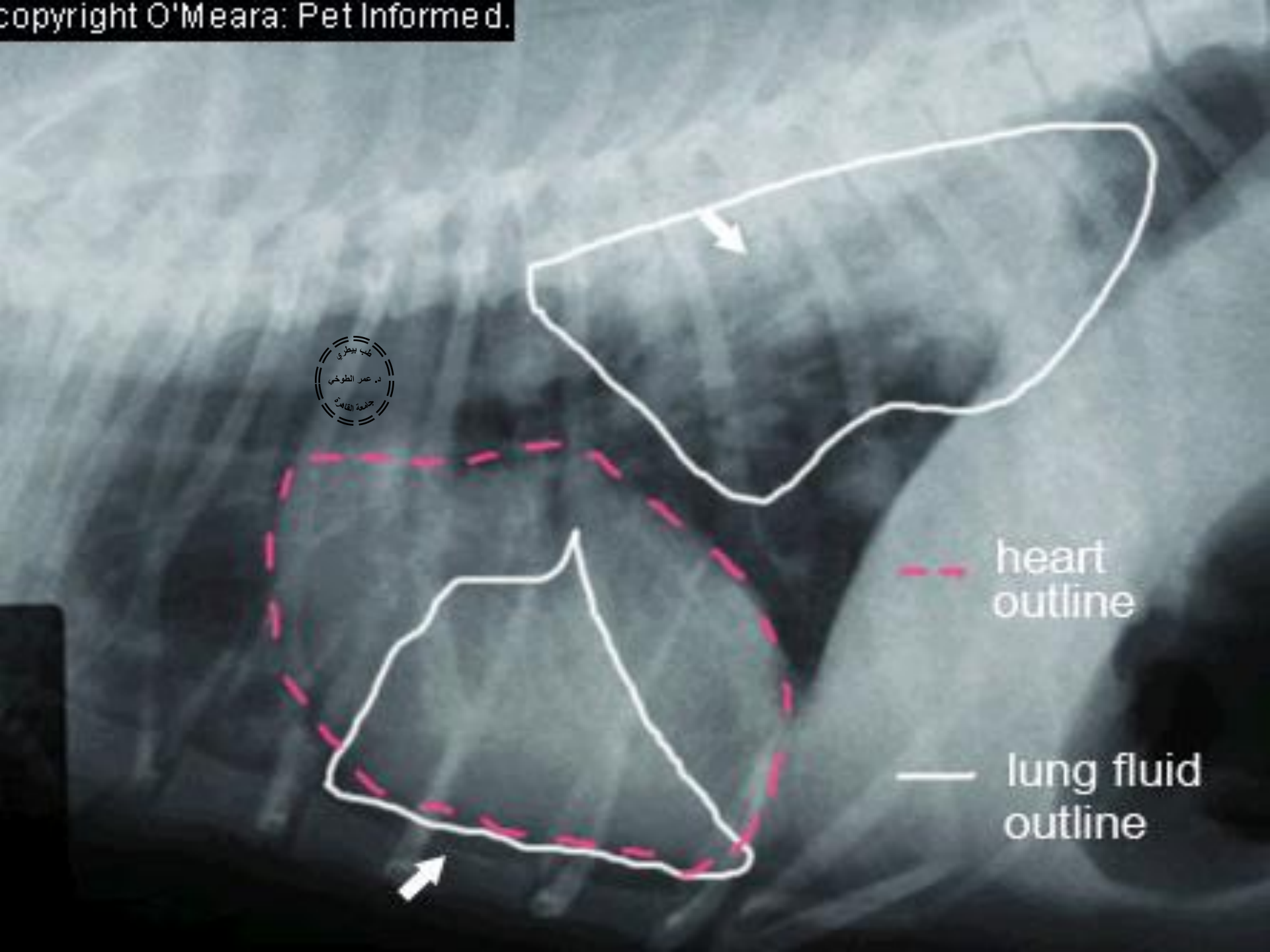

--- heart
outline

— lung fluid
outline

Heart



Pneumothorax





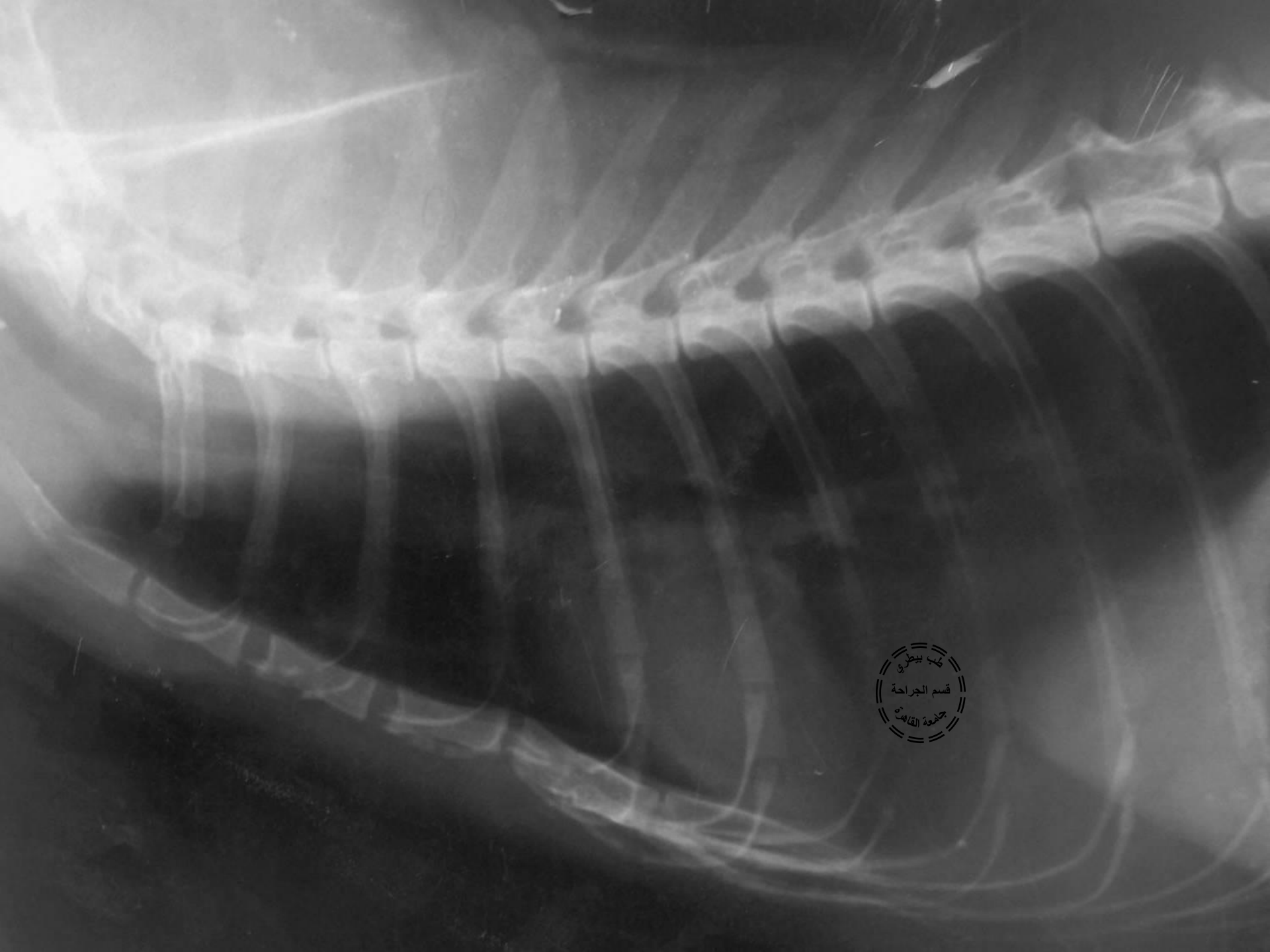

كلية الطب
قسم الجراحة
جامعة القاهرة

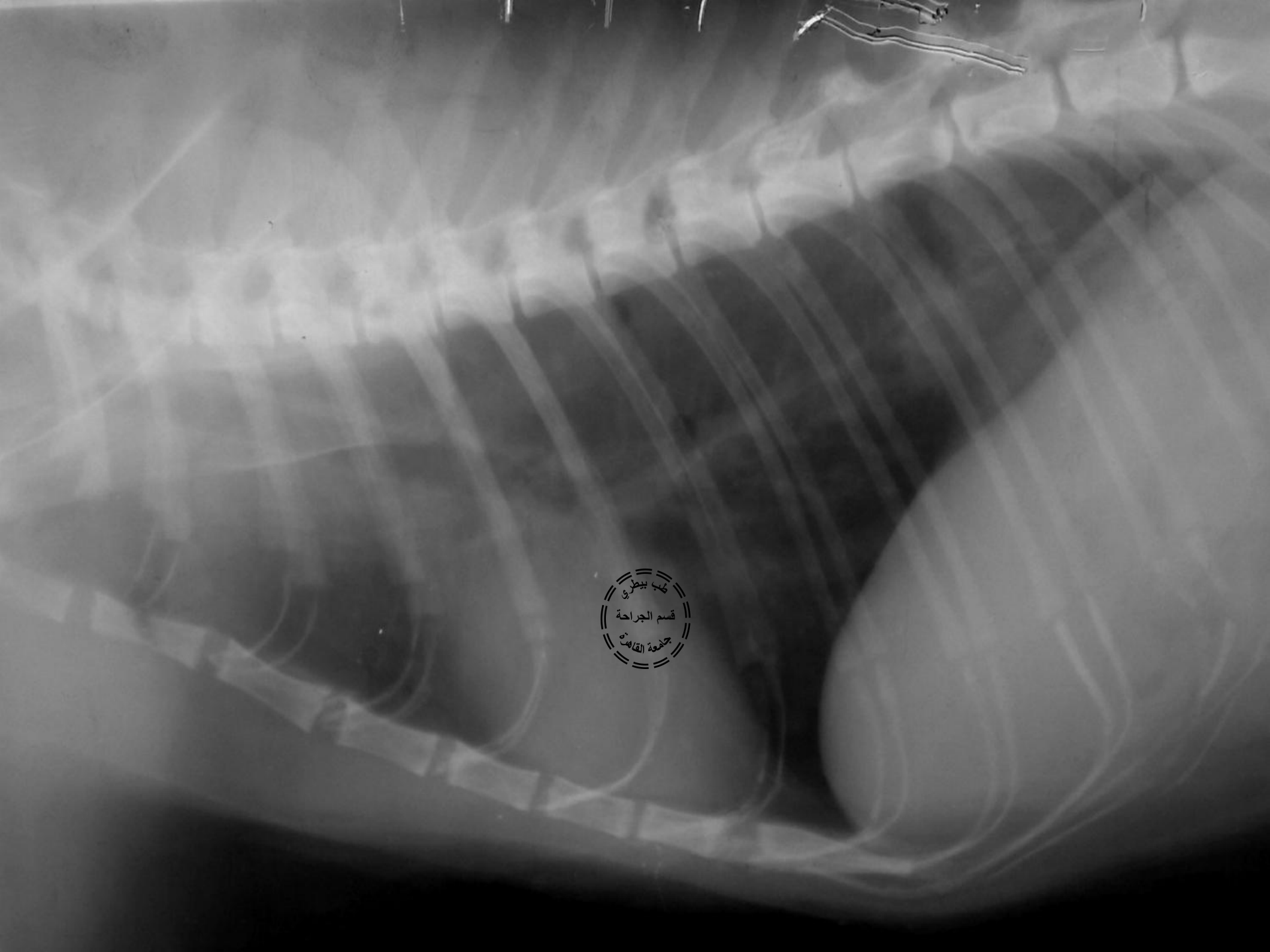

كلية بيطرية
قسم الجراحة
جامعة القاهرة







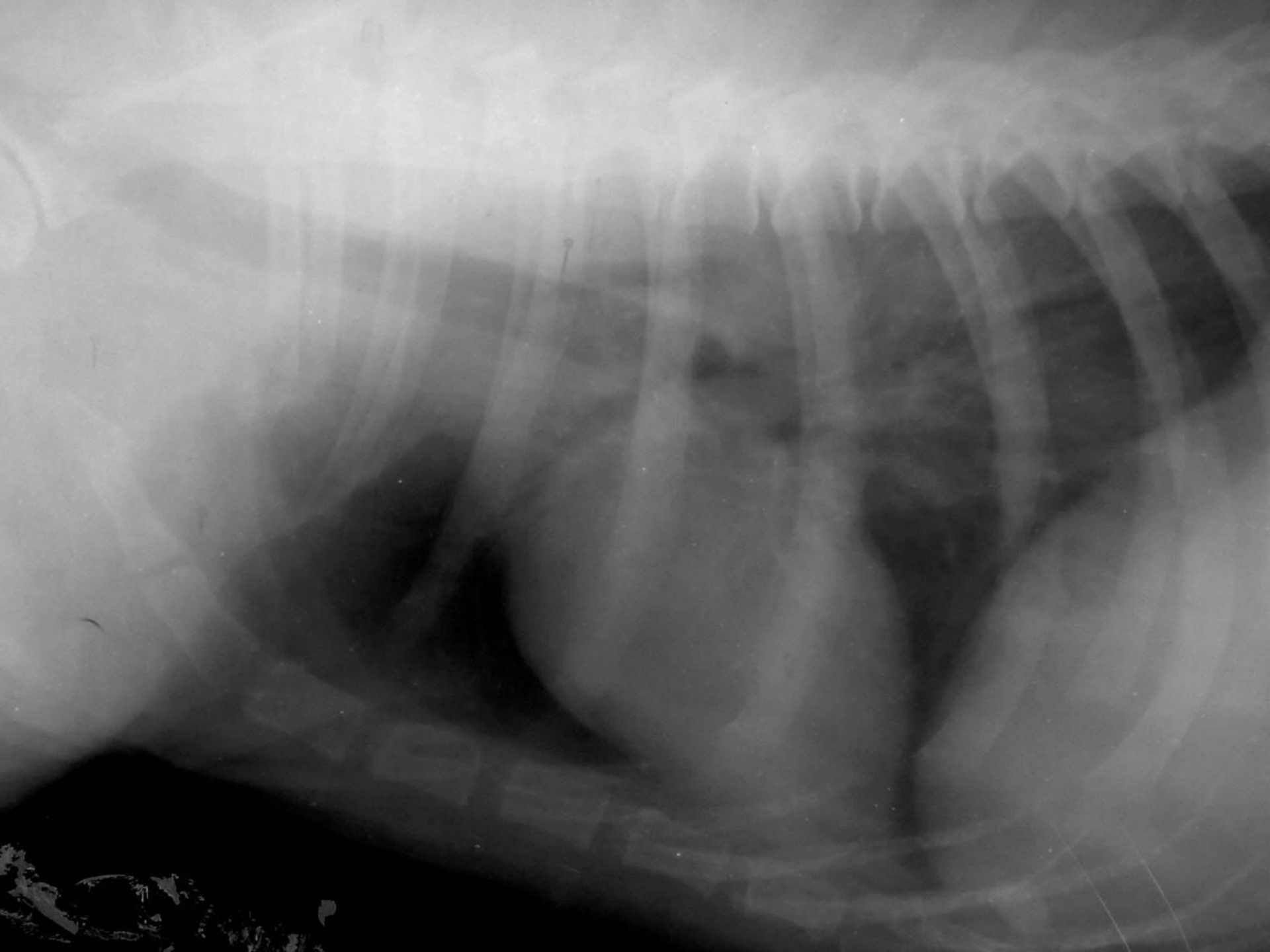

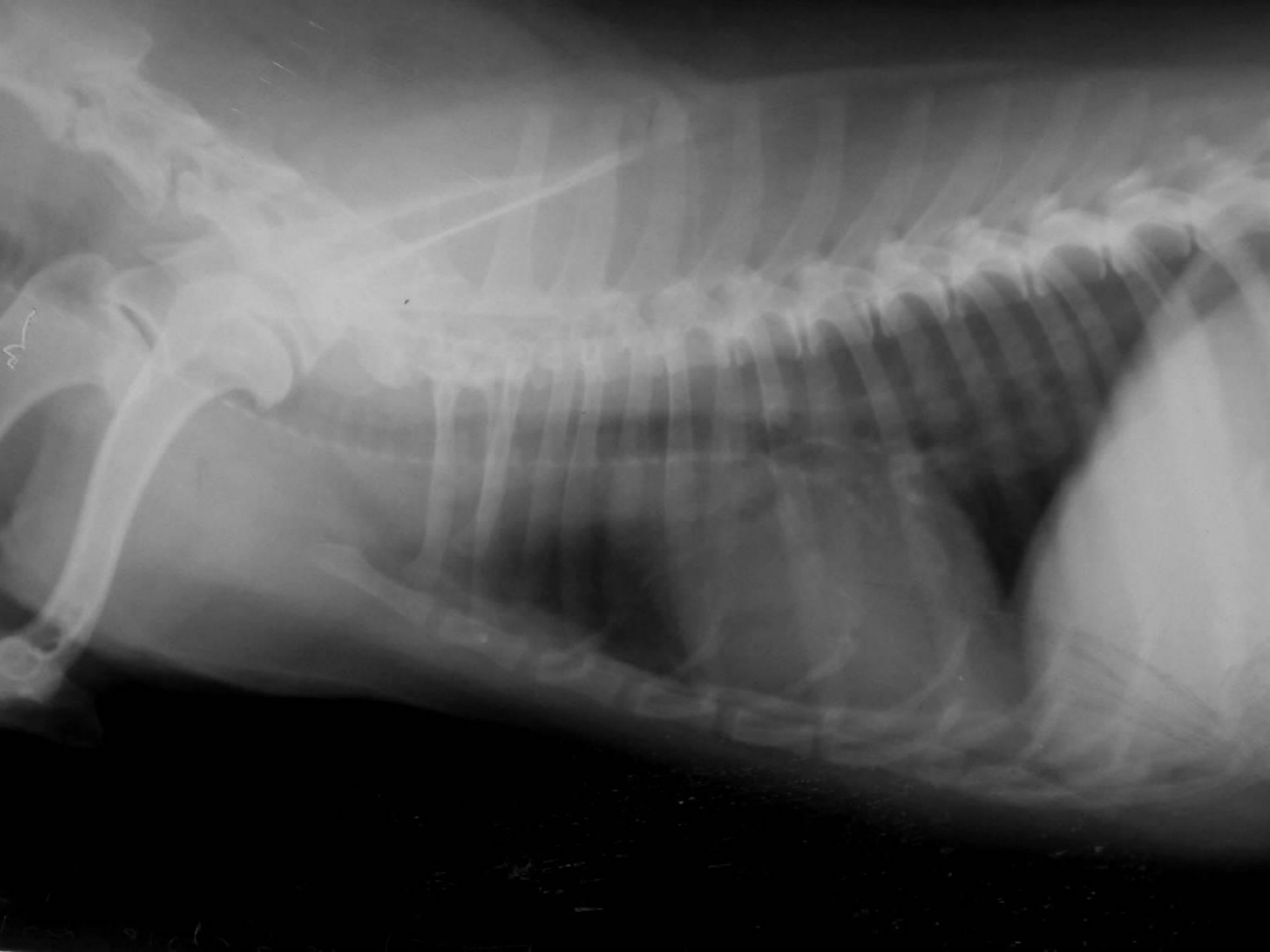

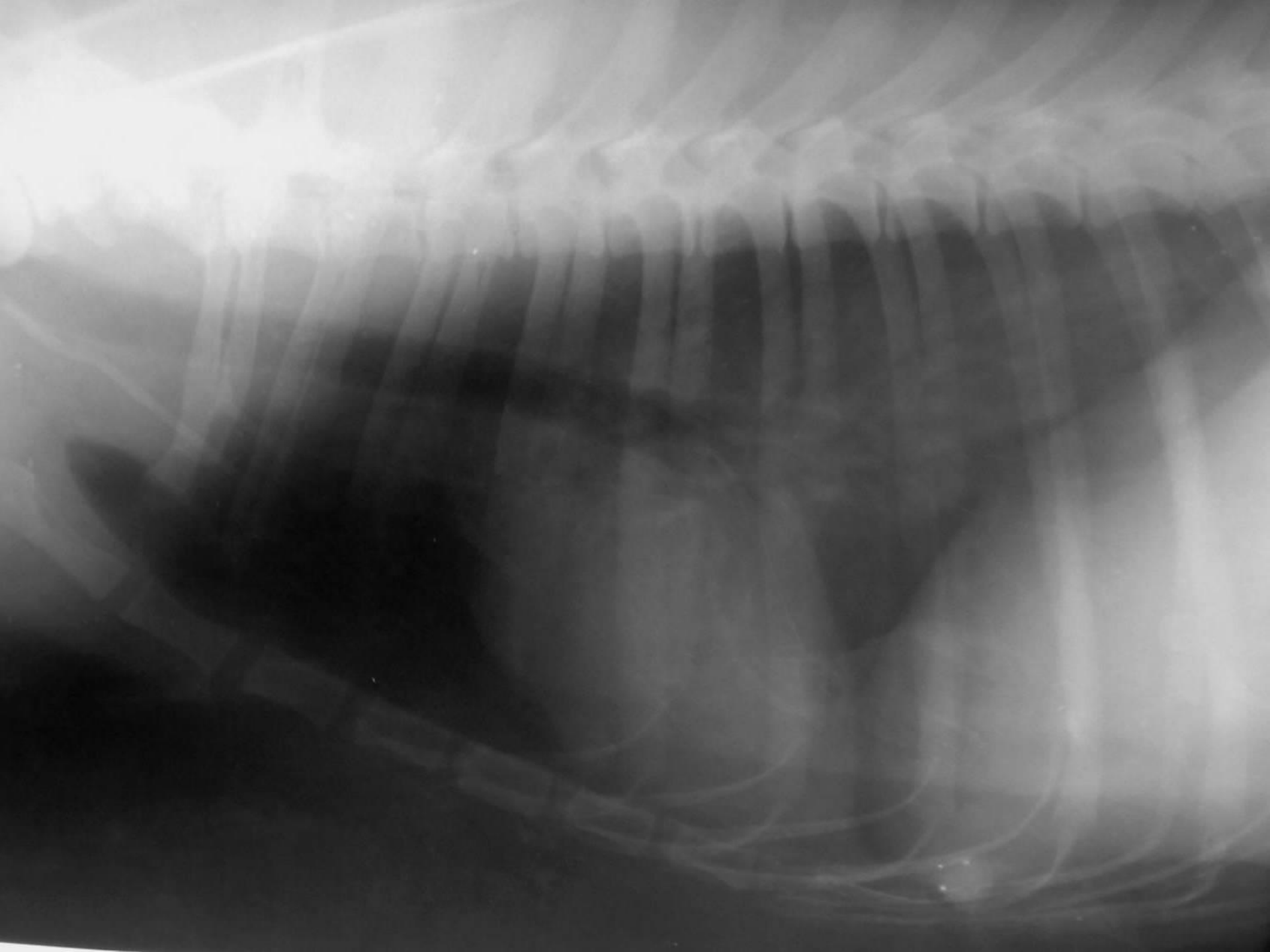

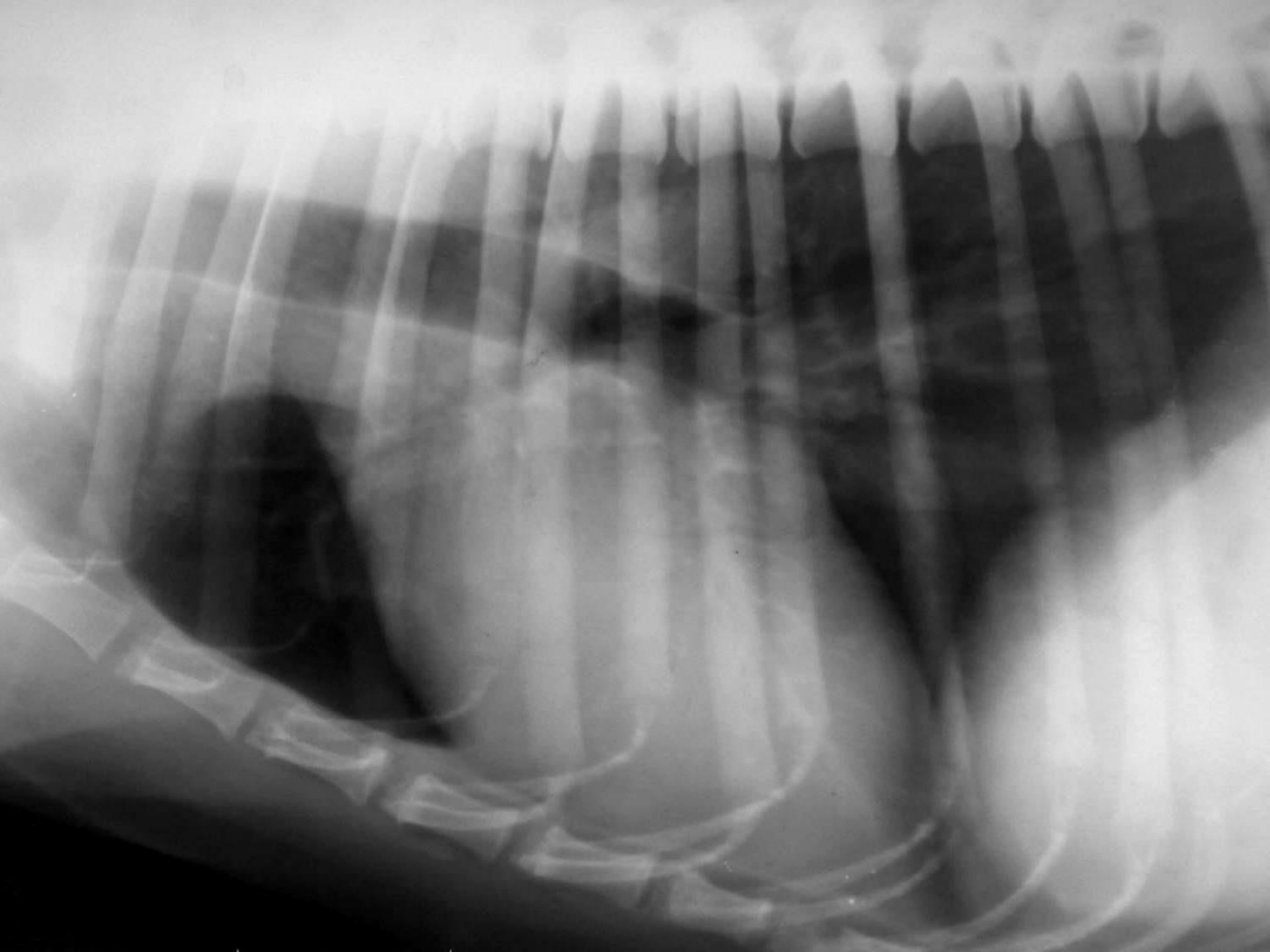

Stomach

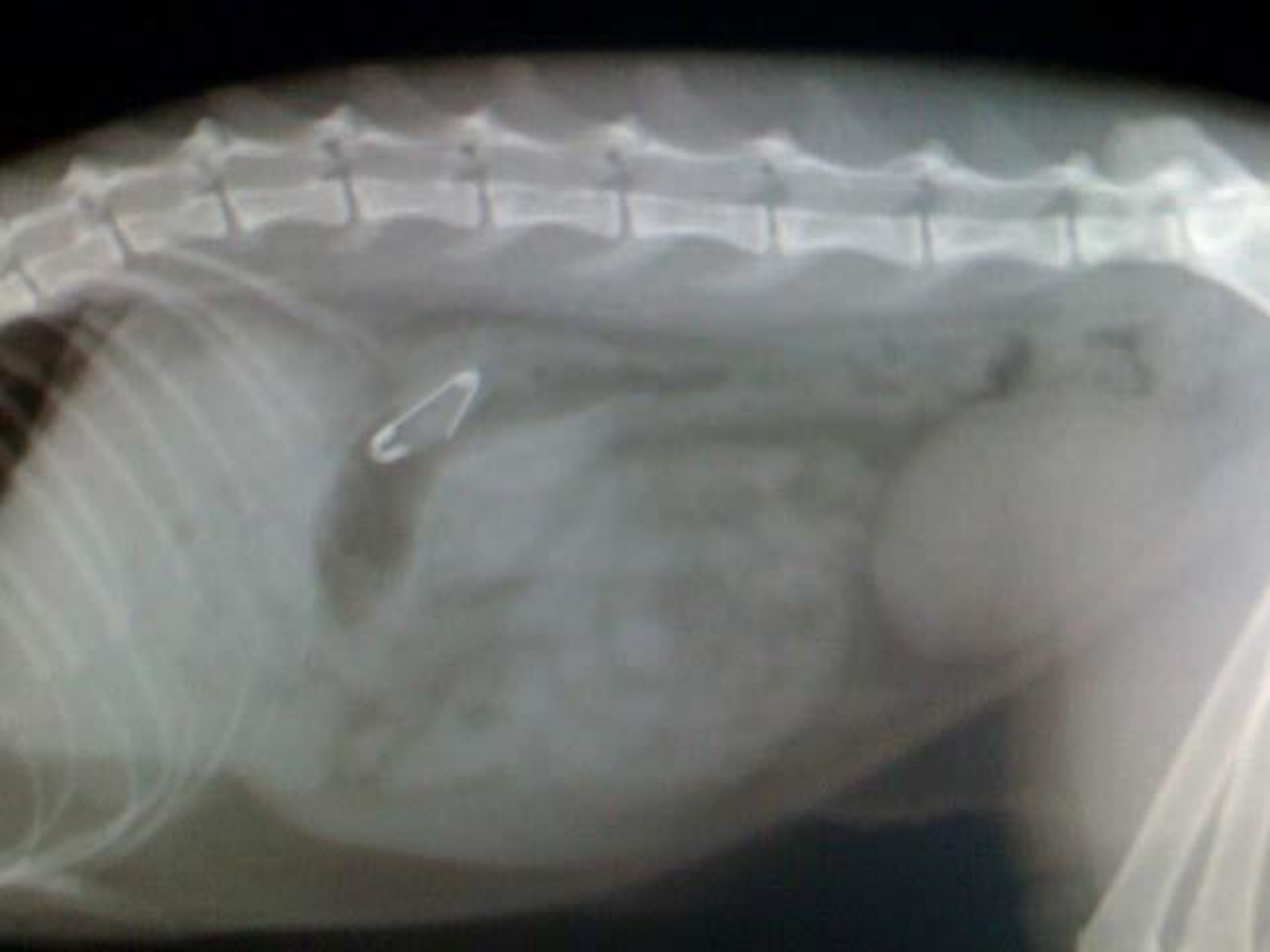

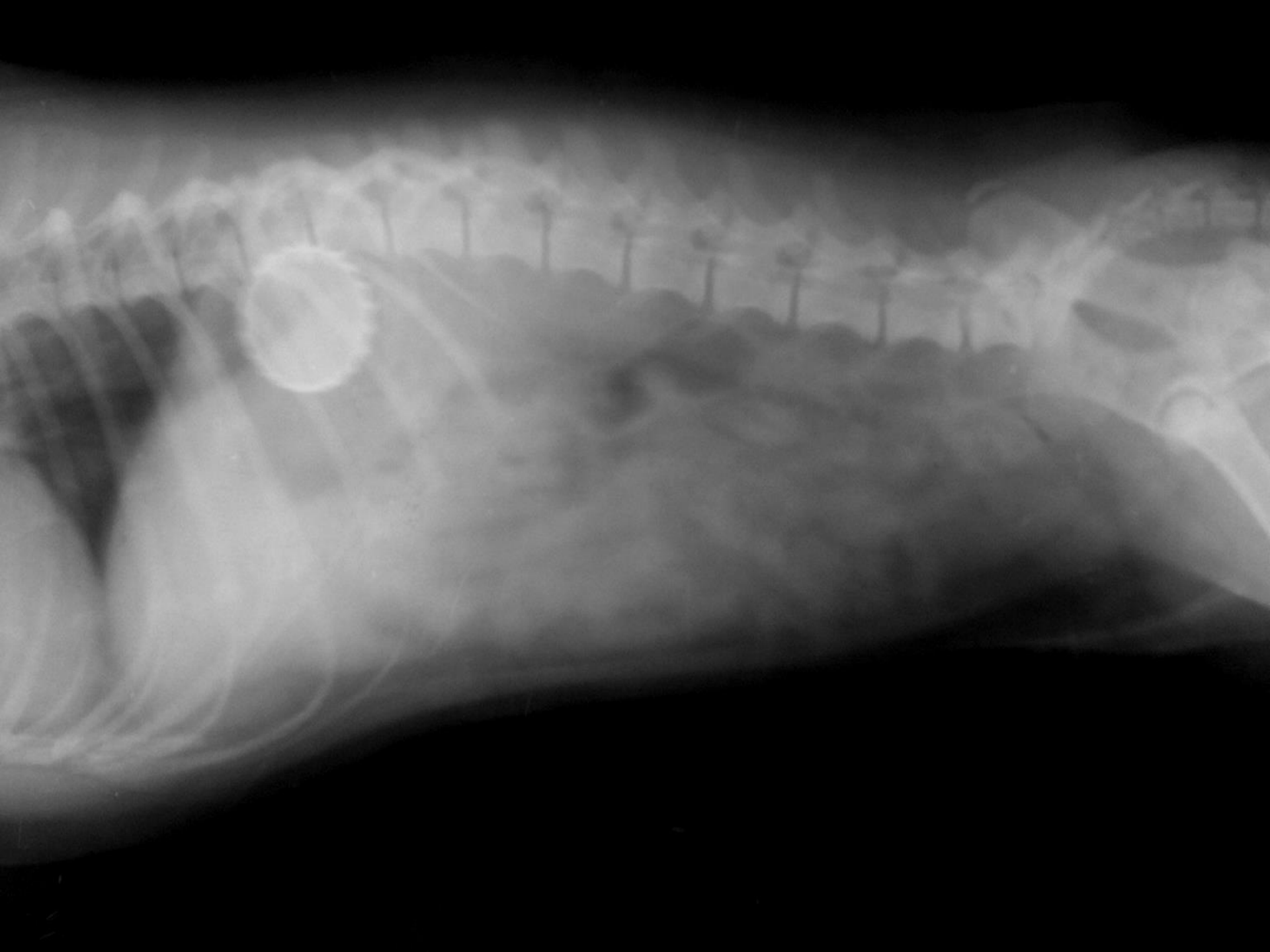

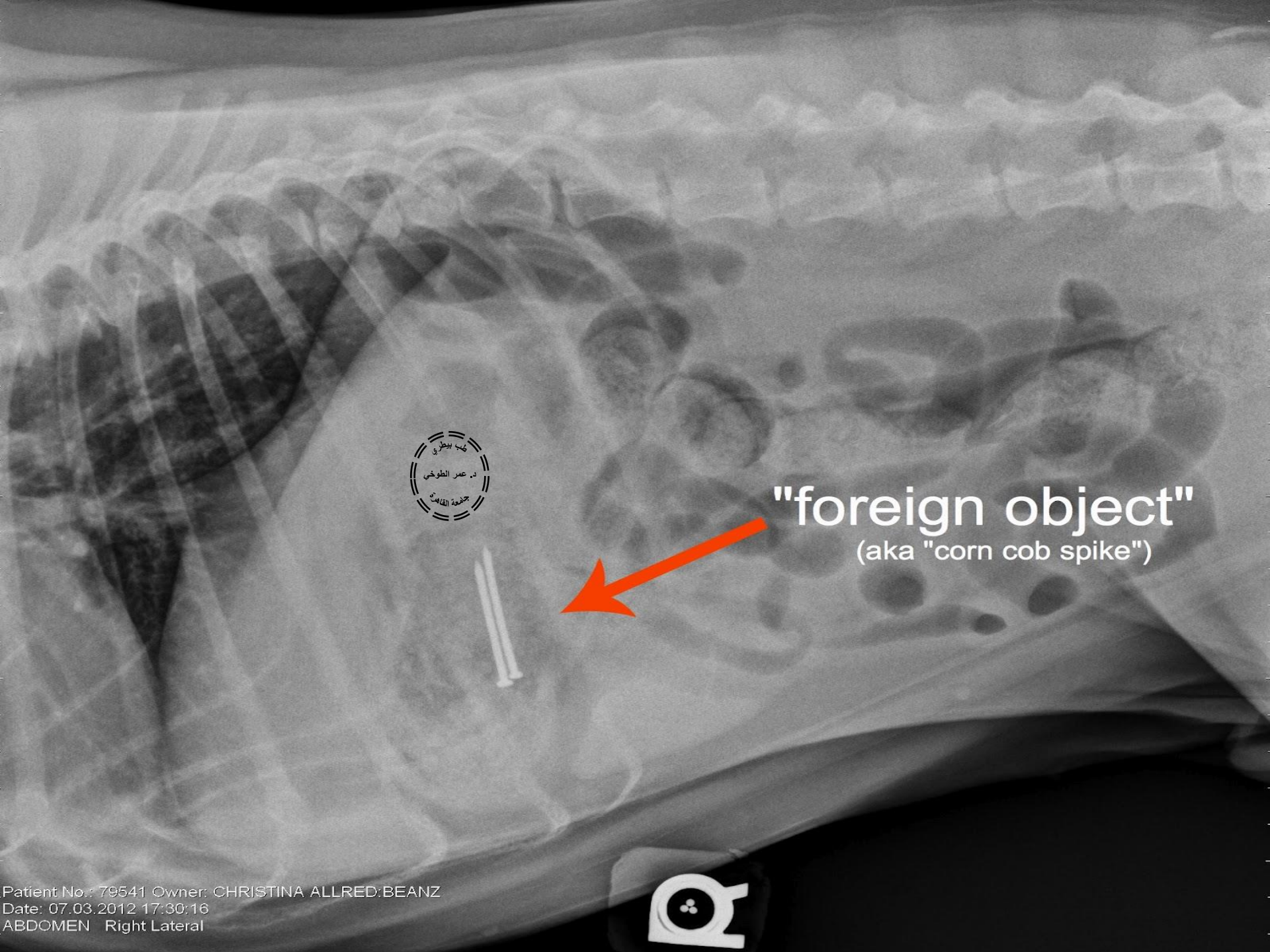

"foreign object"
(aka "corn cob spike")

















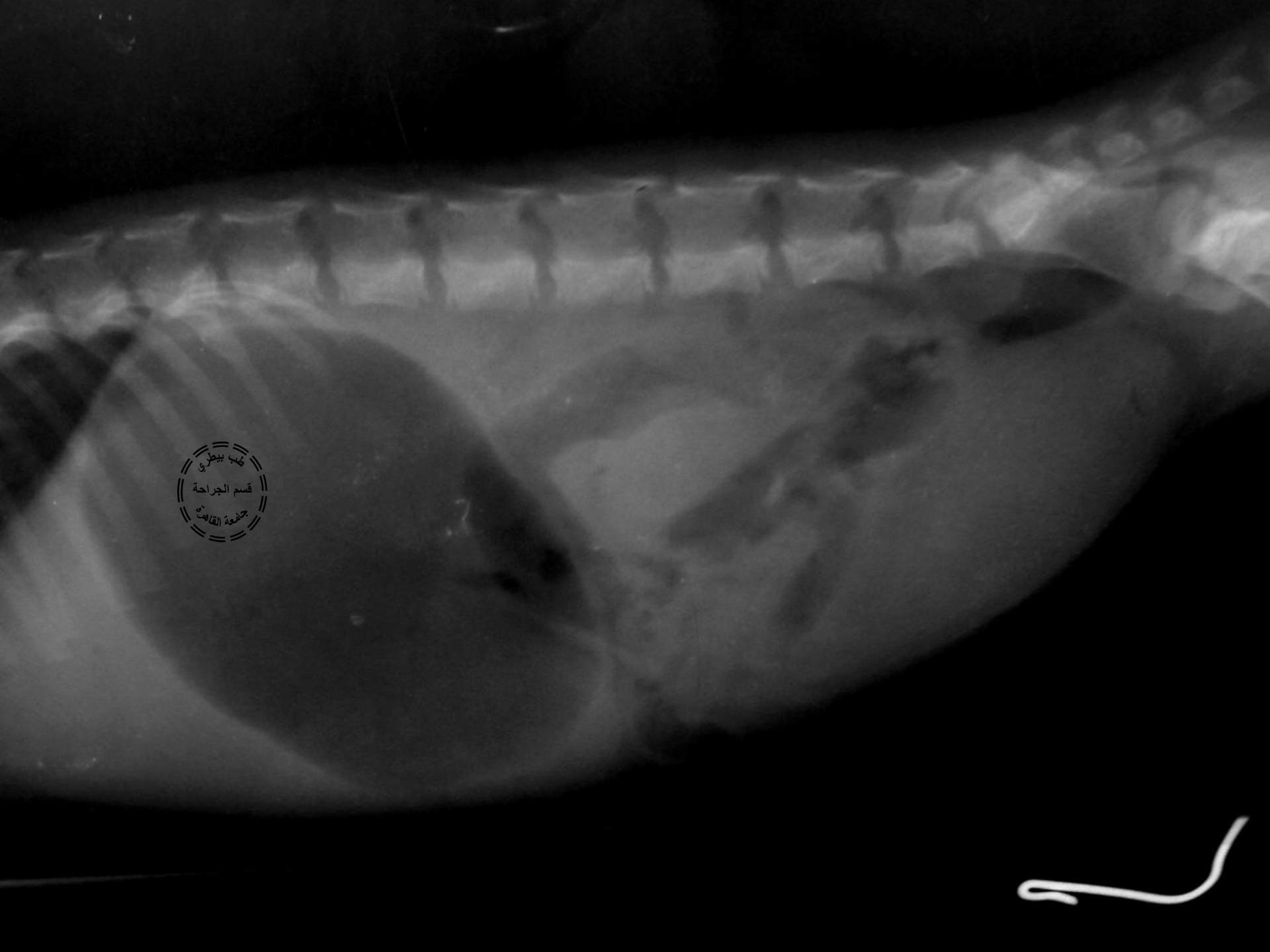

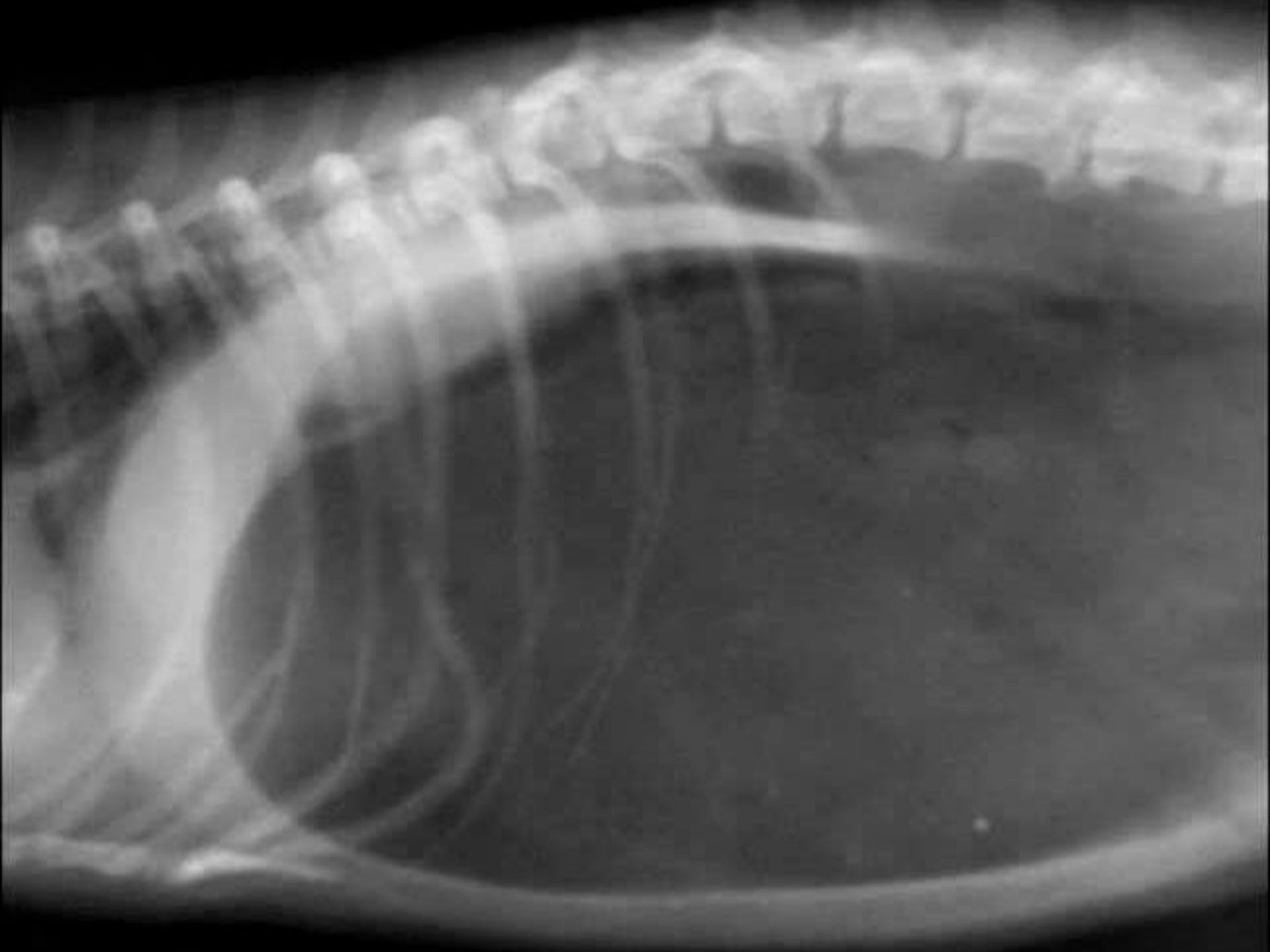

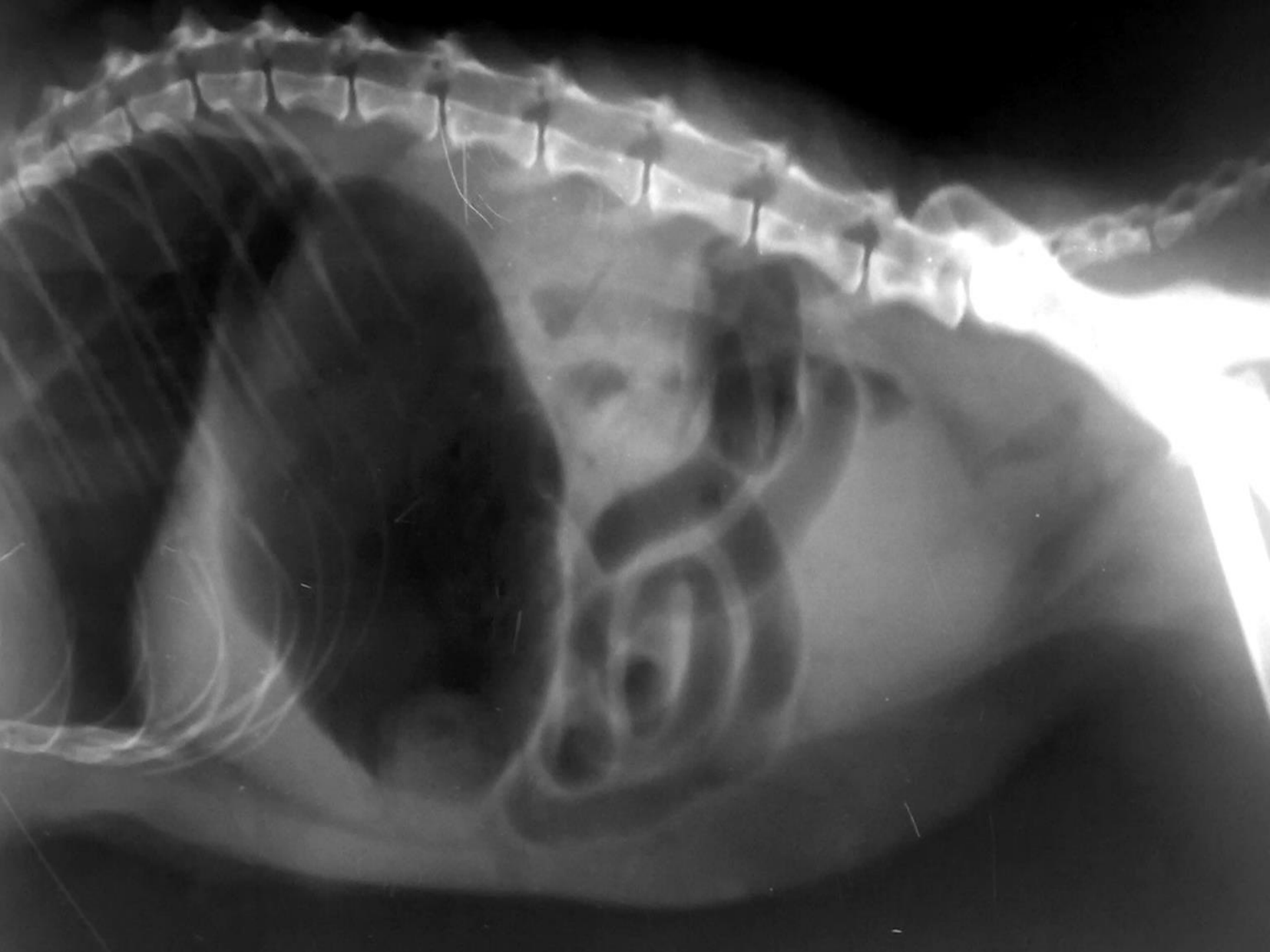

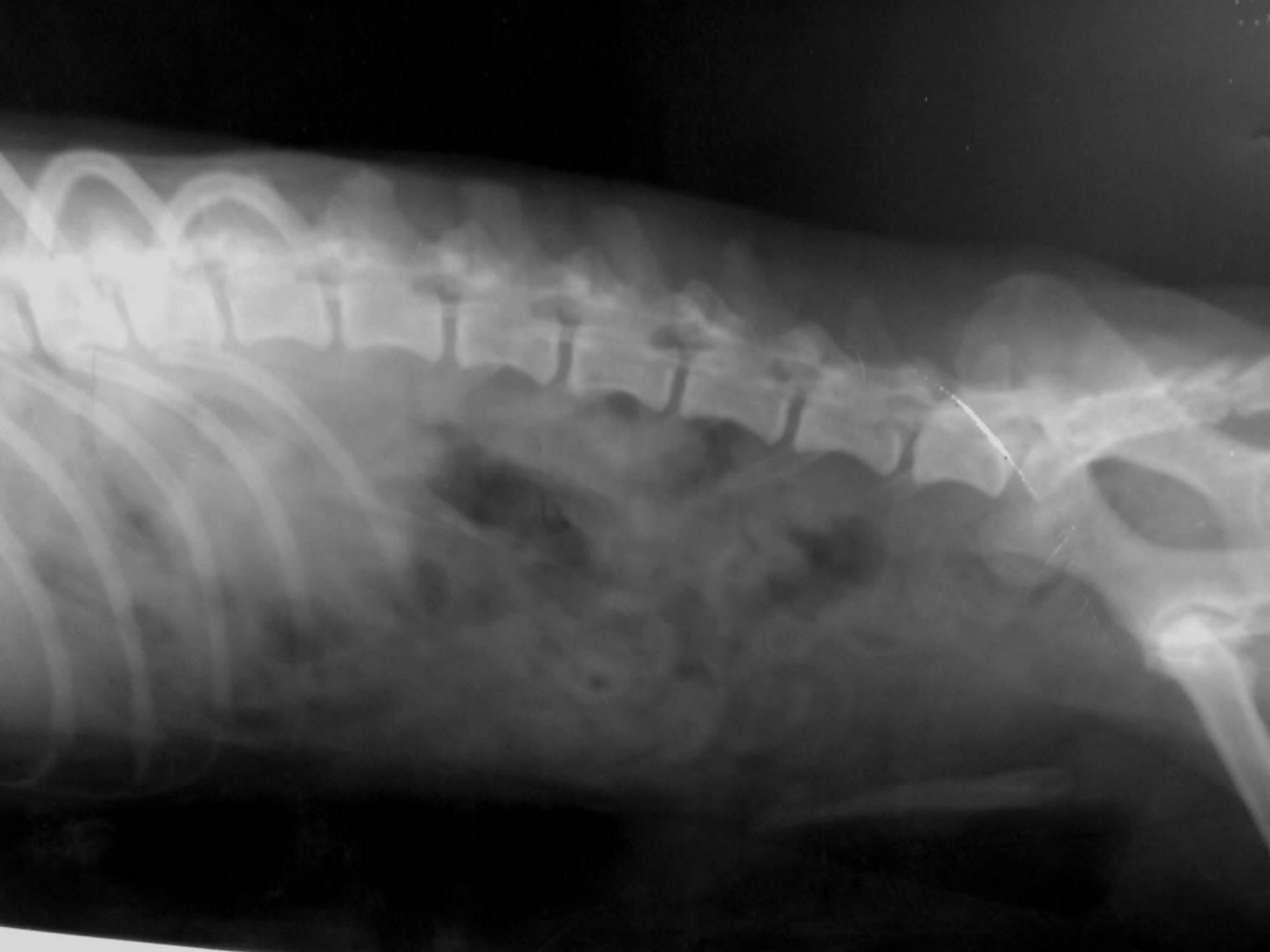

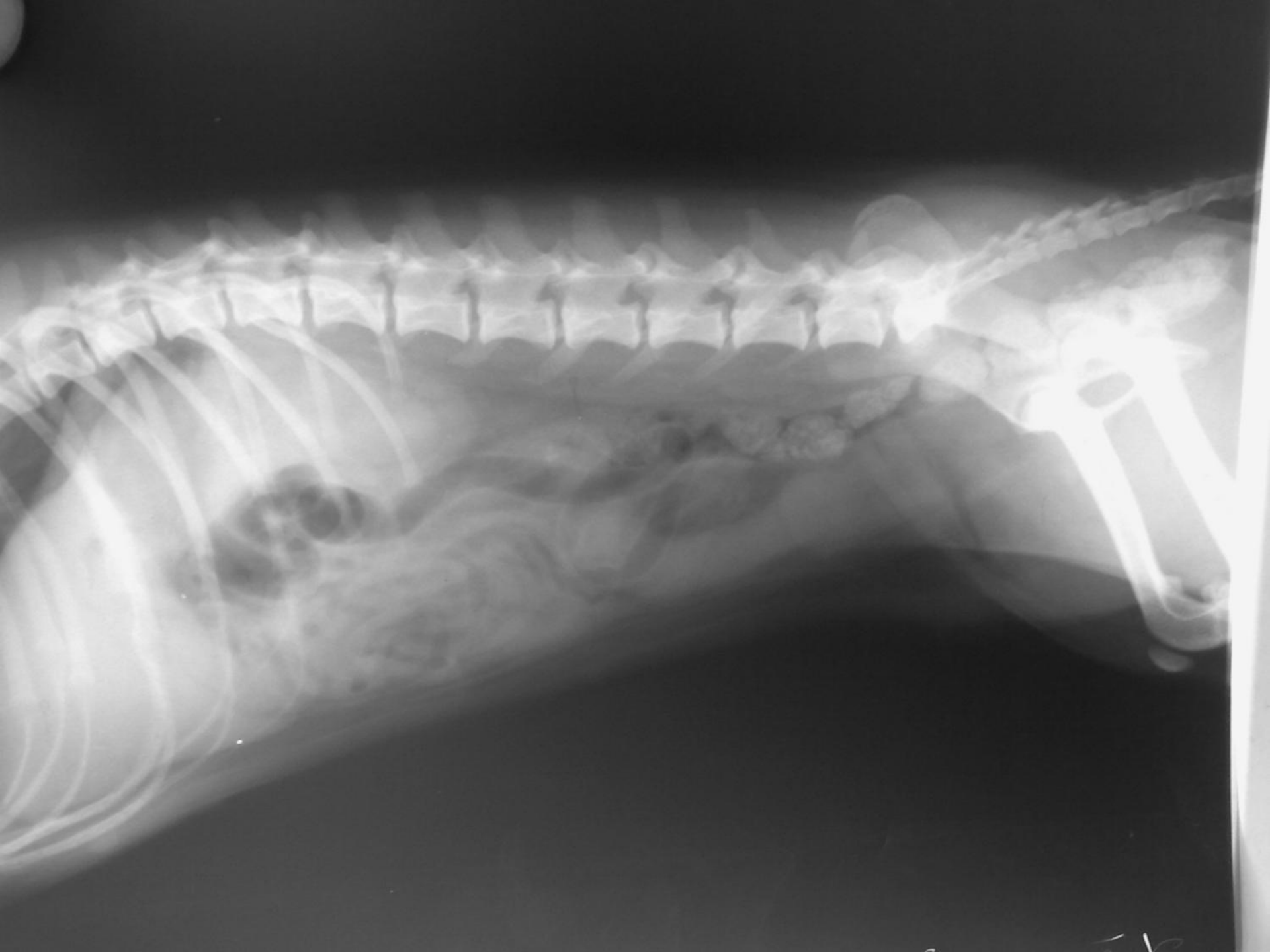

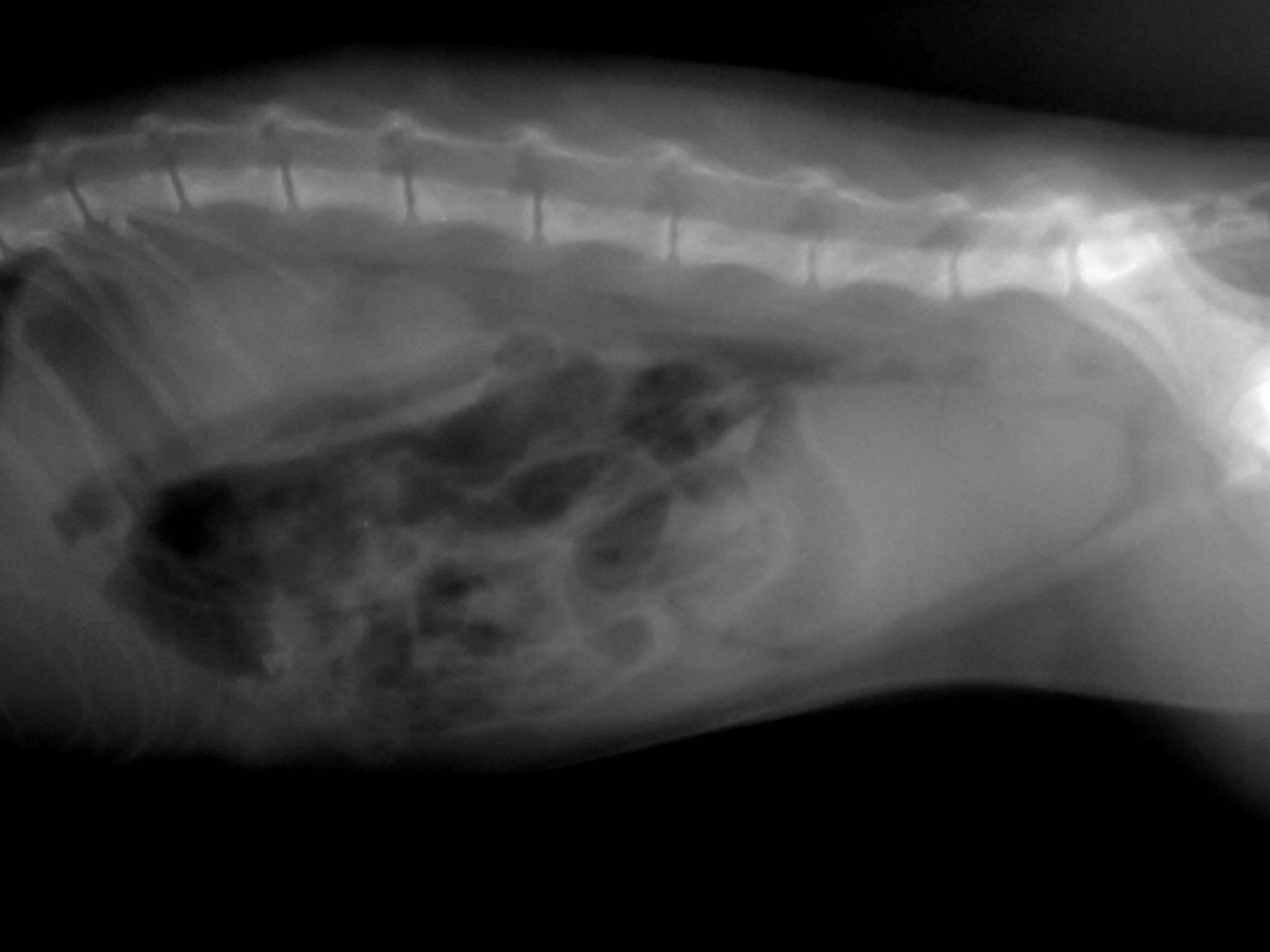

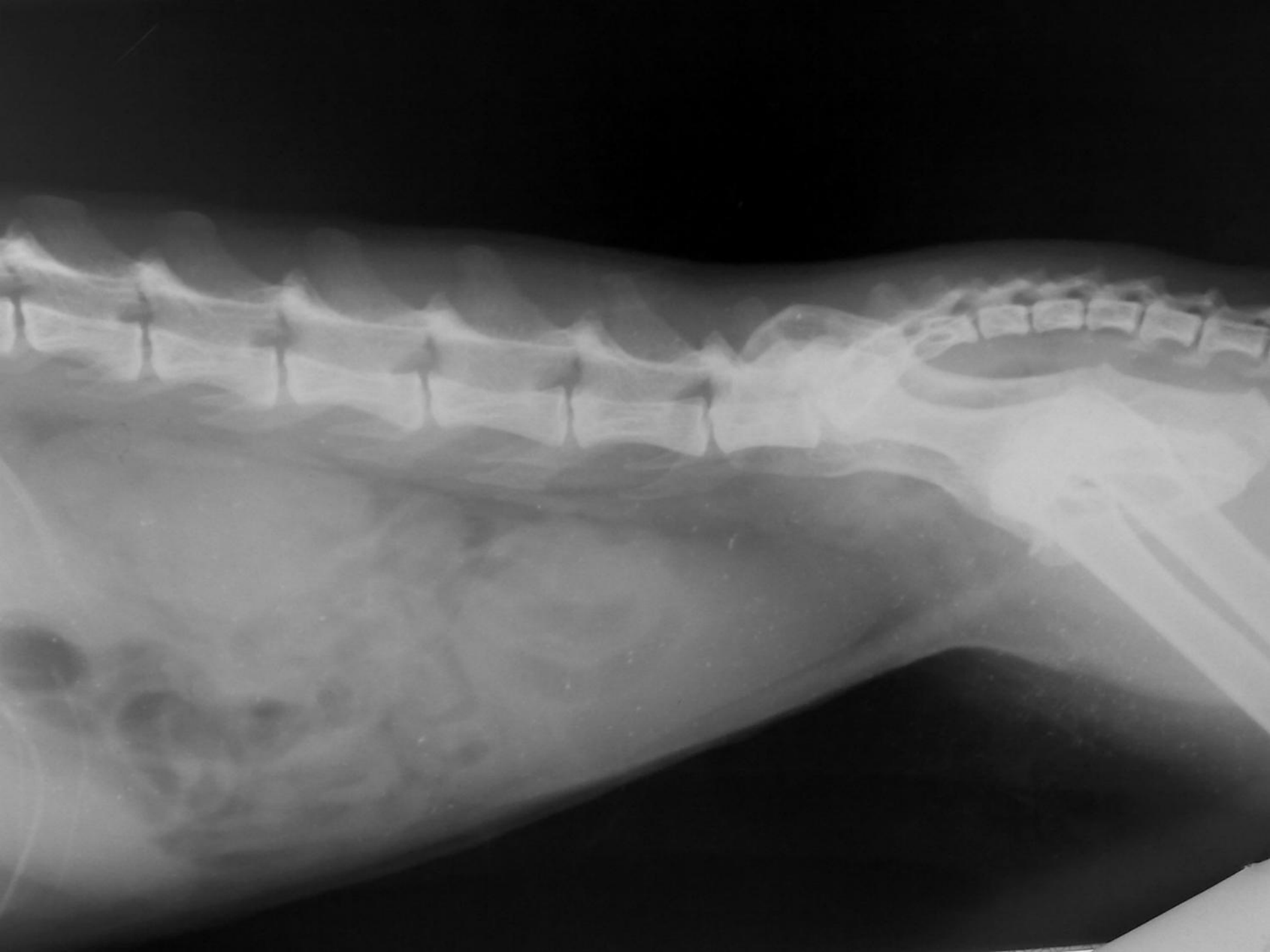

+ve Gastrography

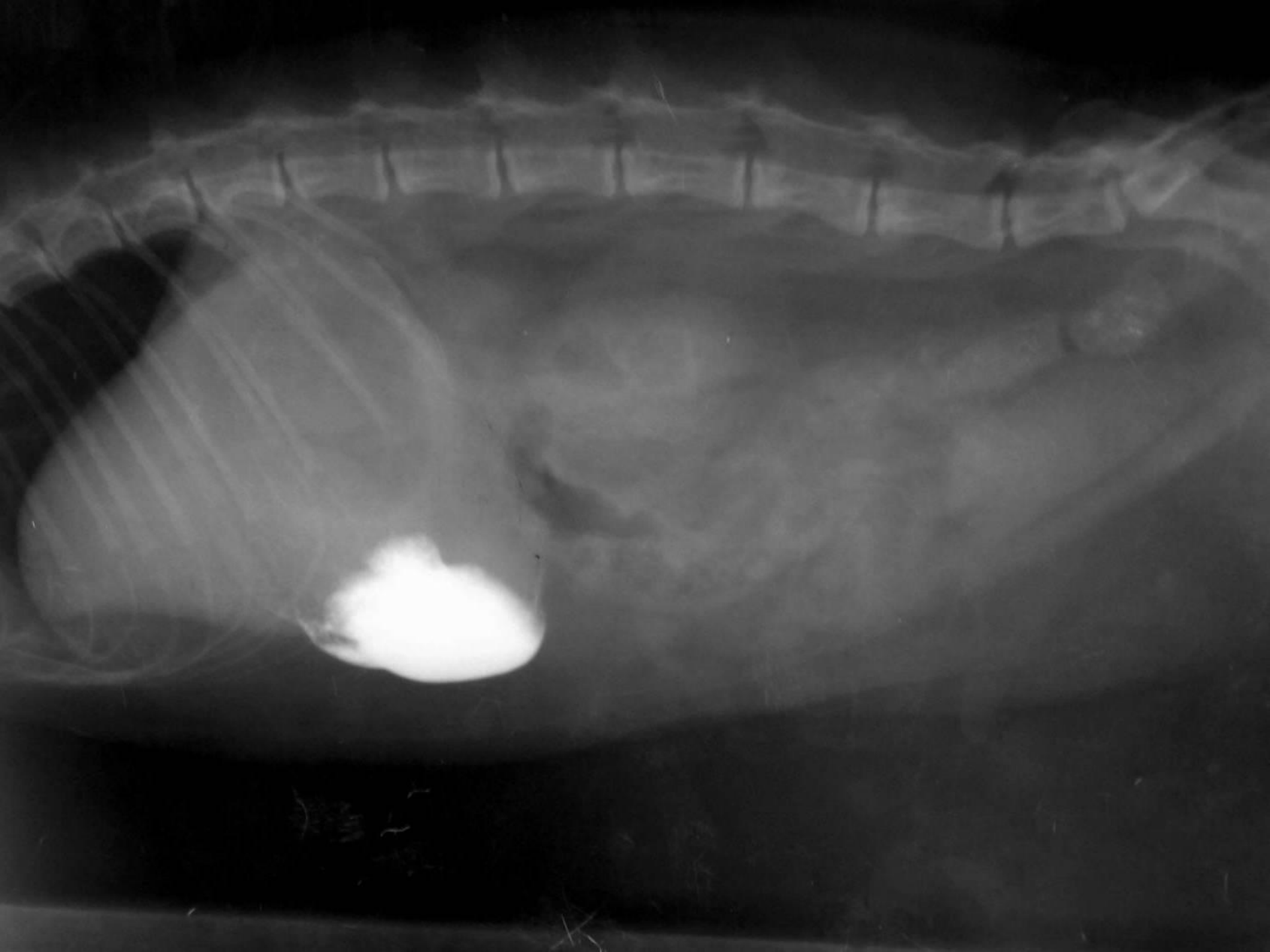

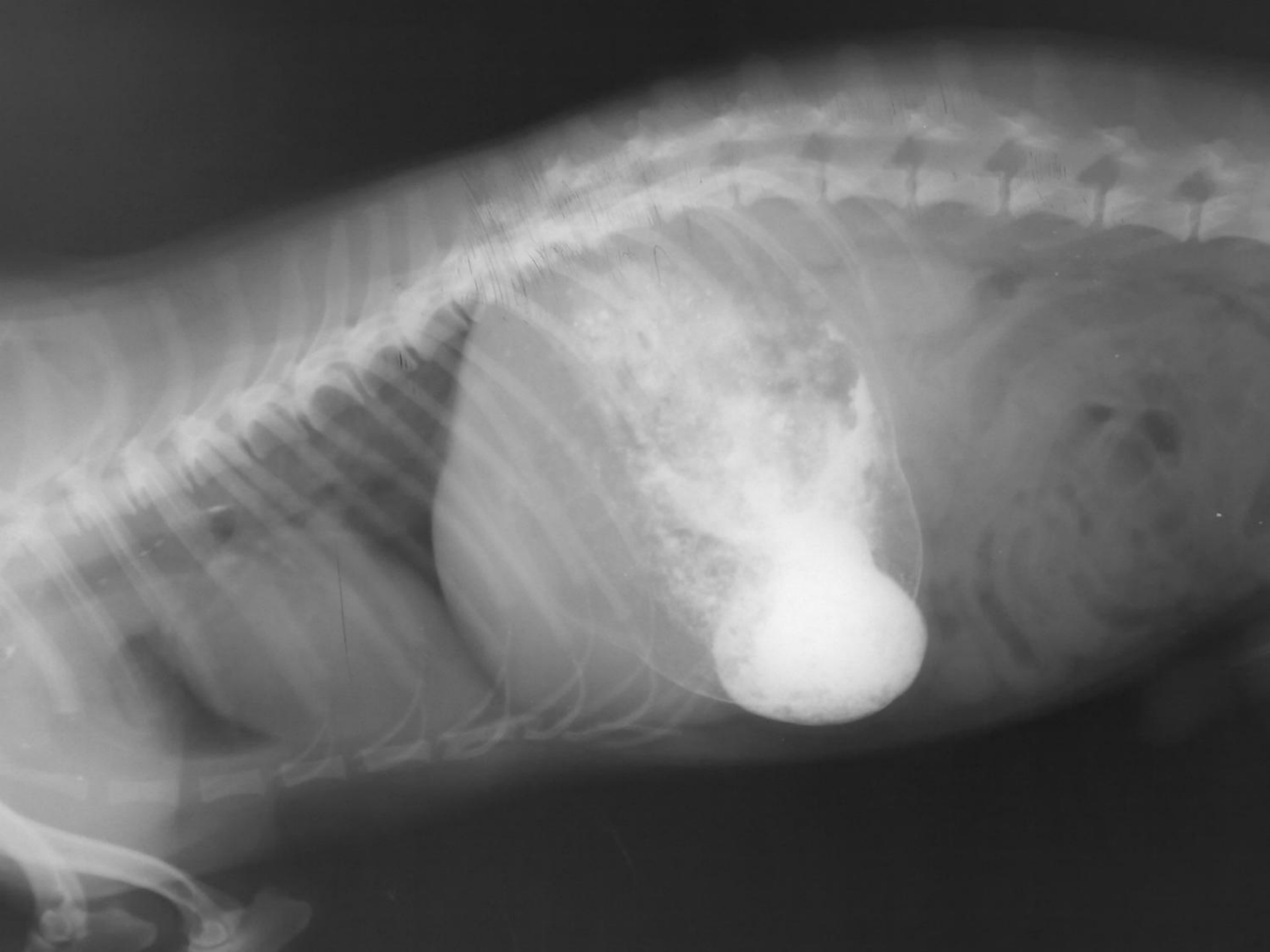

Colon / UB

















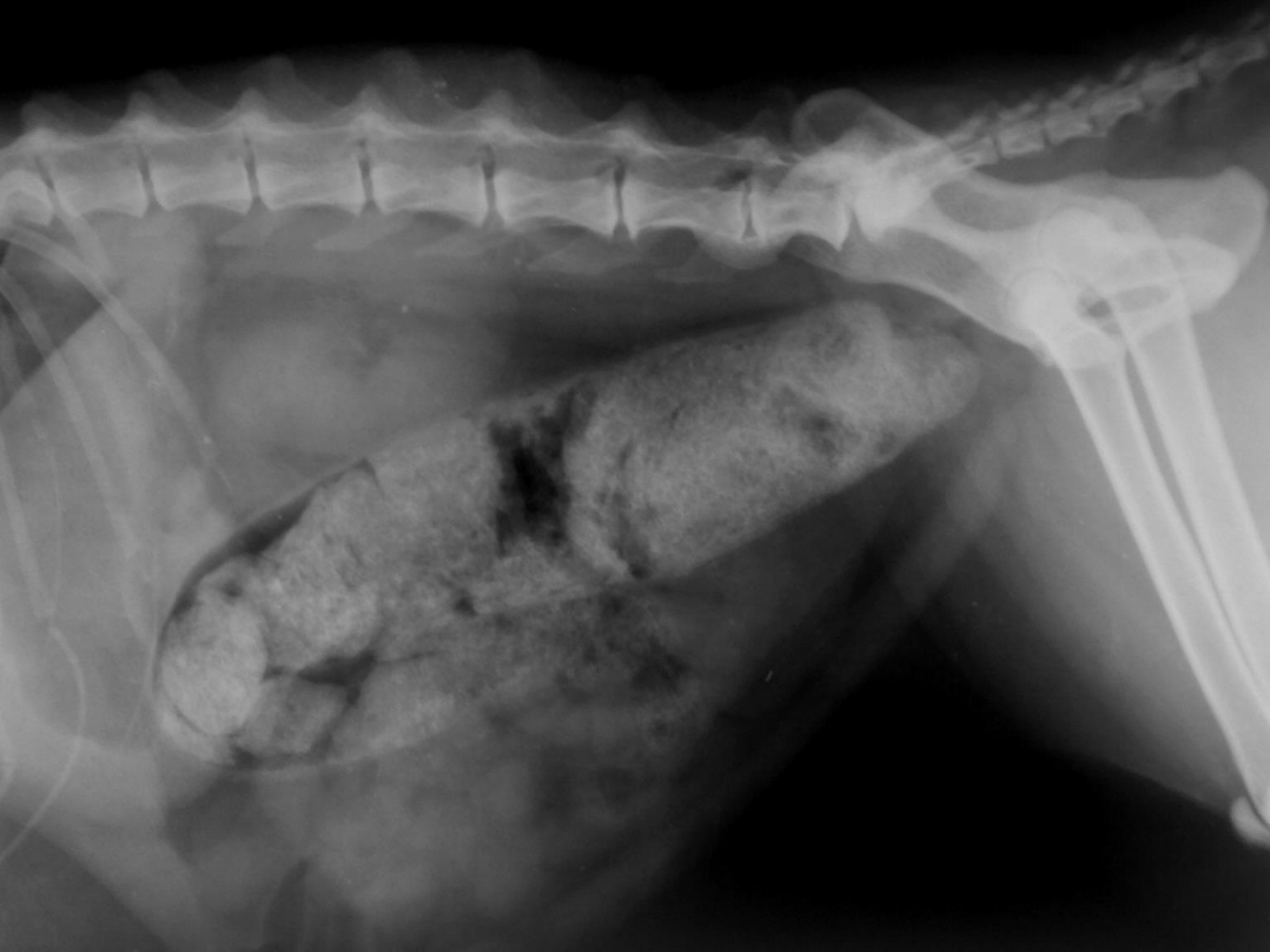

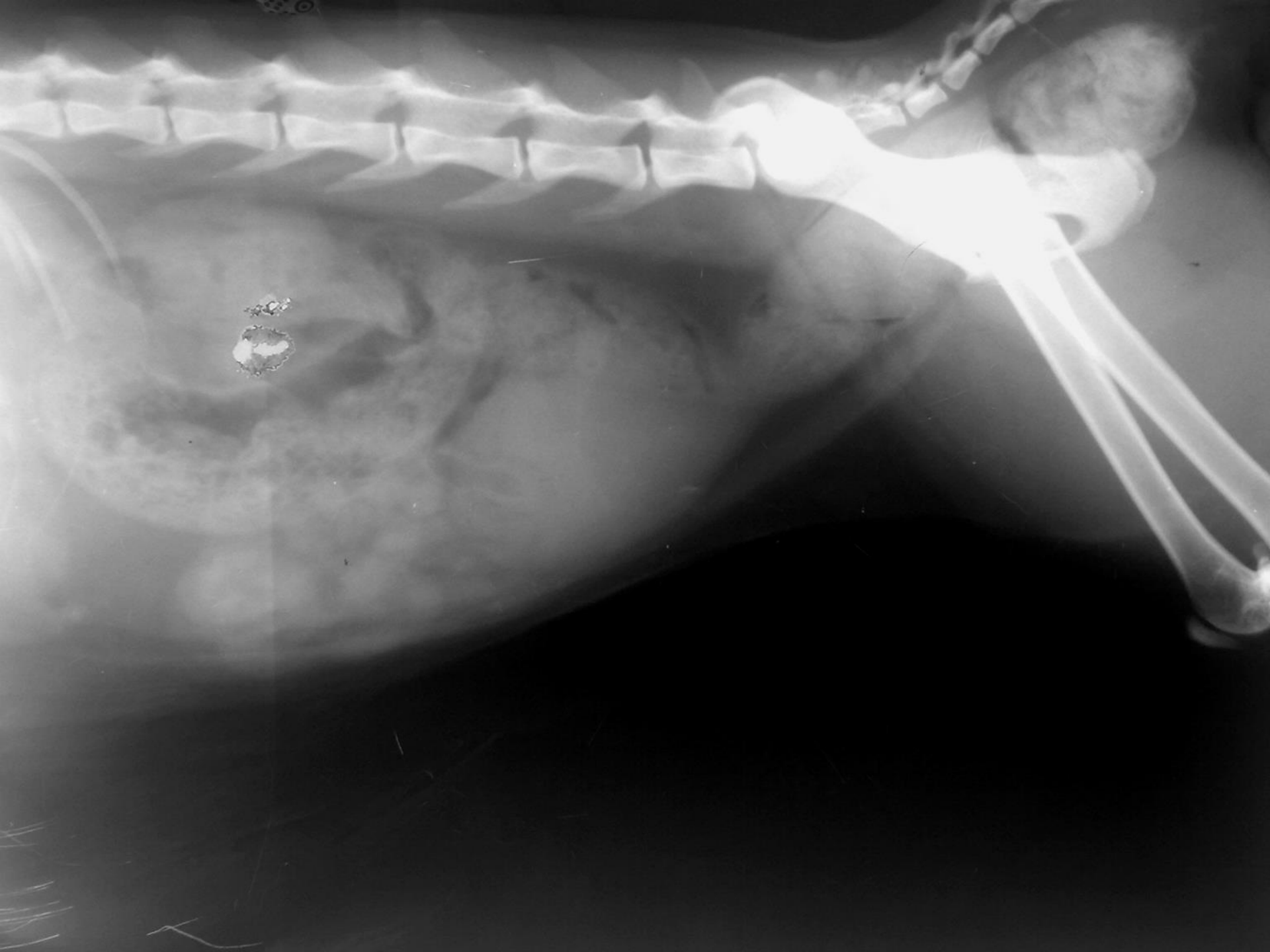

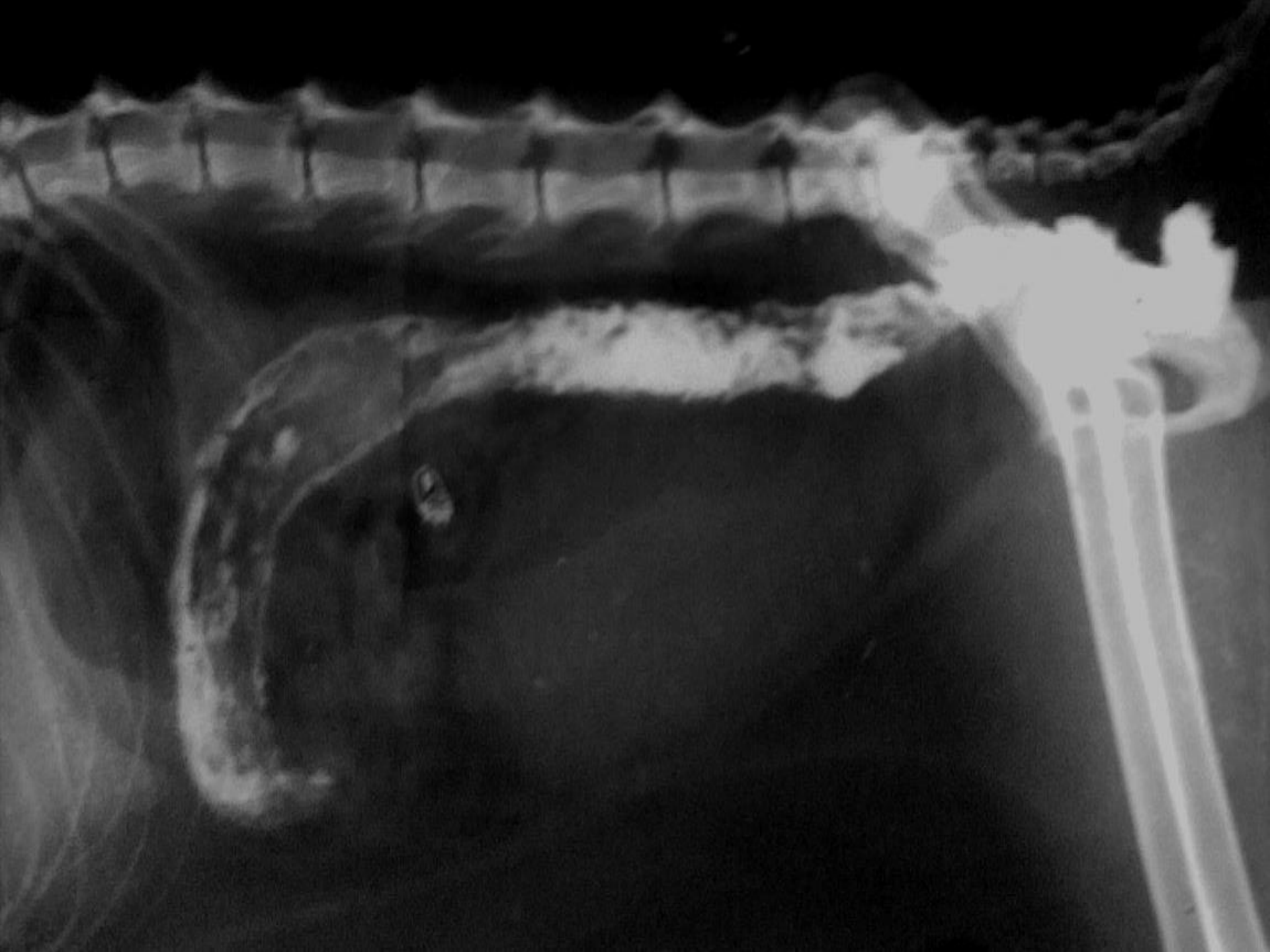

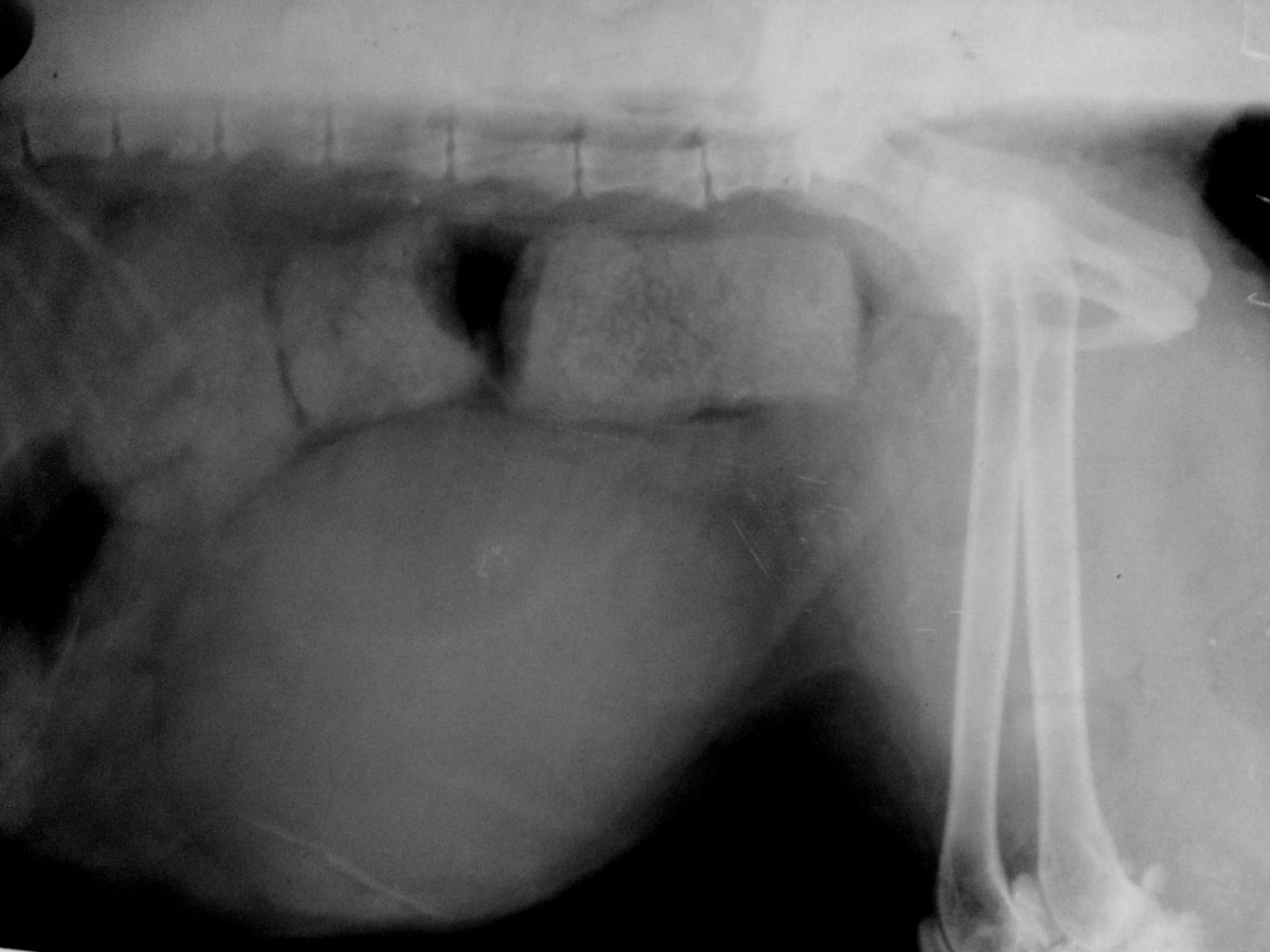

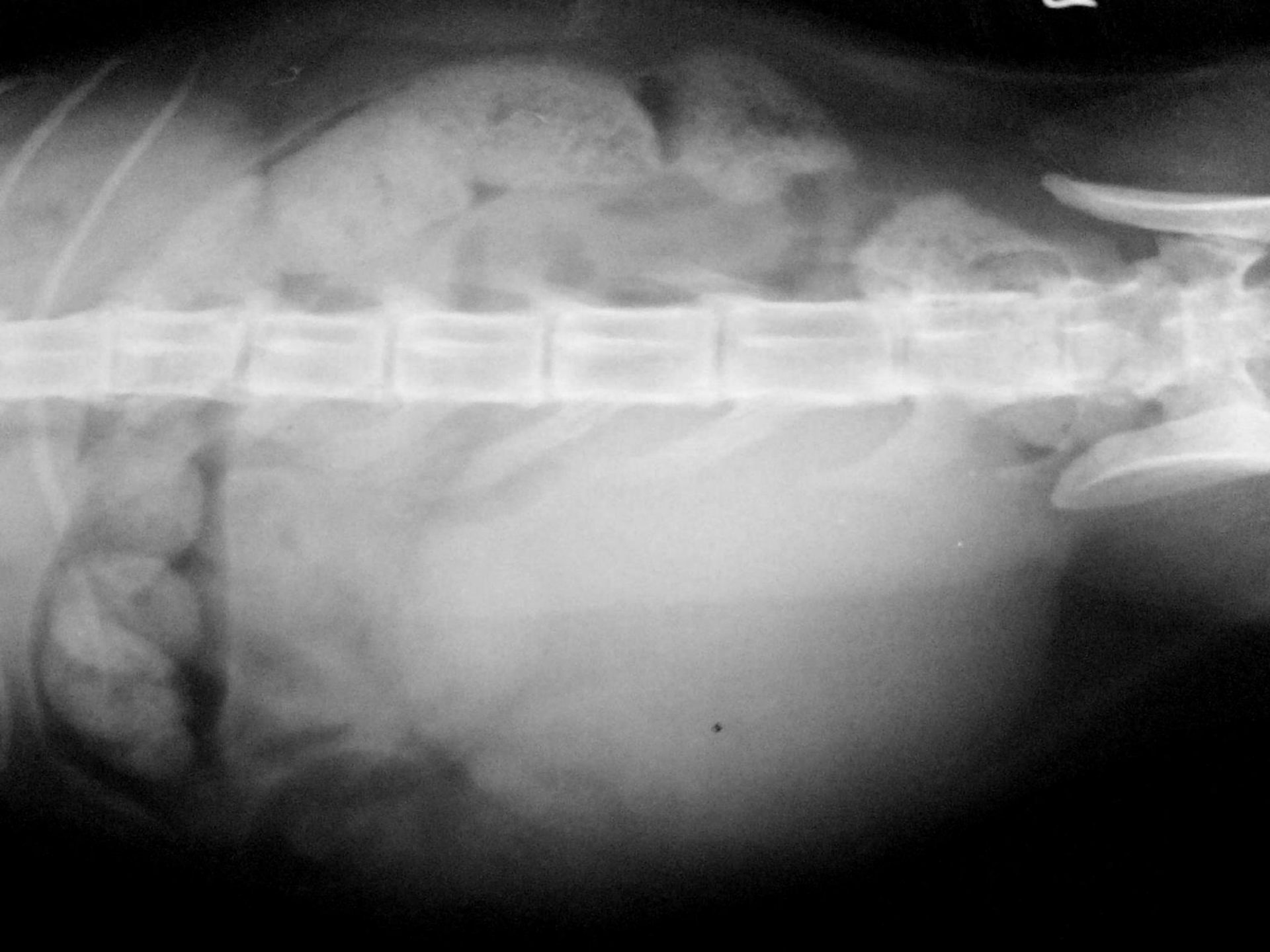

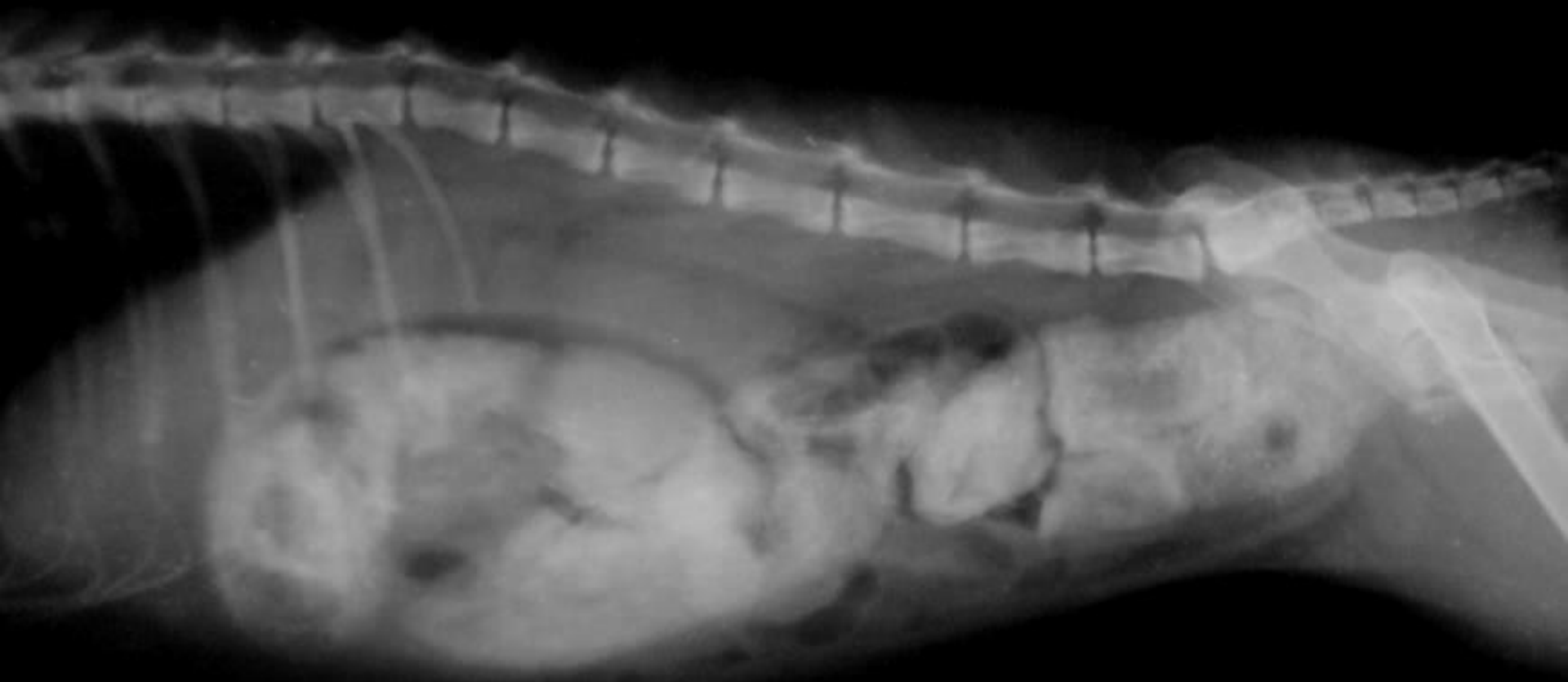

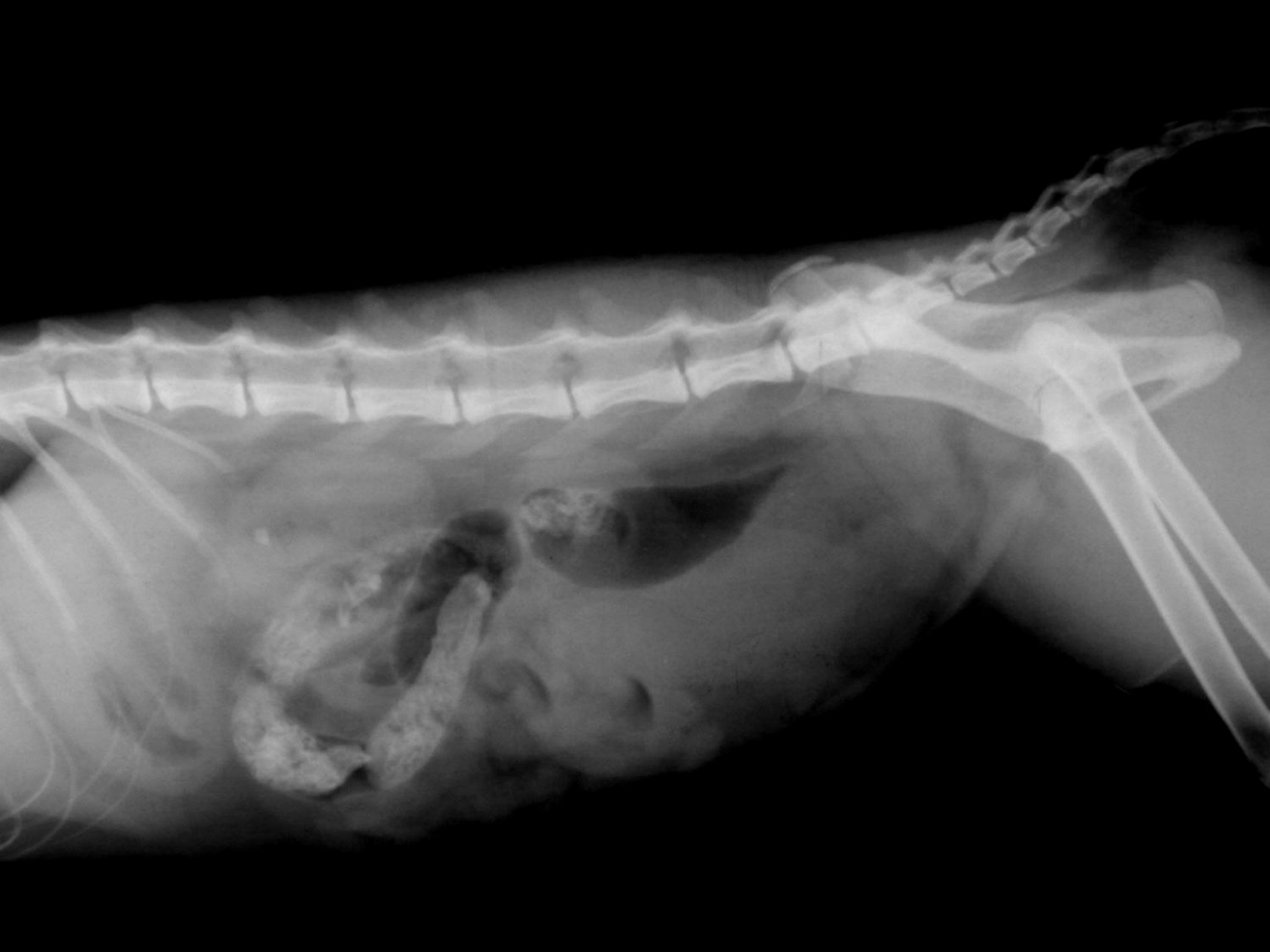

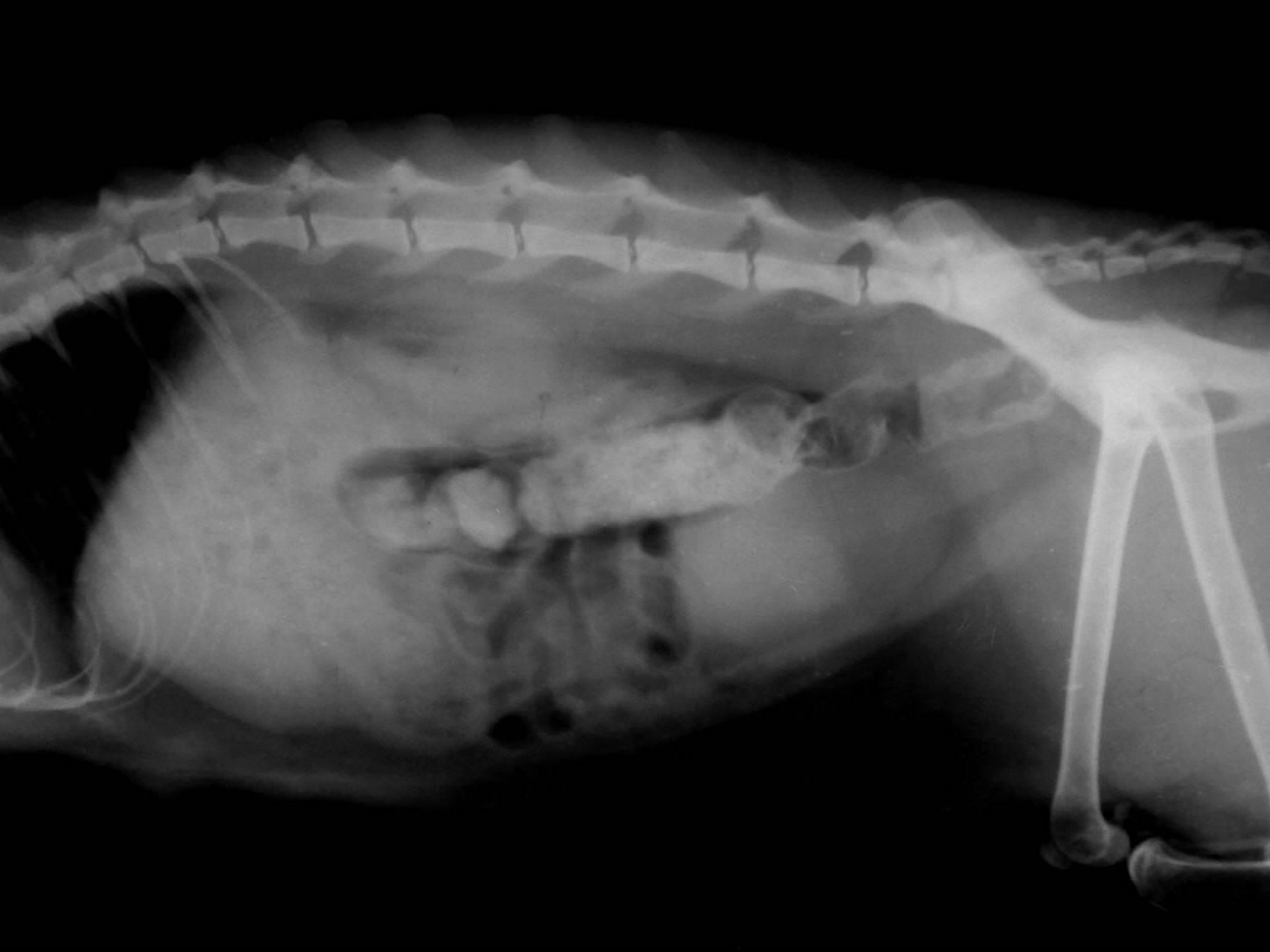

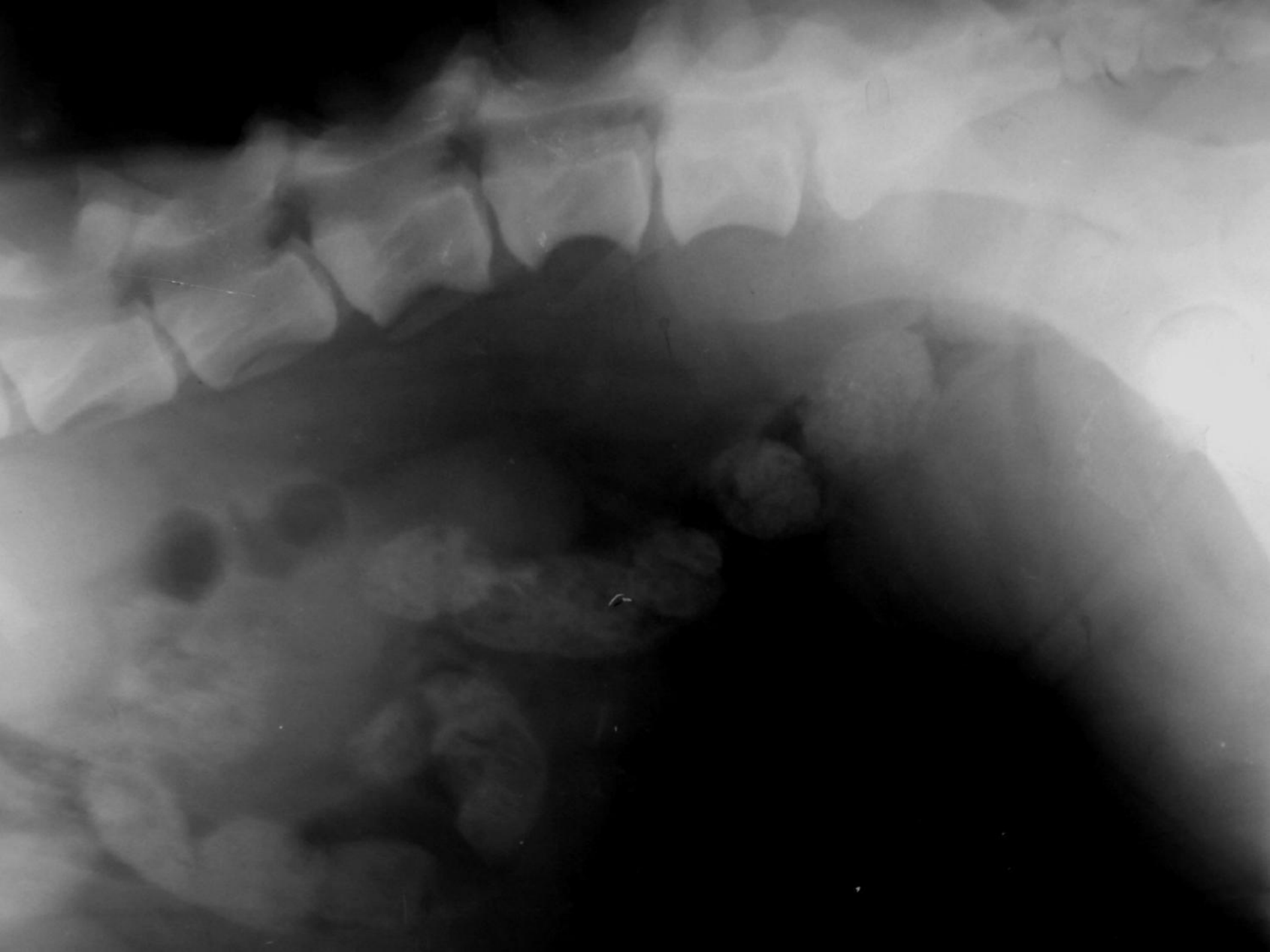

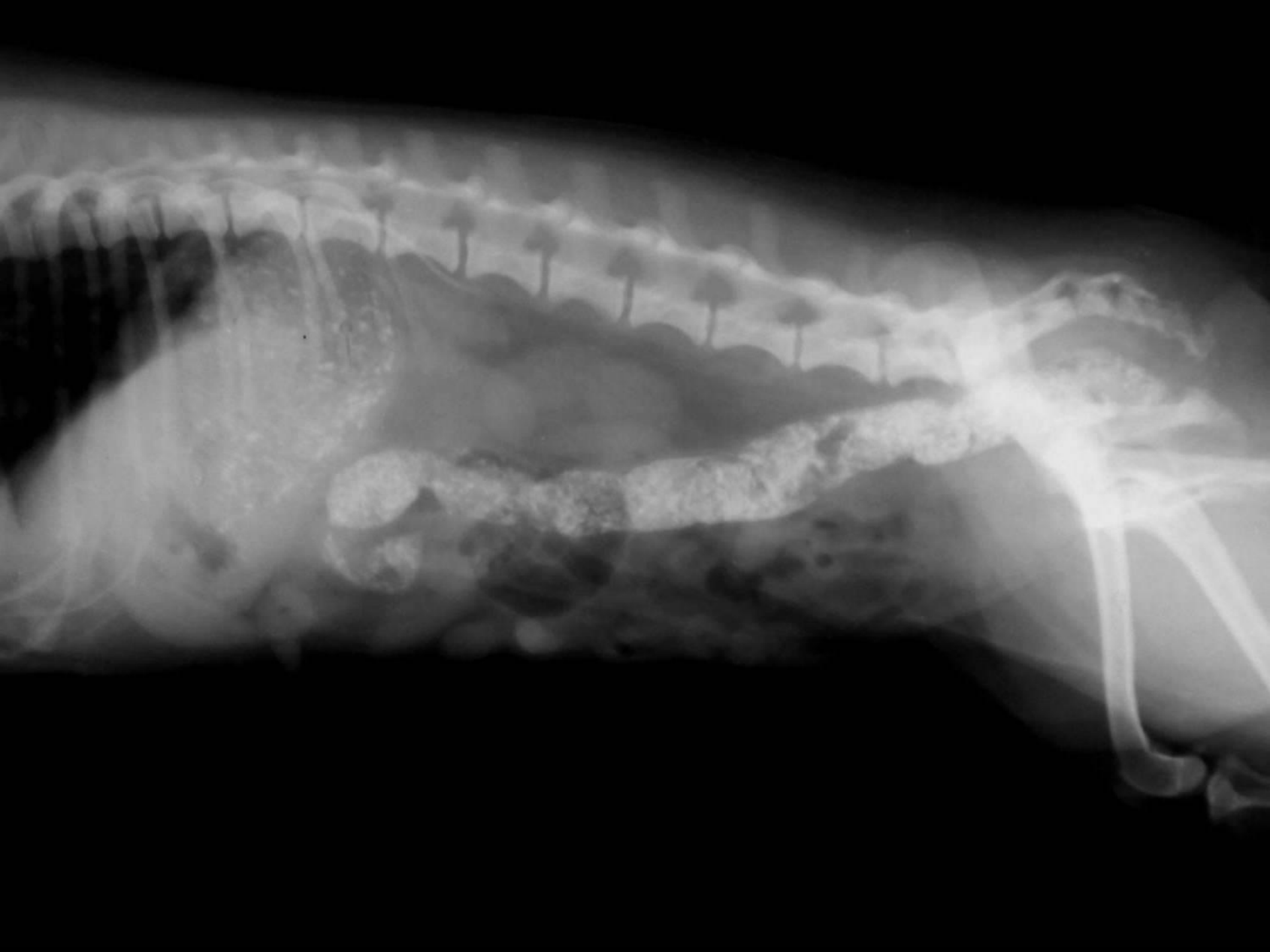

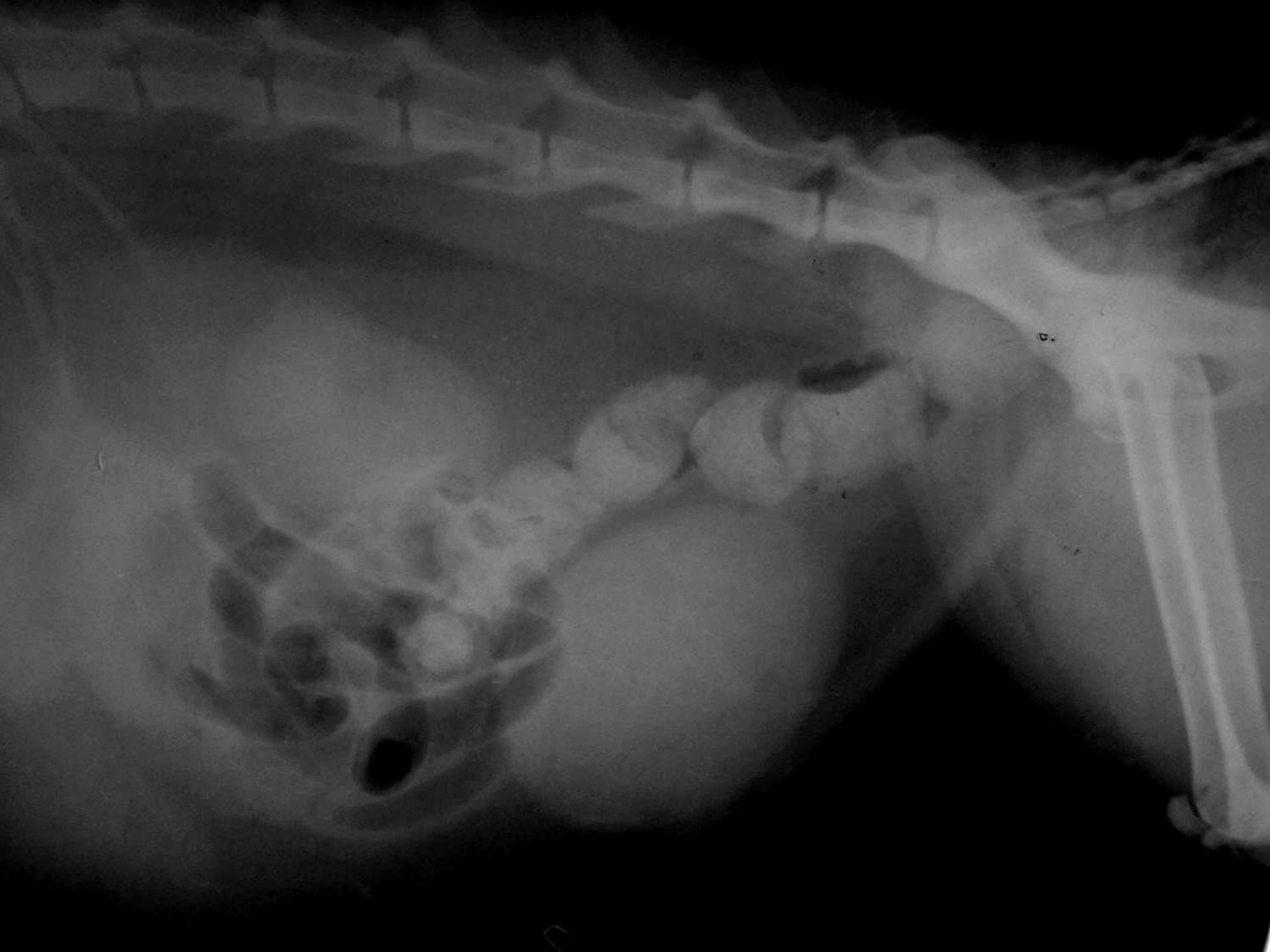

Urinary bladder



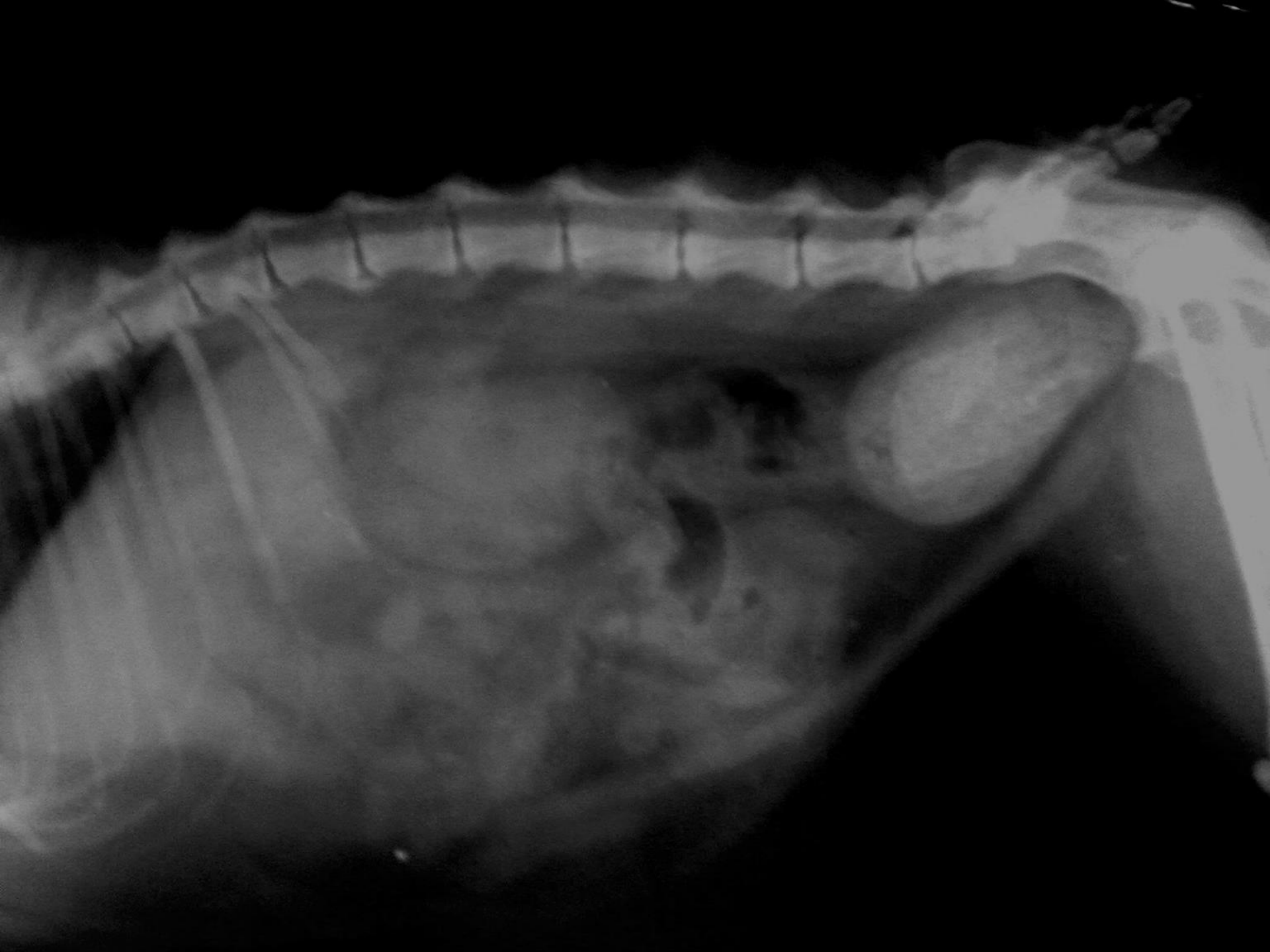

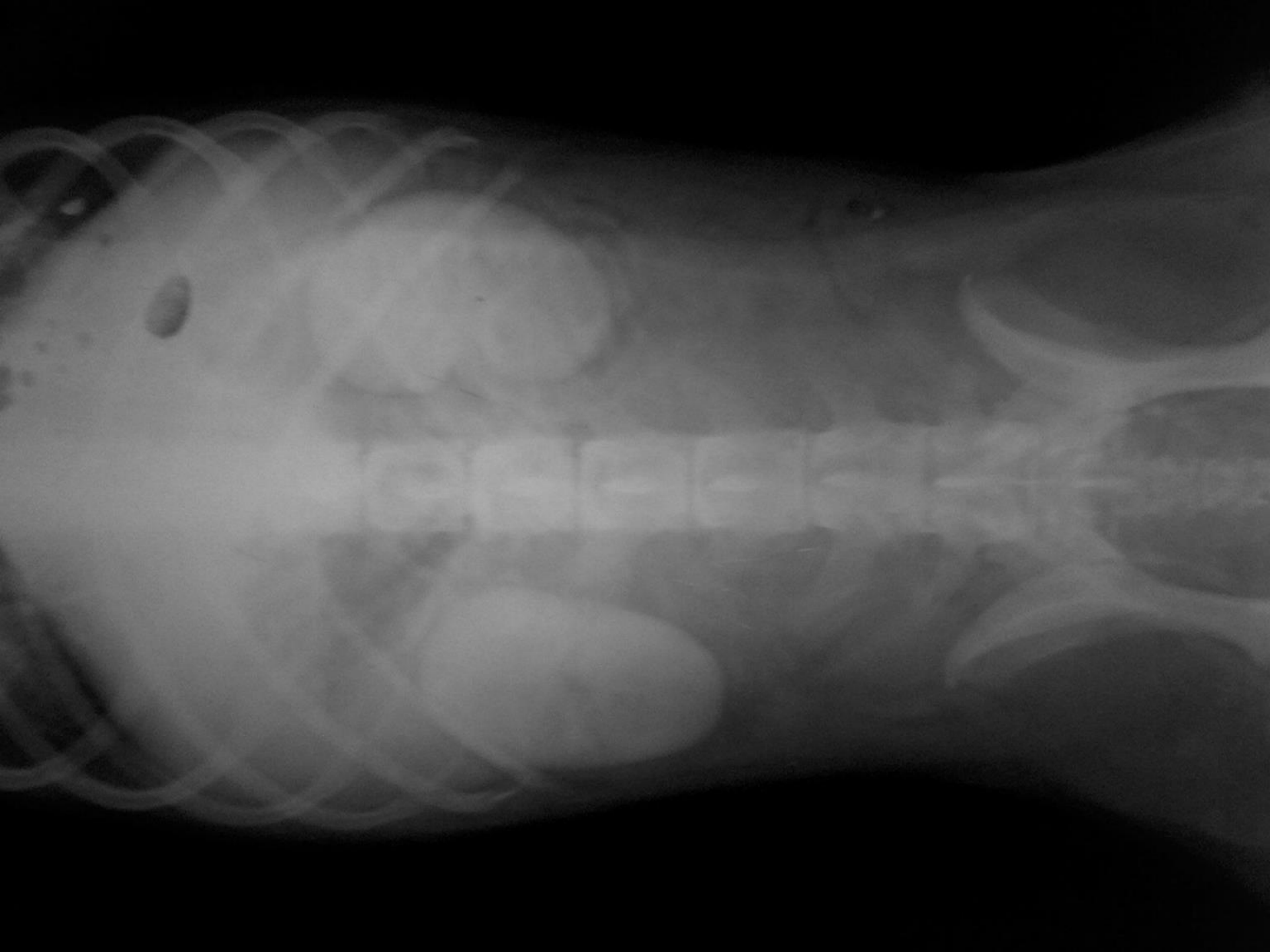

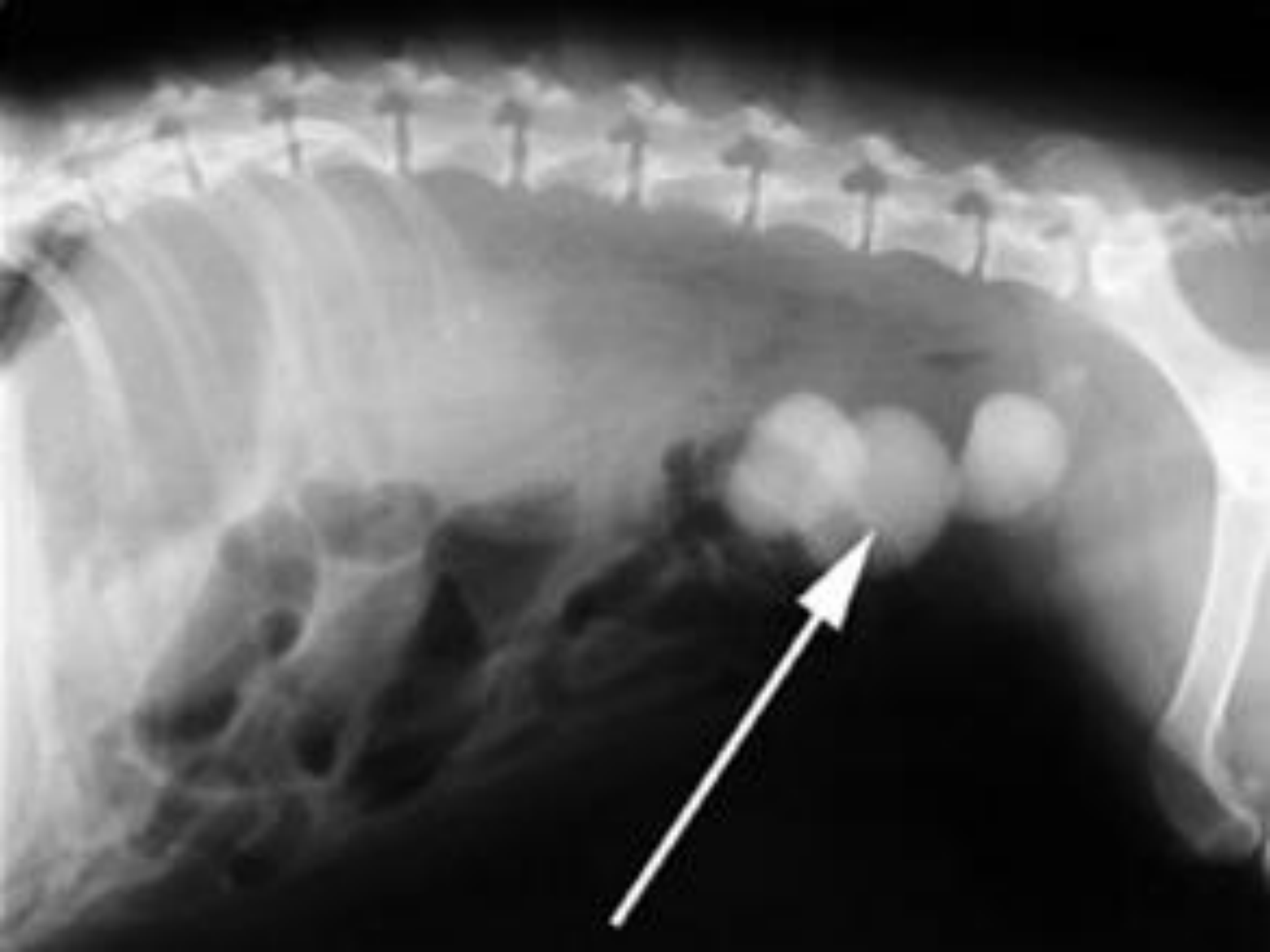

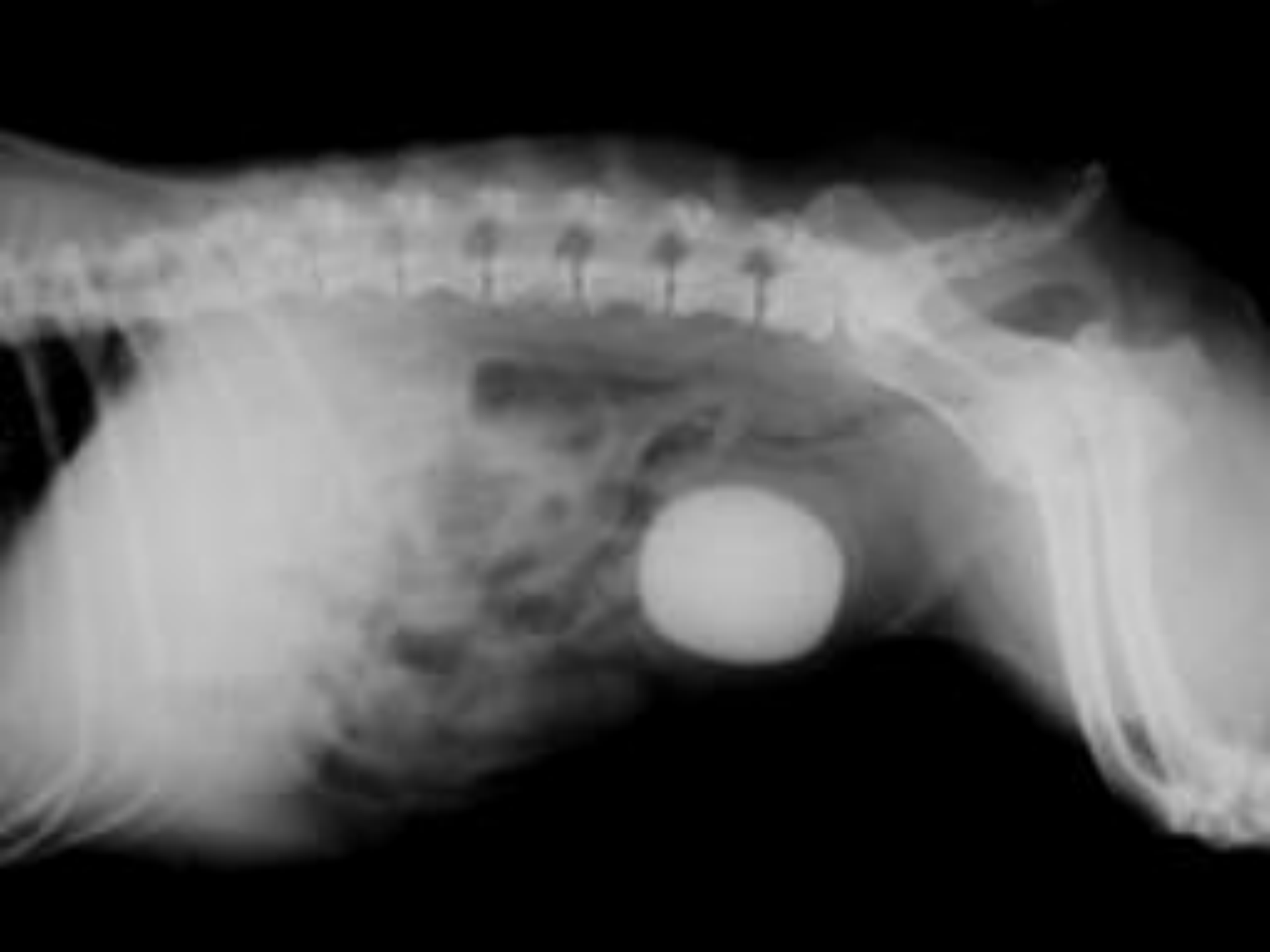

Jan 15, 2014

Abdomen caudal lat.
0.186.1
Size
18x1
Sex

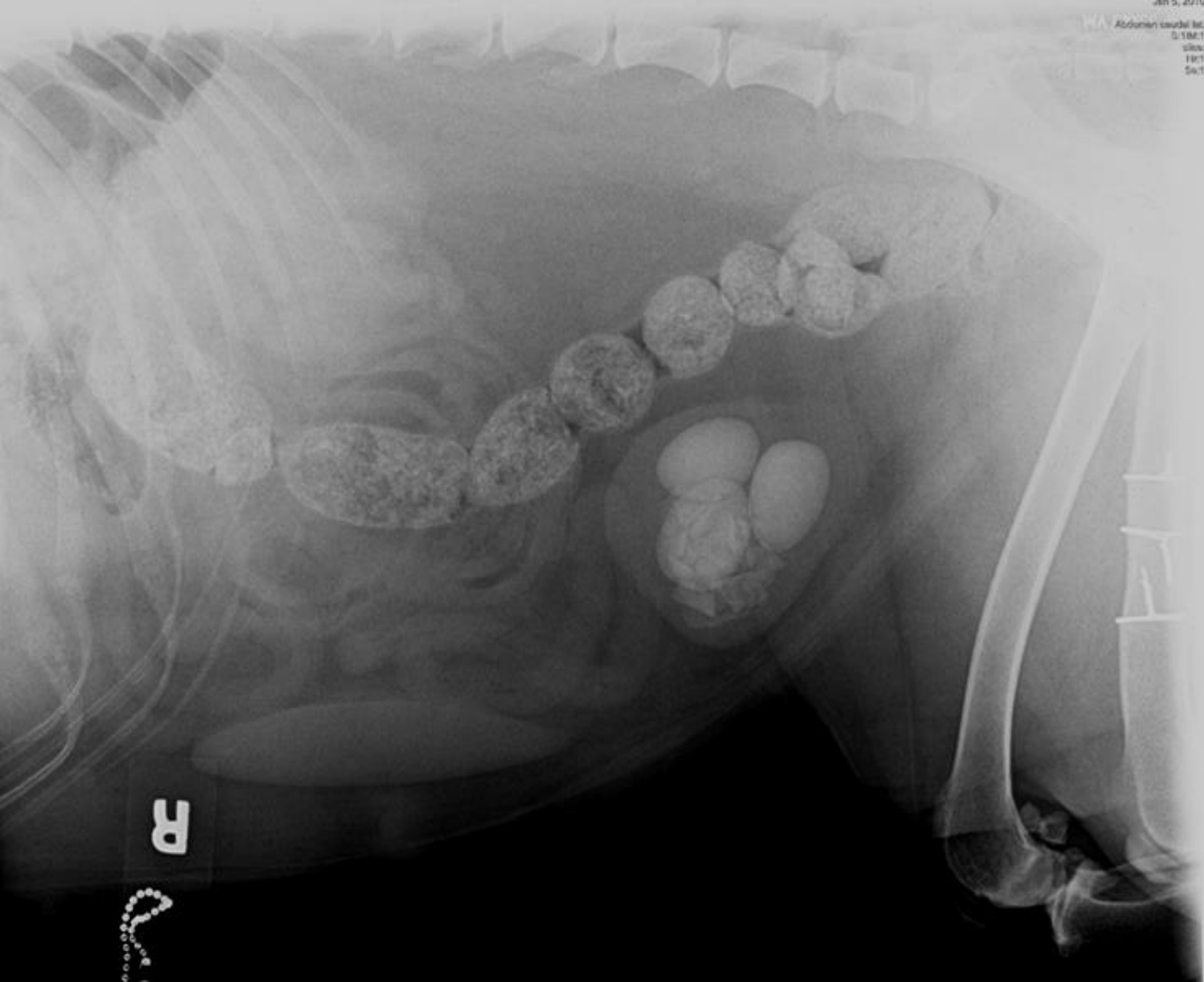

30



Cystography









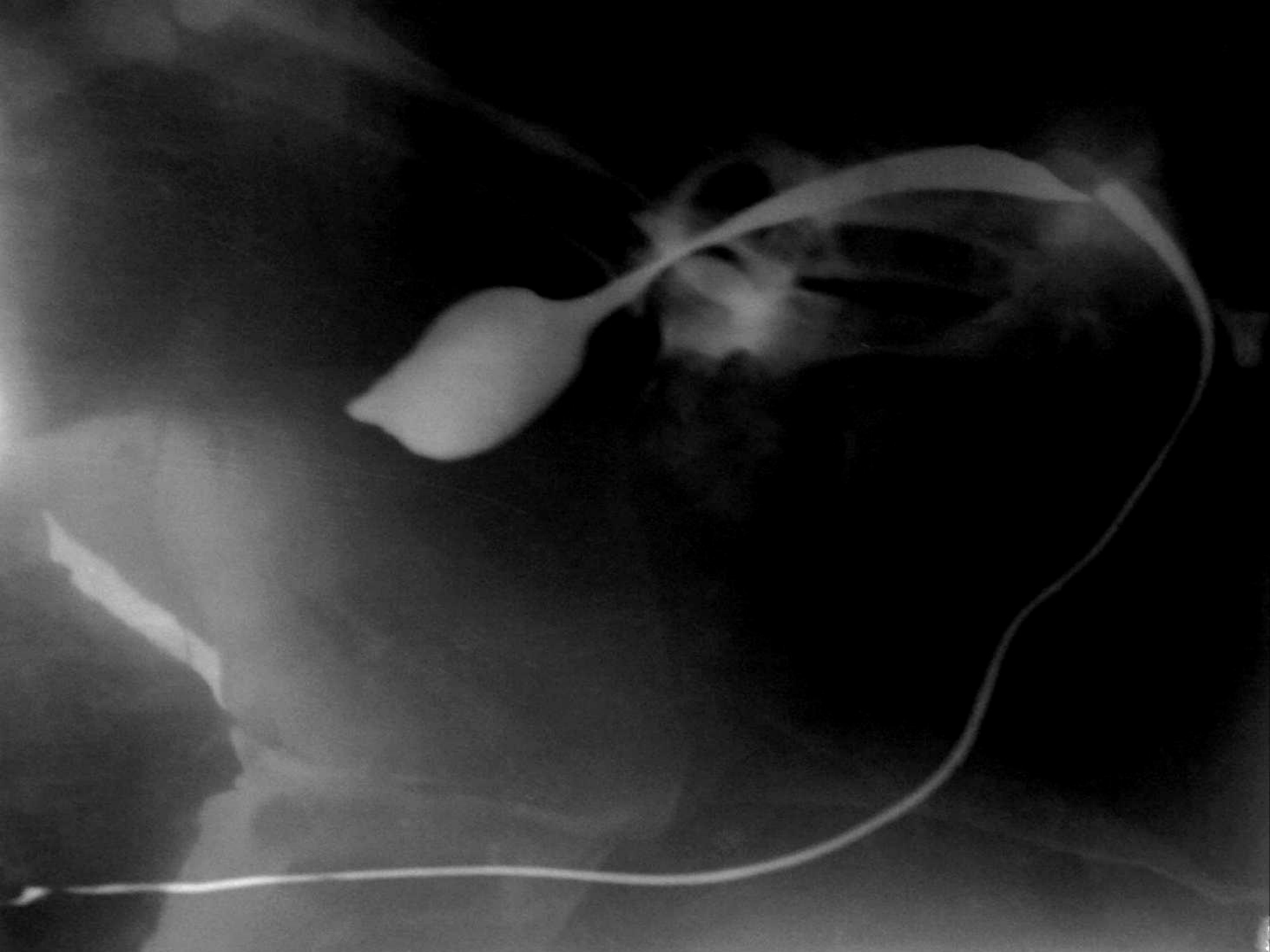

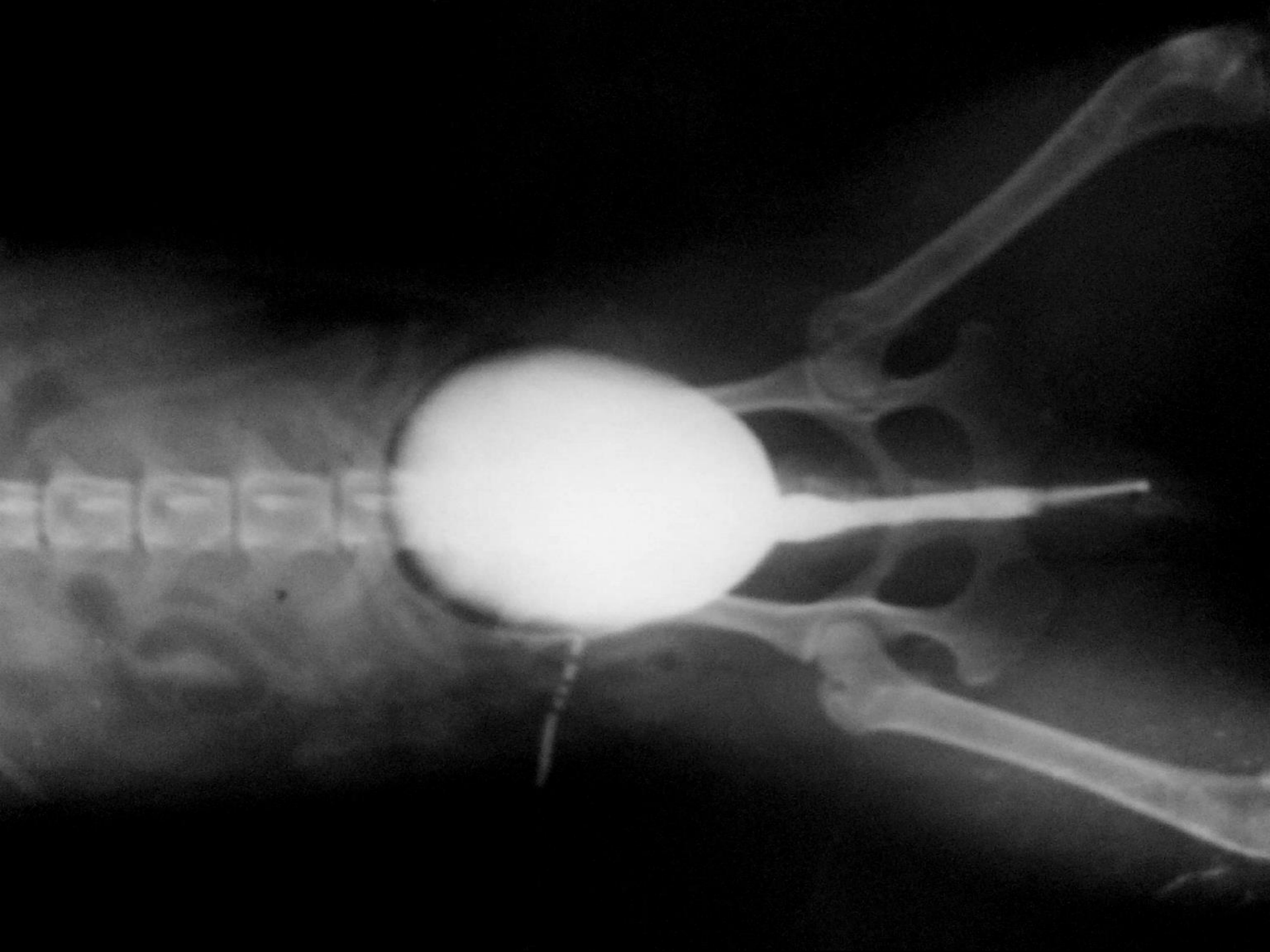

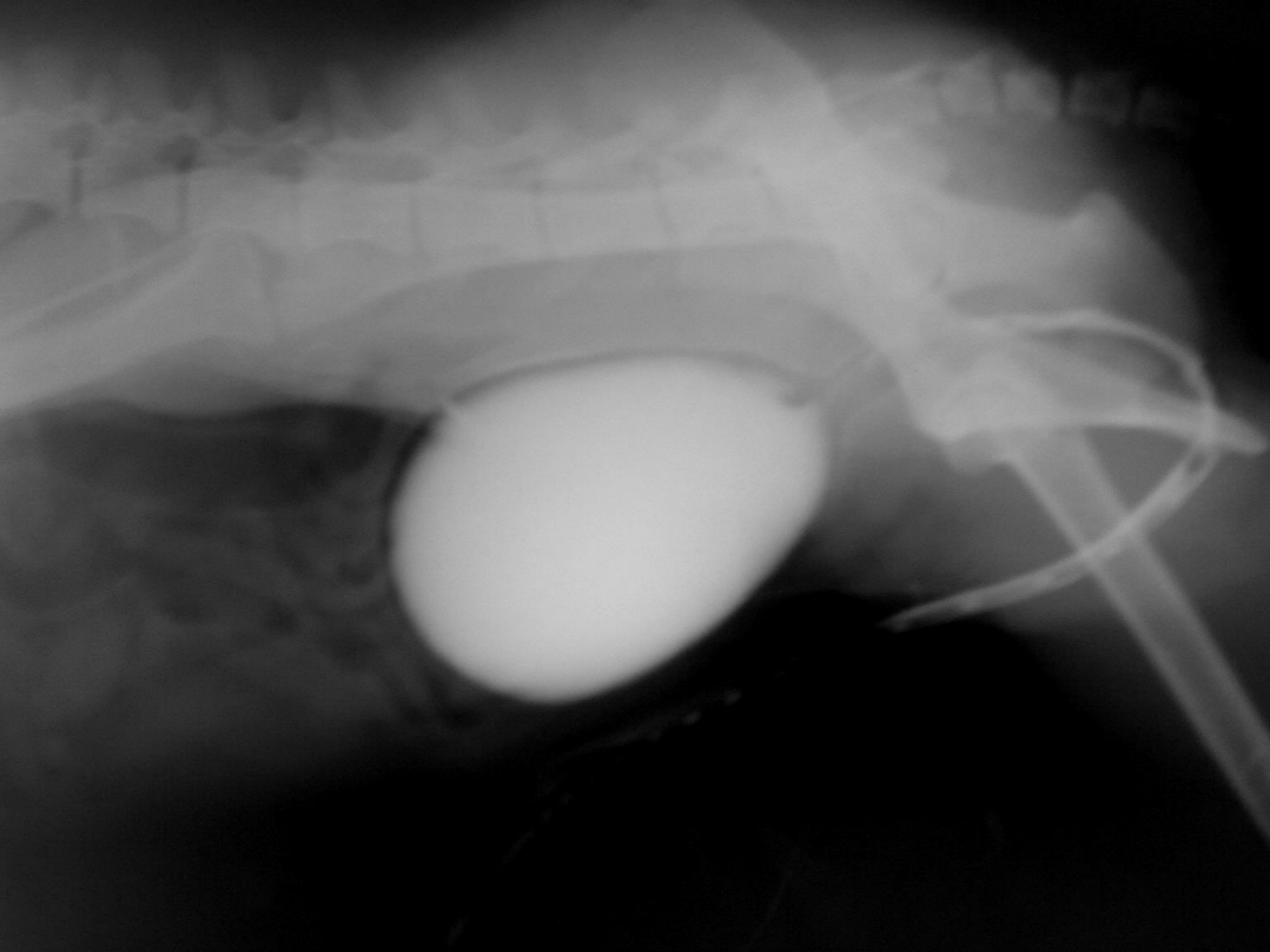

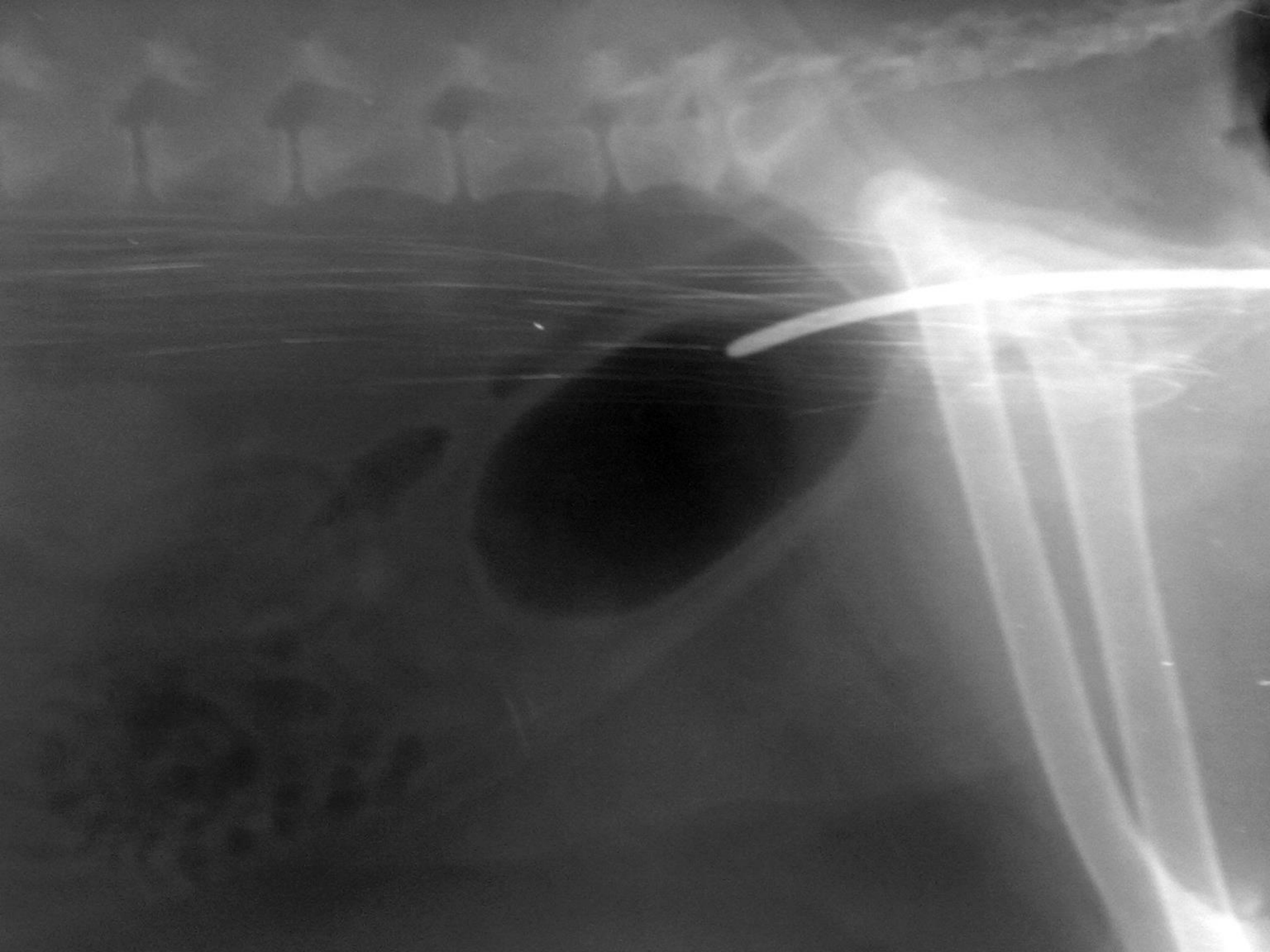

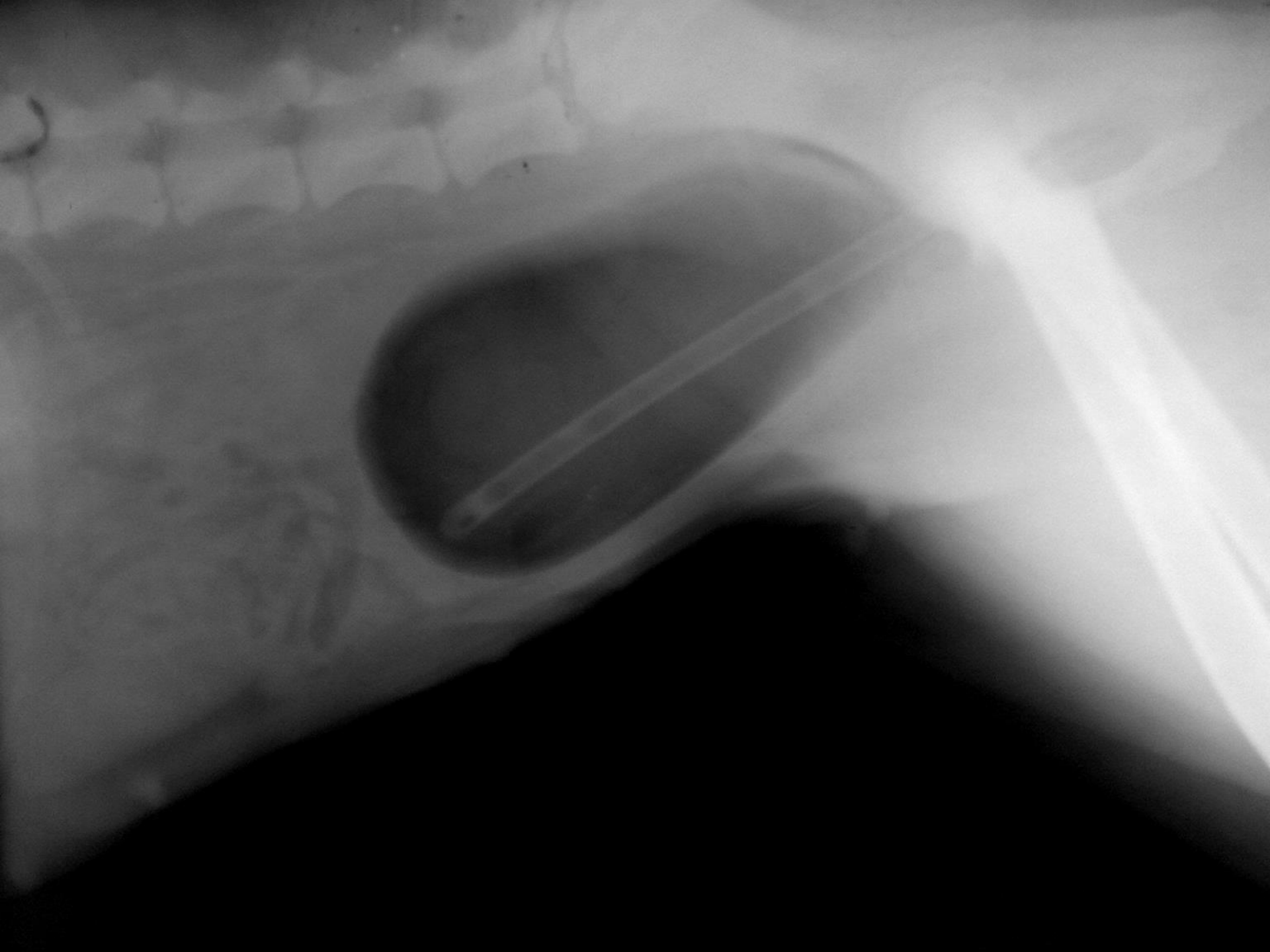

Uterus





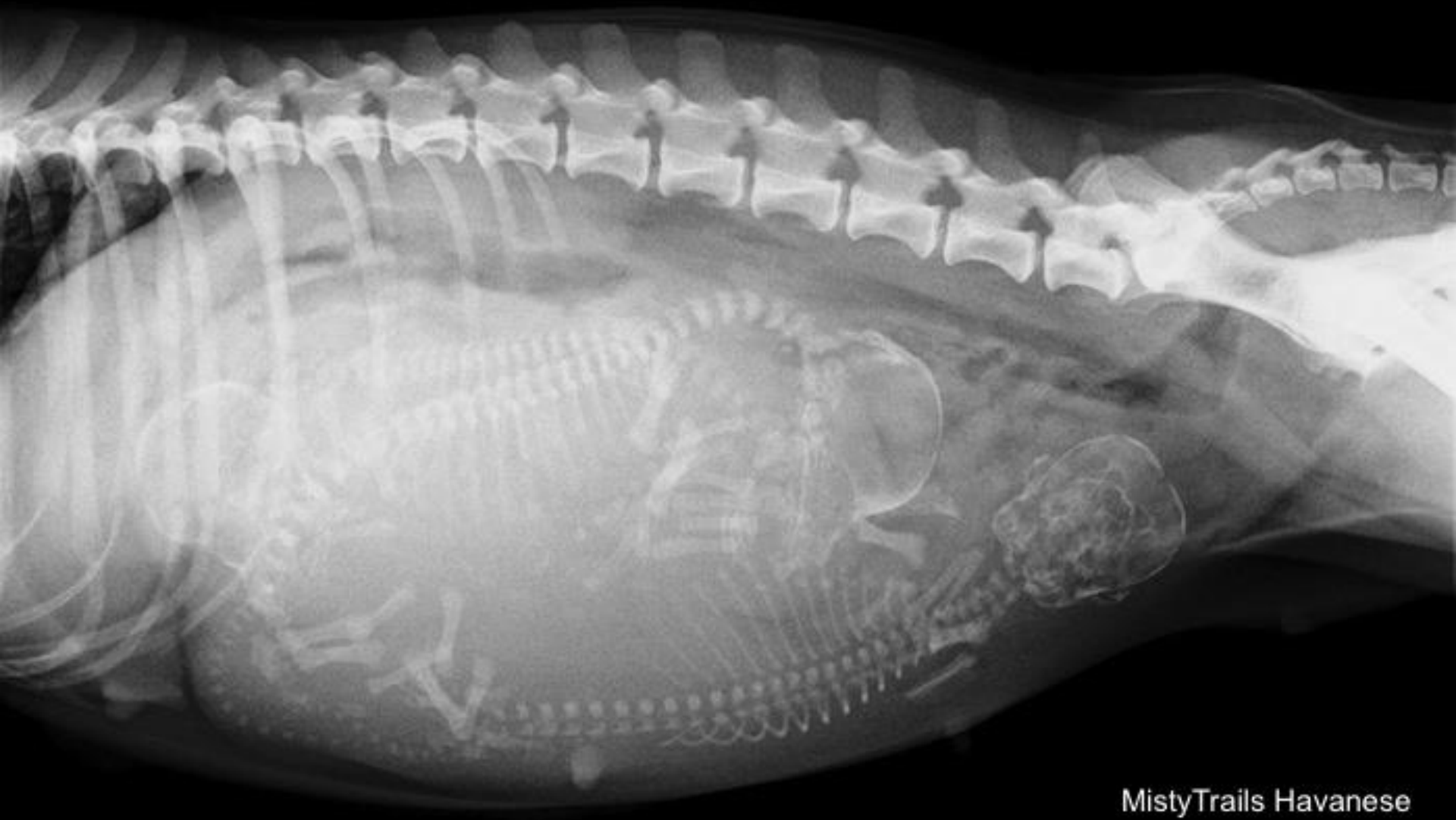

MistyTrails Havanese

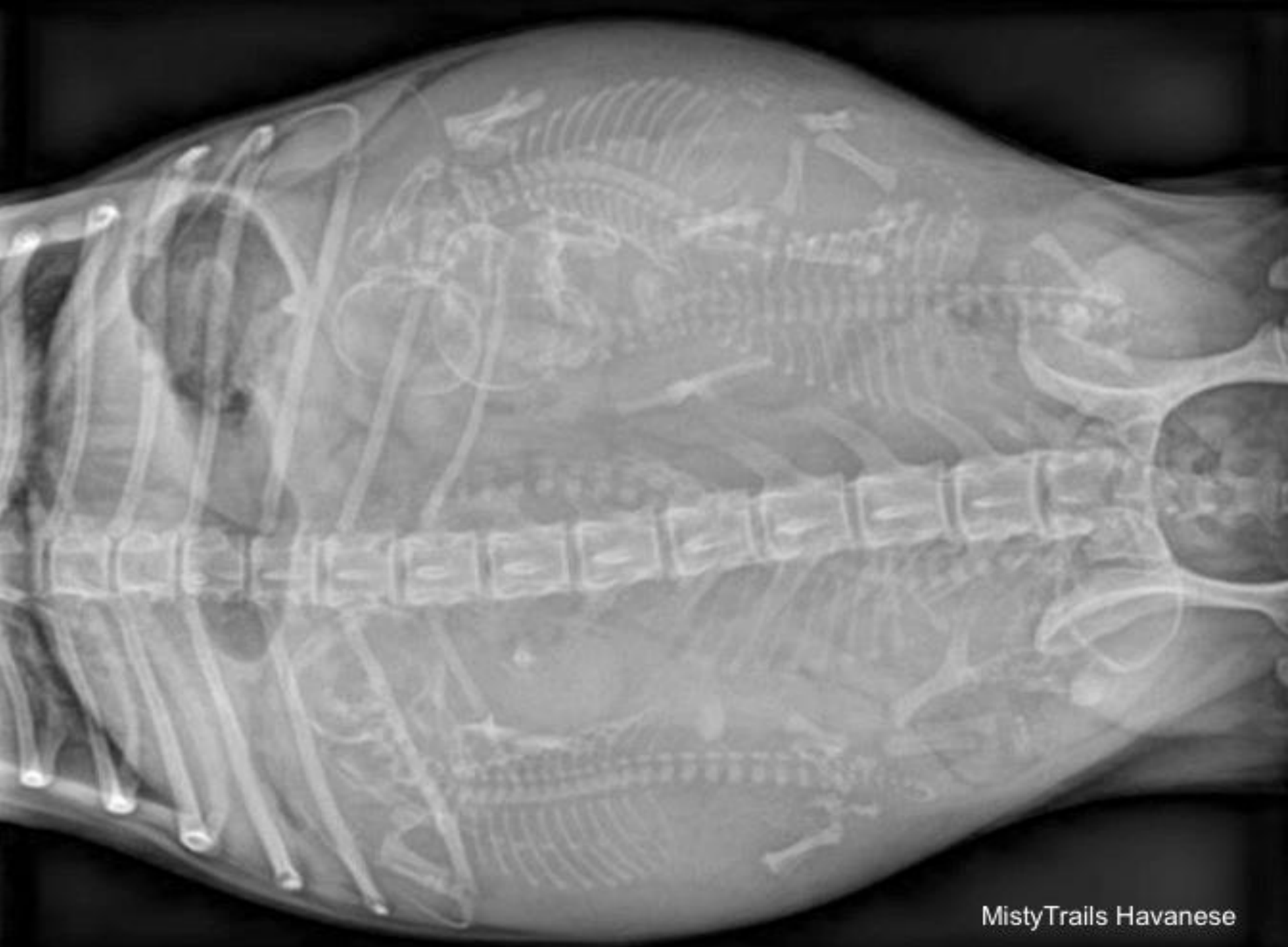

MistyTrails Havanese



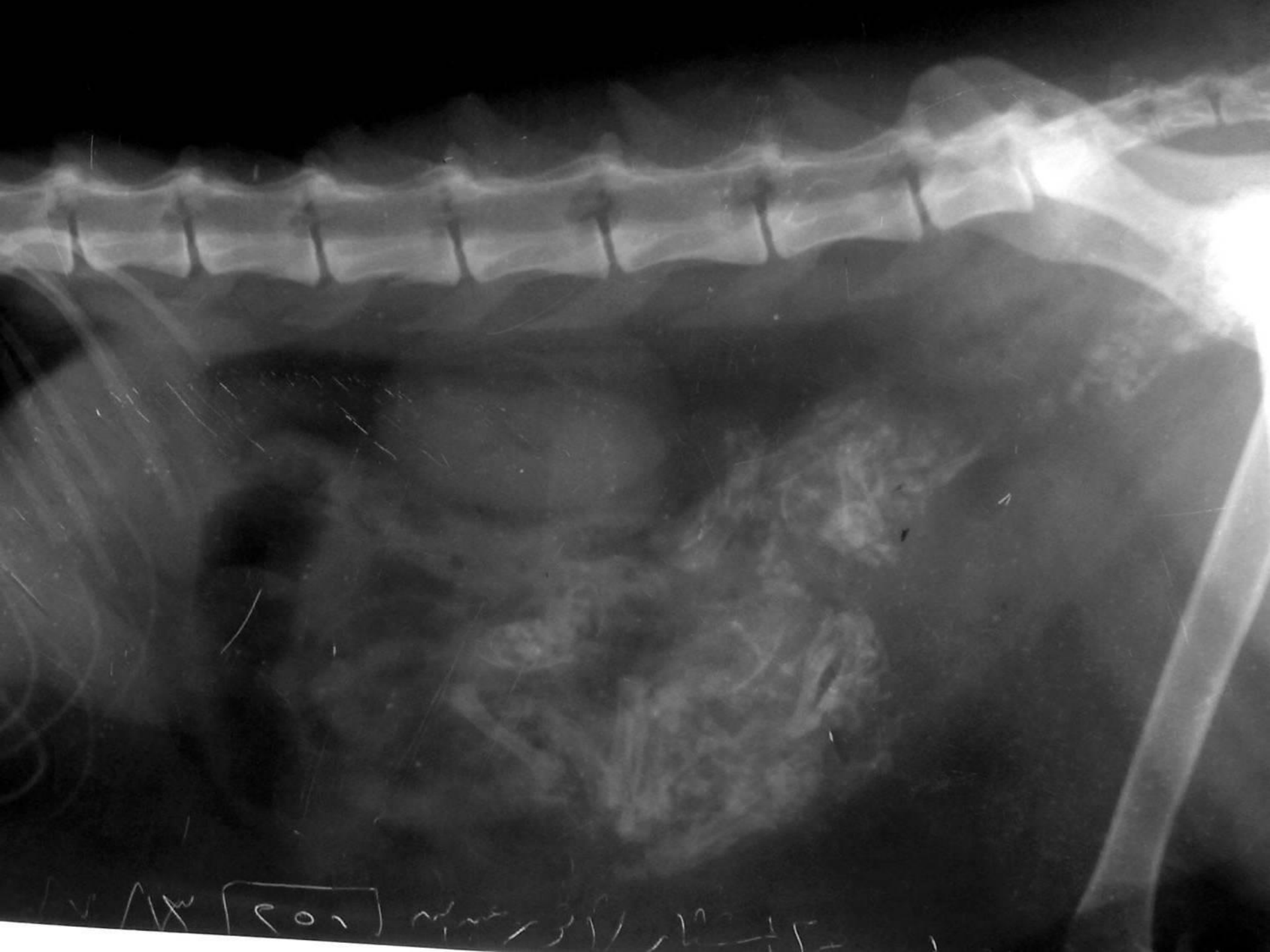

1/11/50 [501] m. 3/11, 12-15-















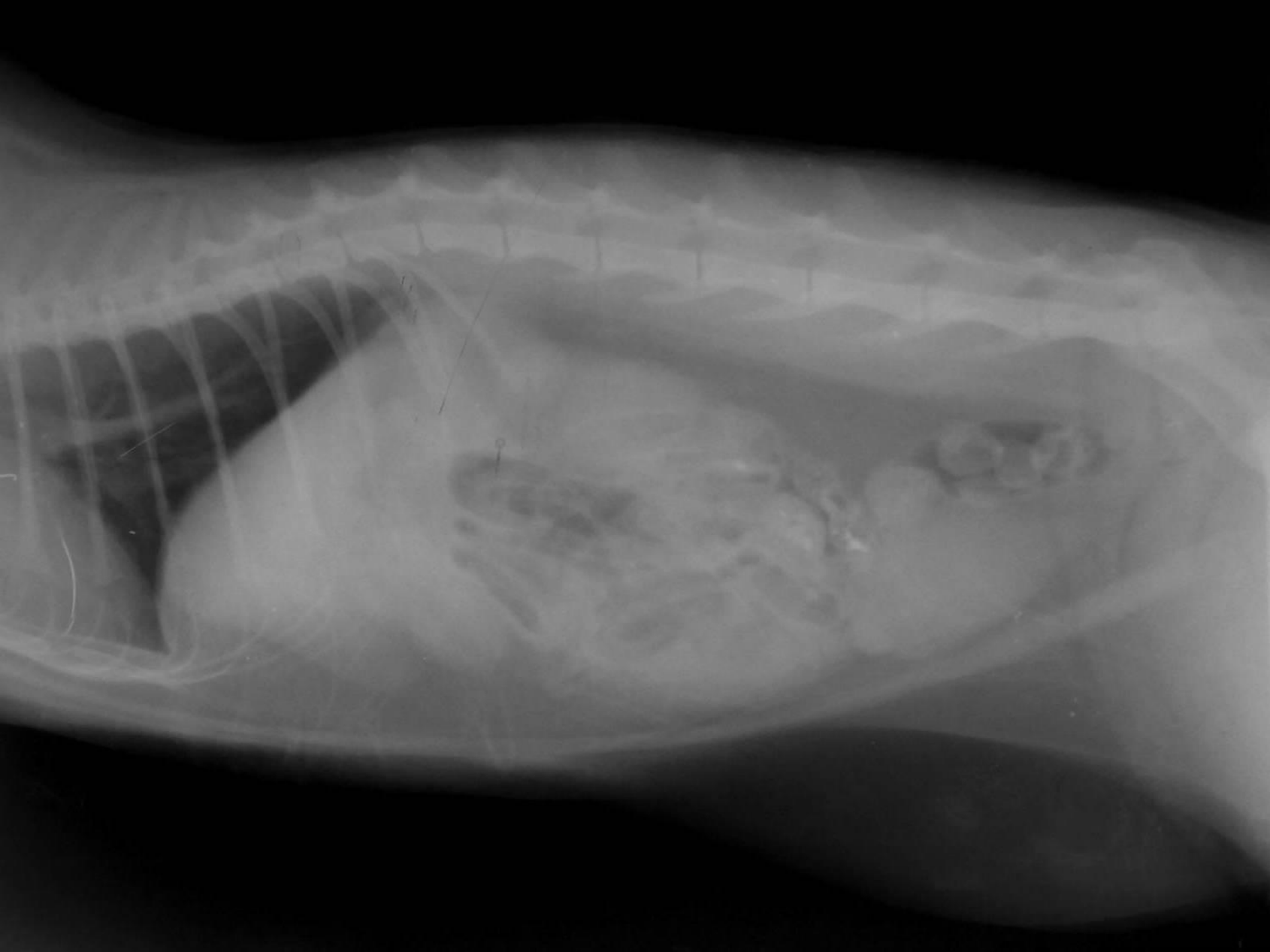

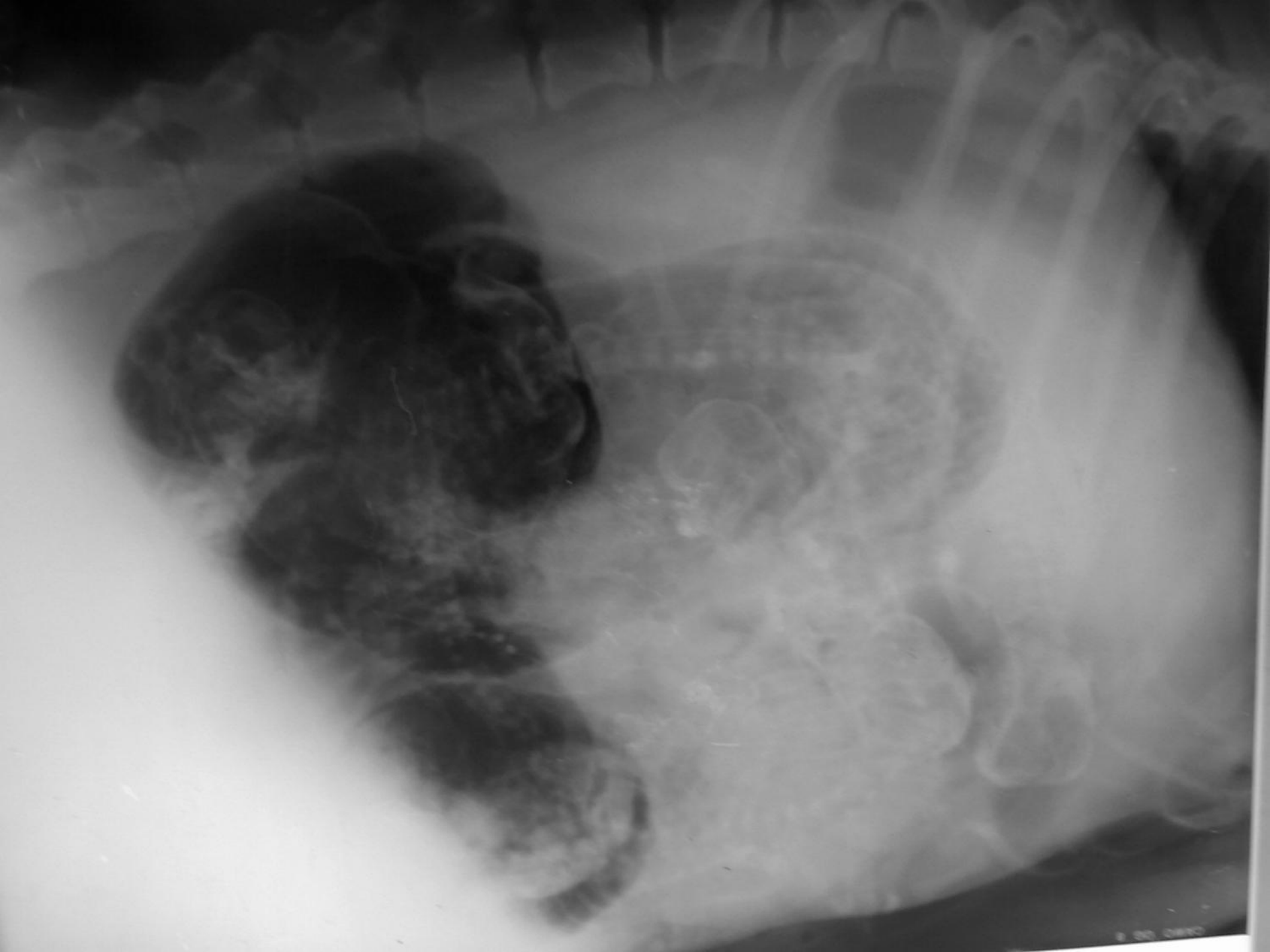

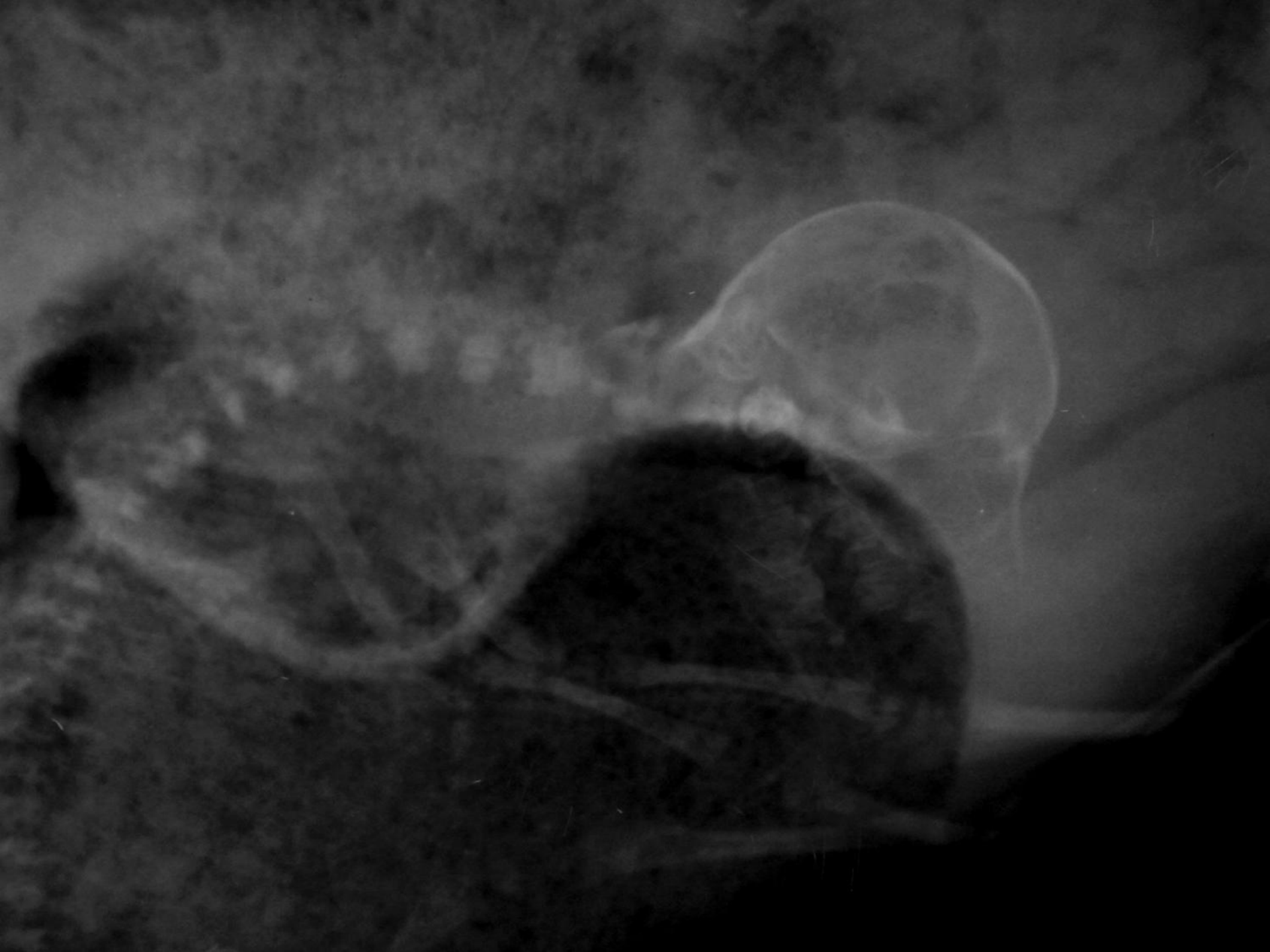

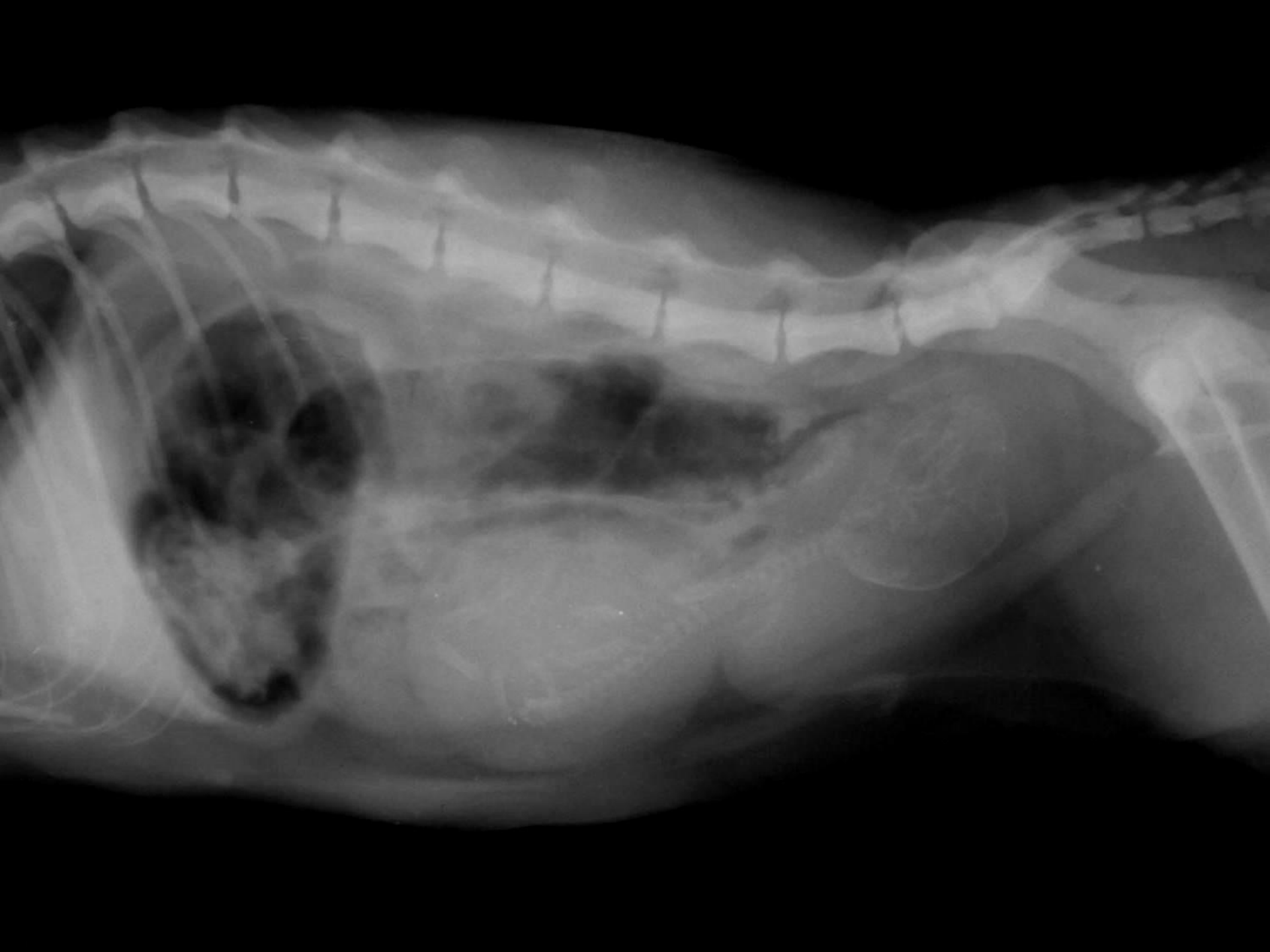

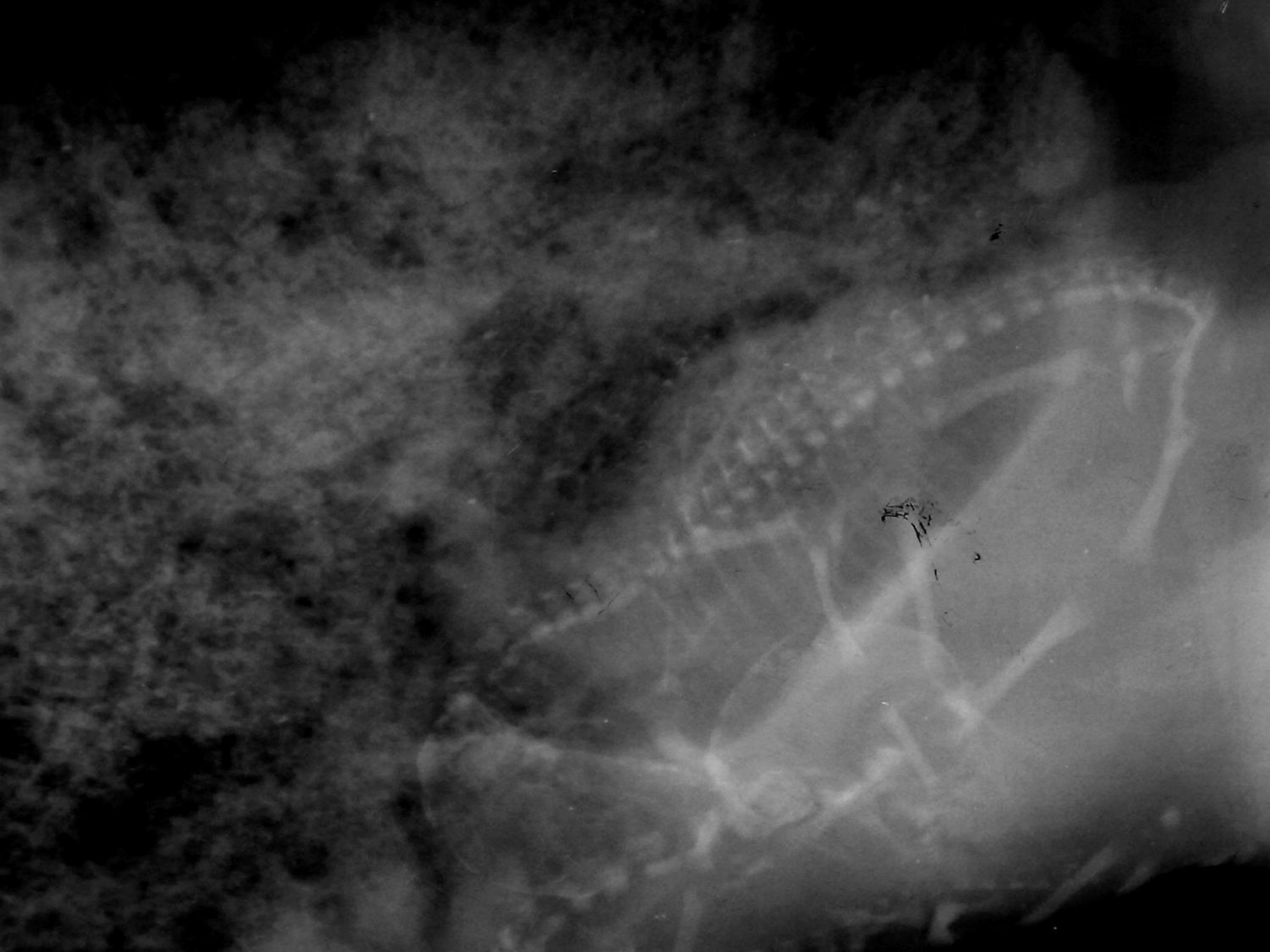

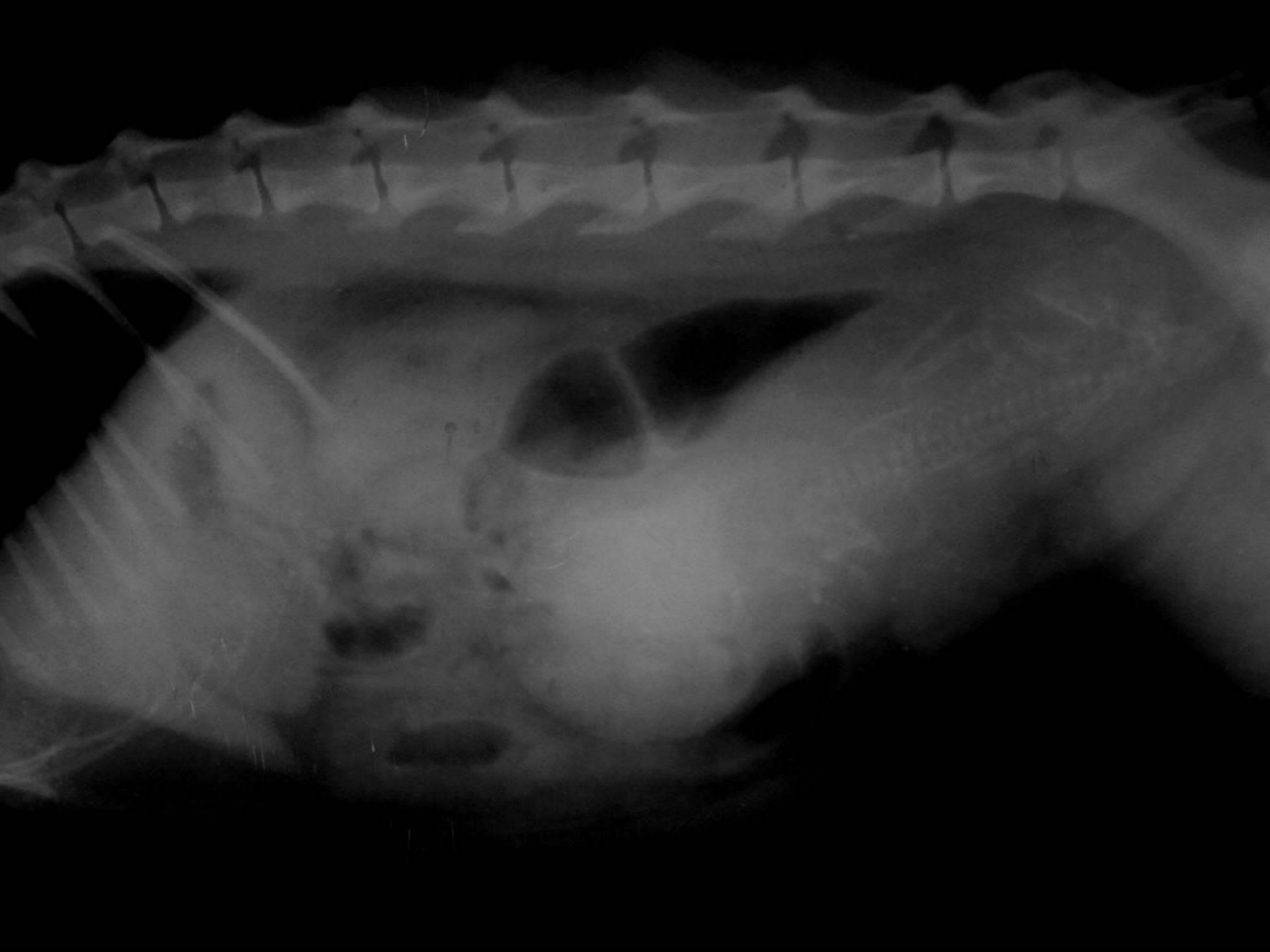

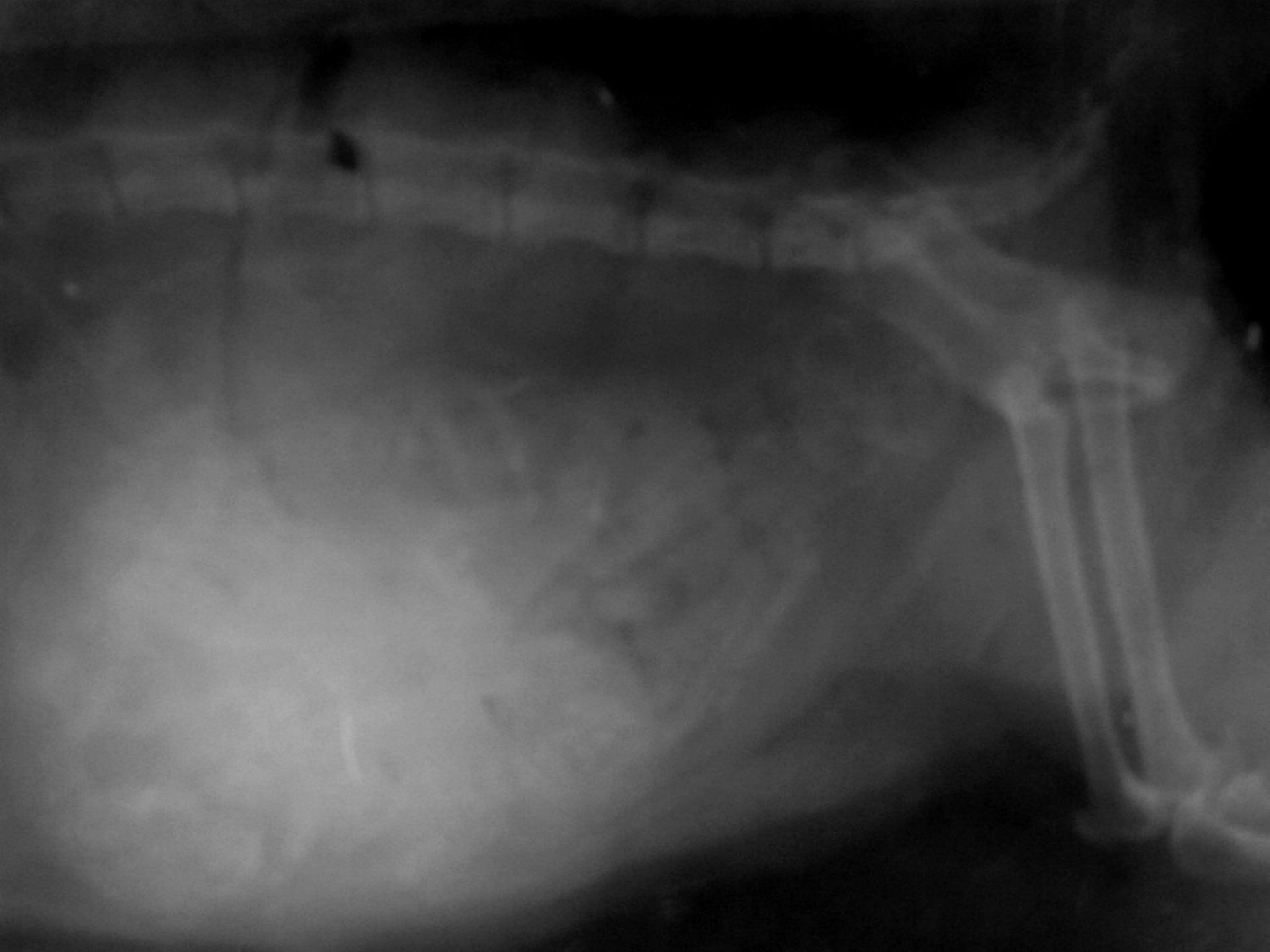

Pyometra

20

Img Trn: 01:11:5

N



**outline of pus-filled uterine horns
diagnostic for pyometra**



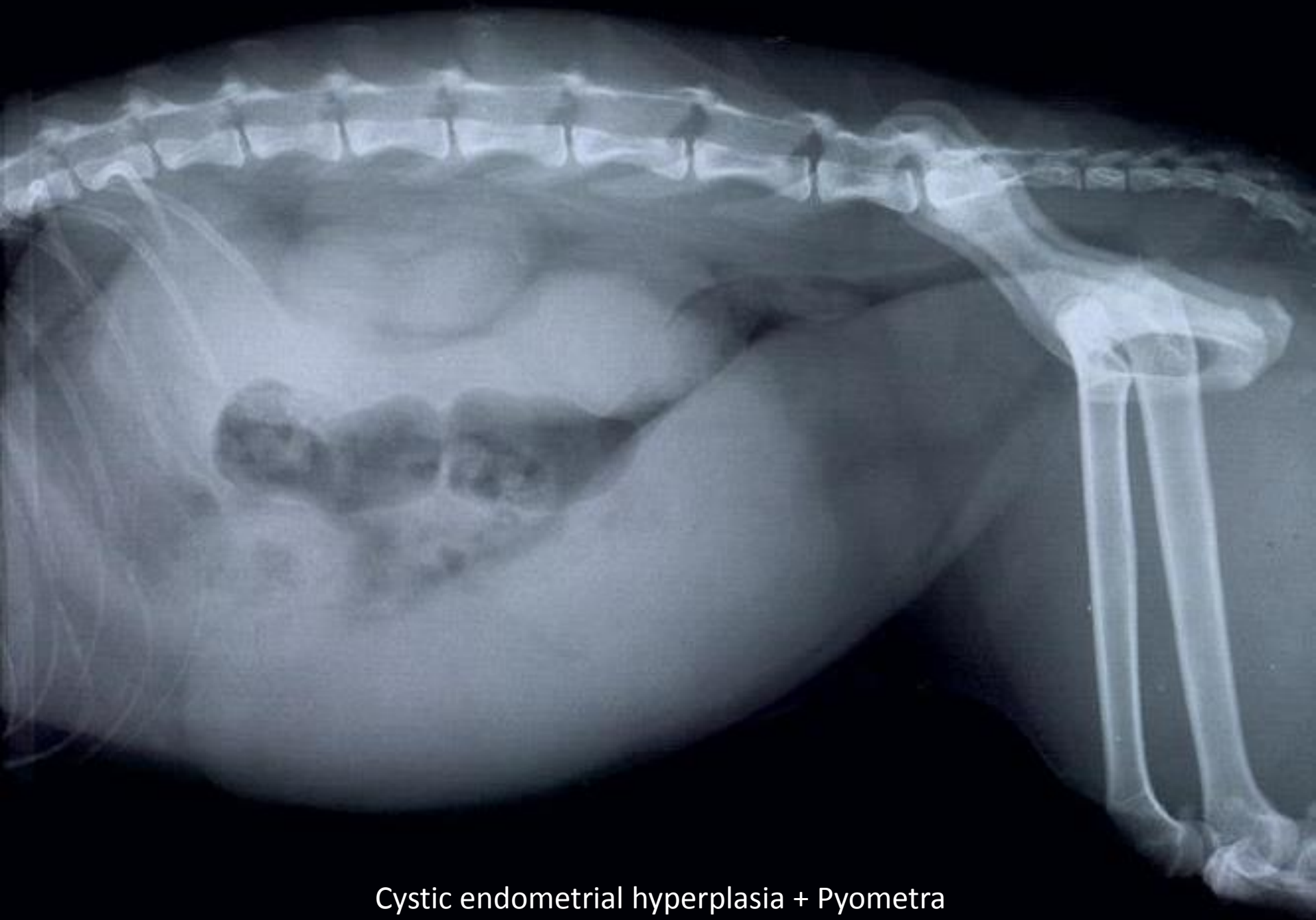

Cystic endometrial hyperplasia + Pyometra















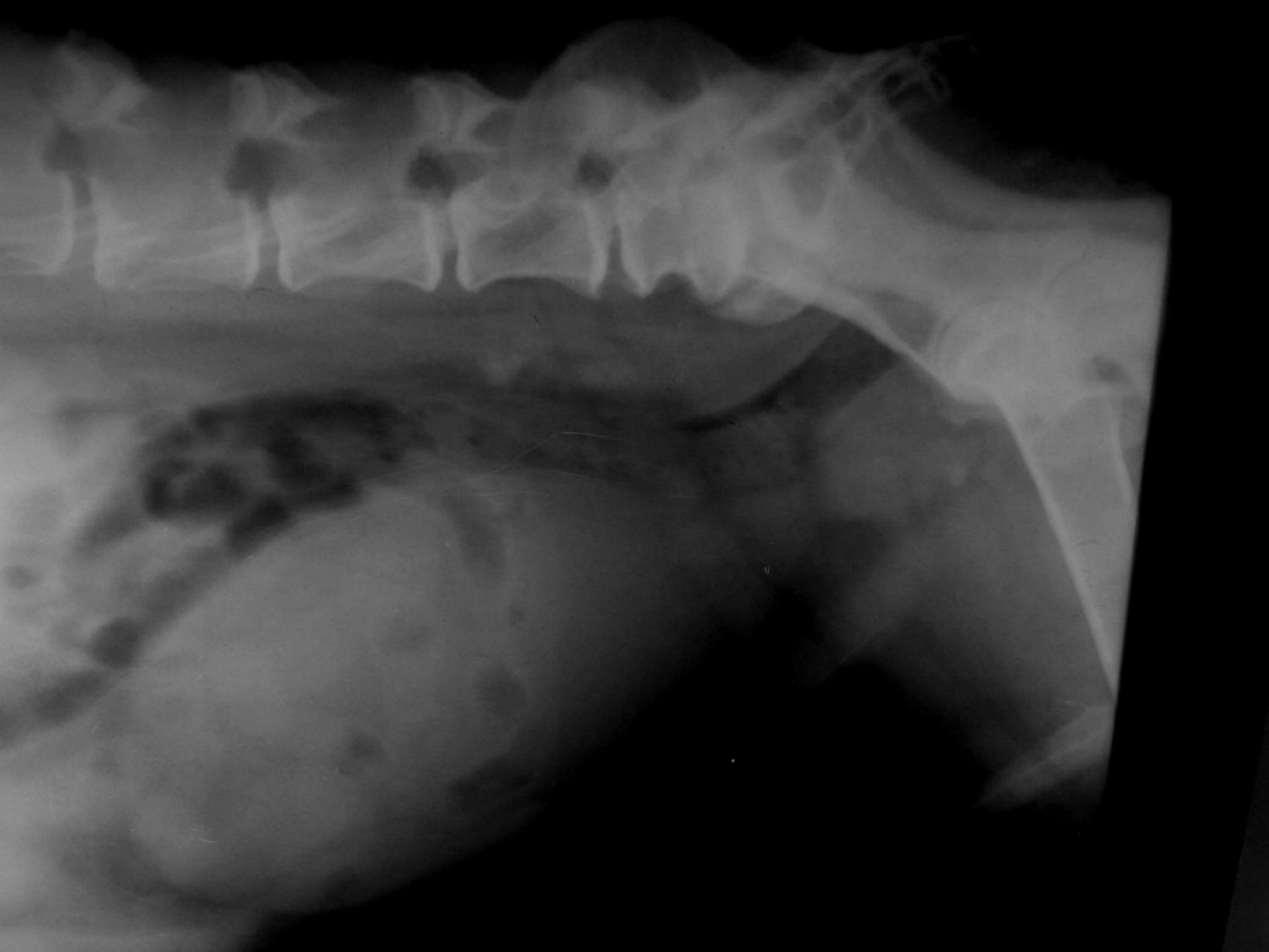

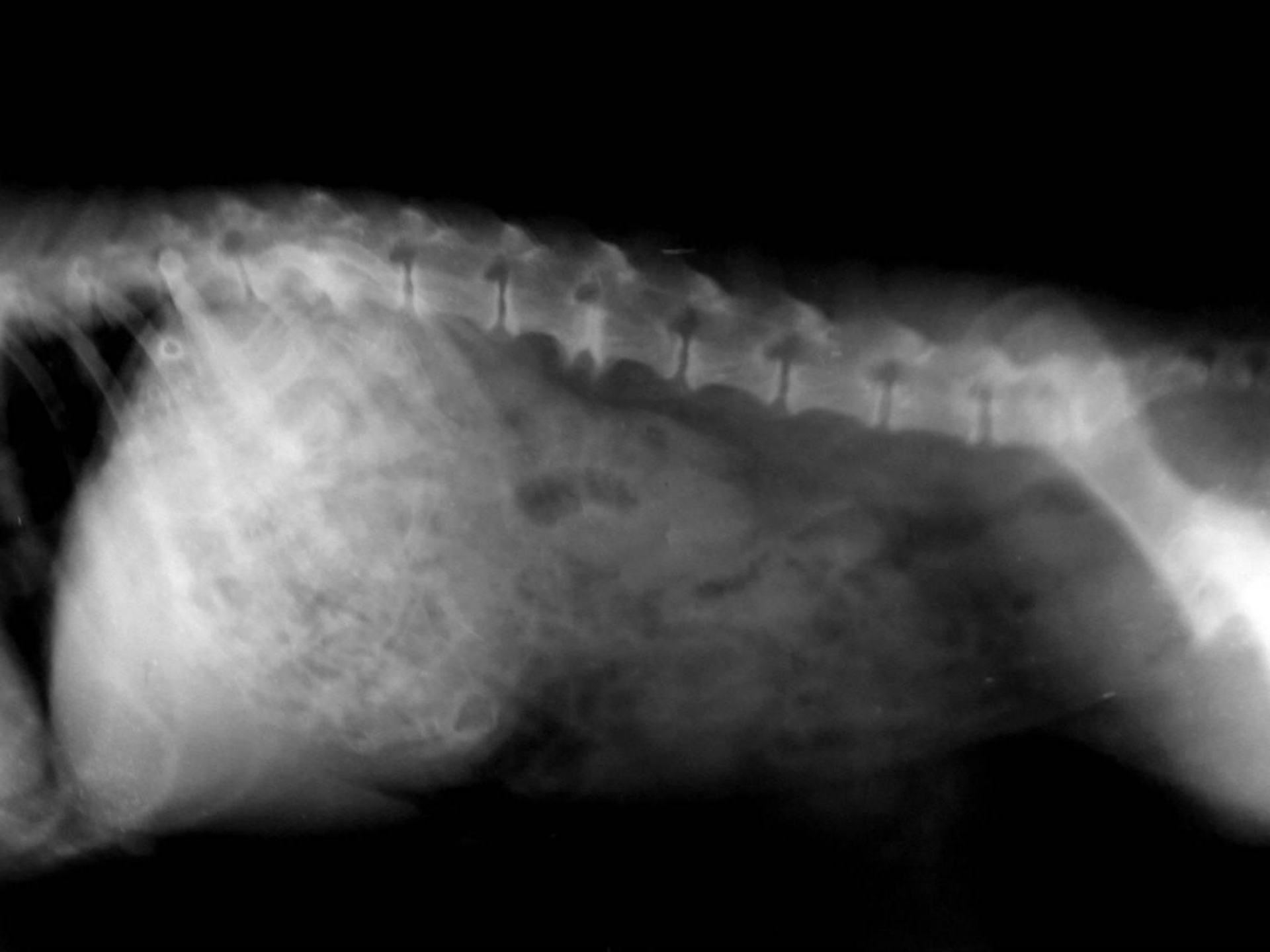

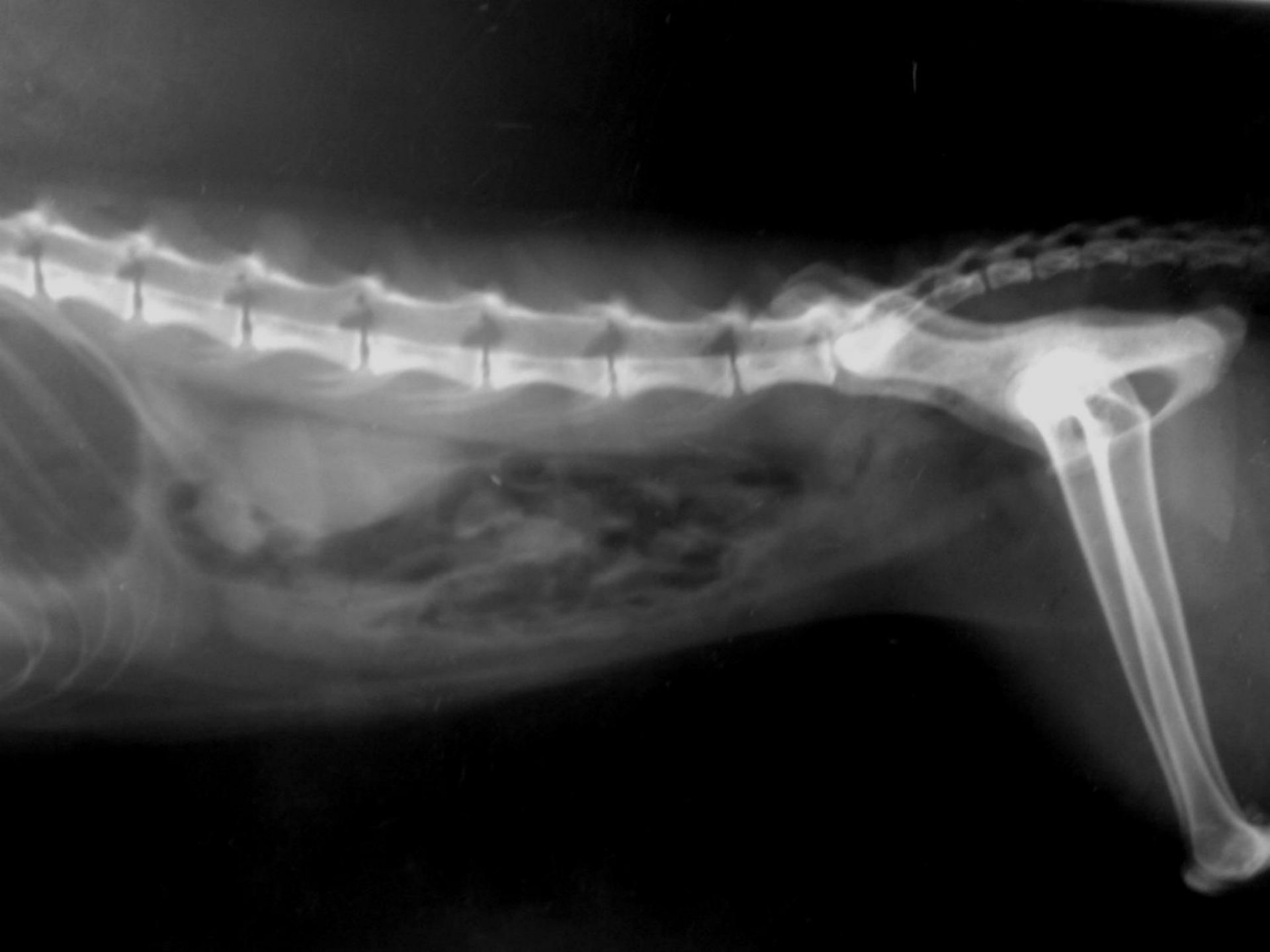

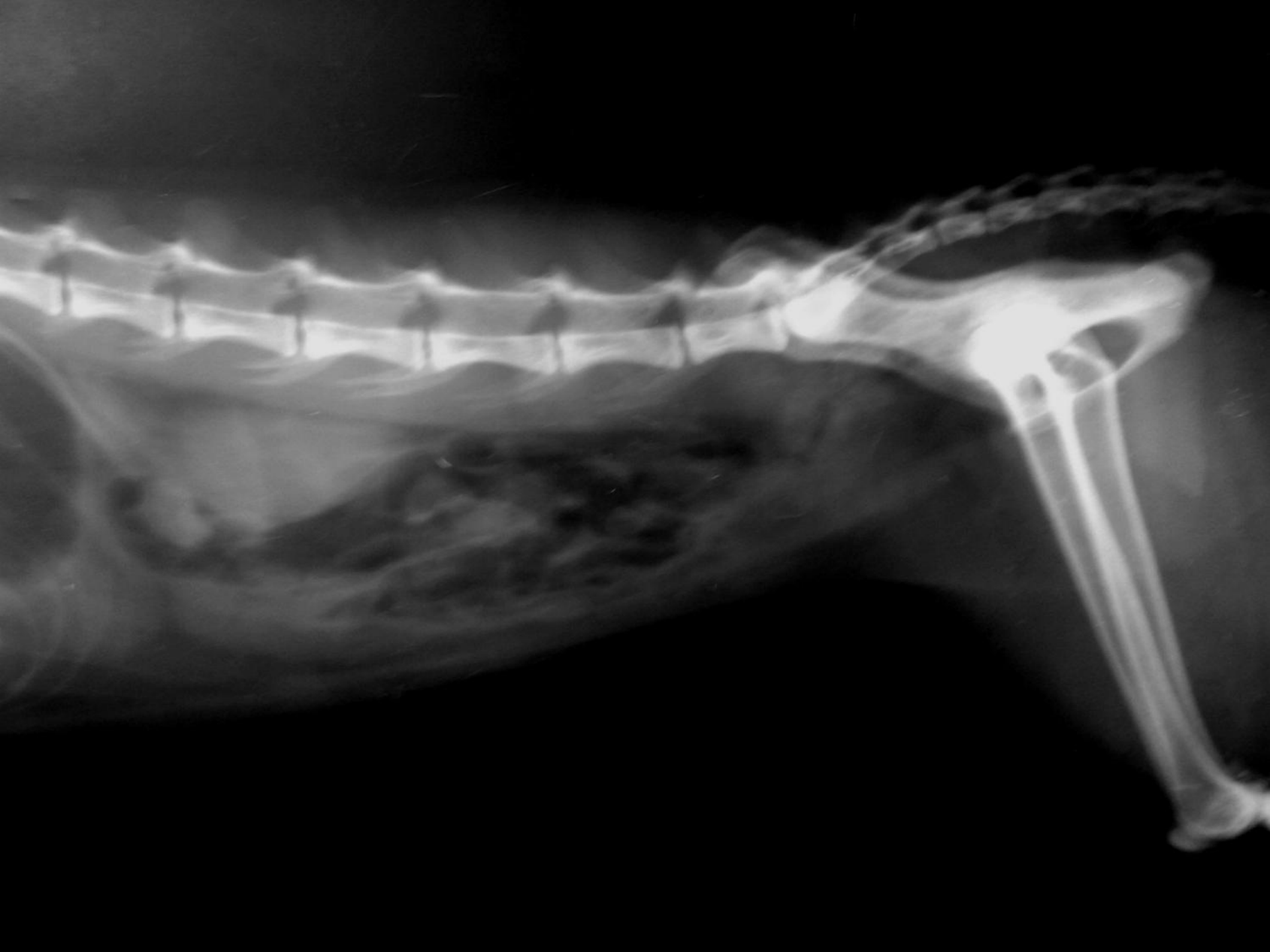

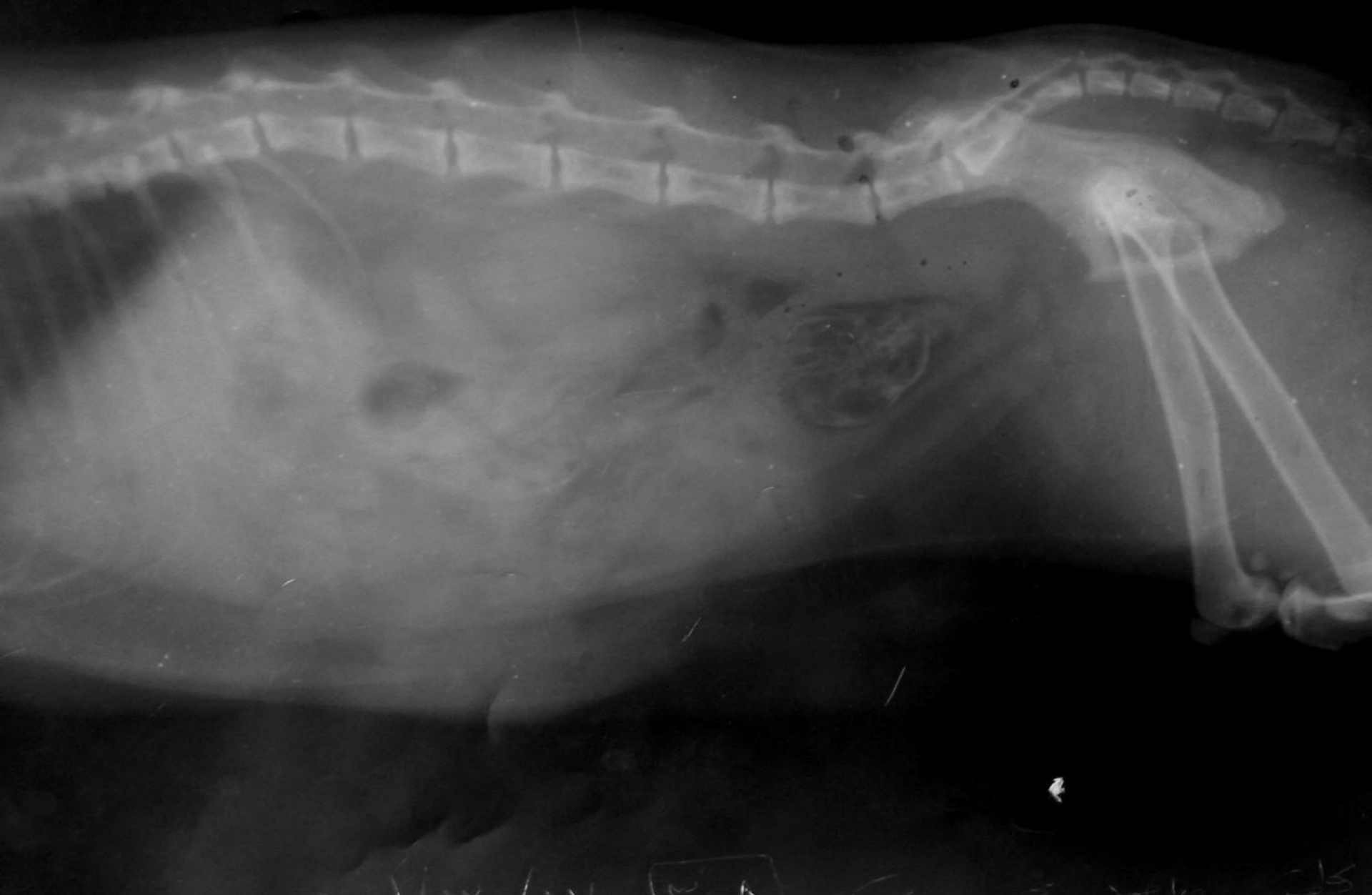

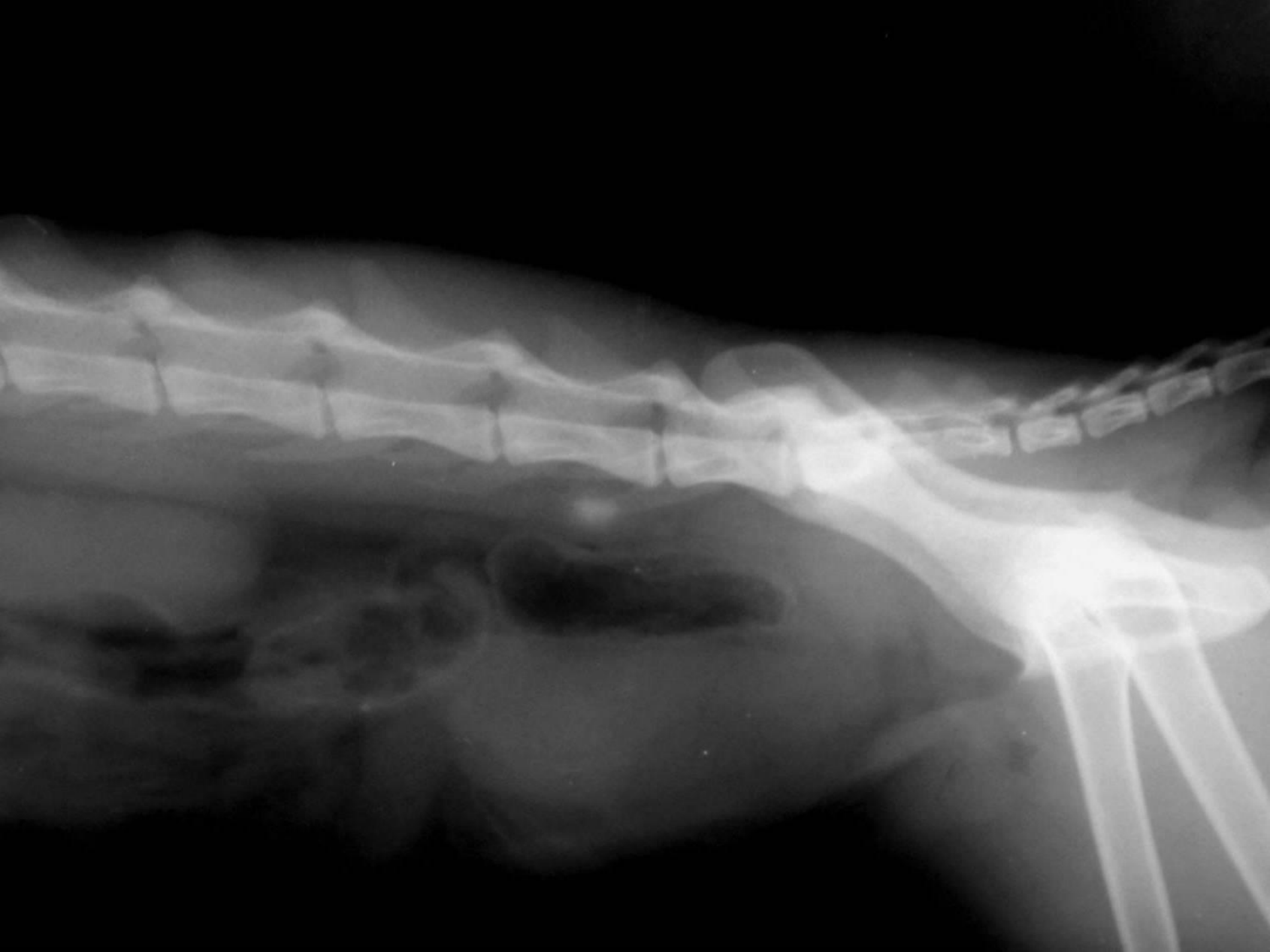

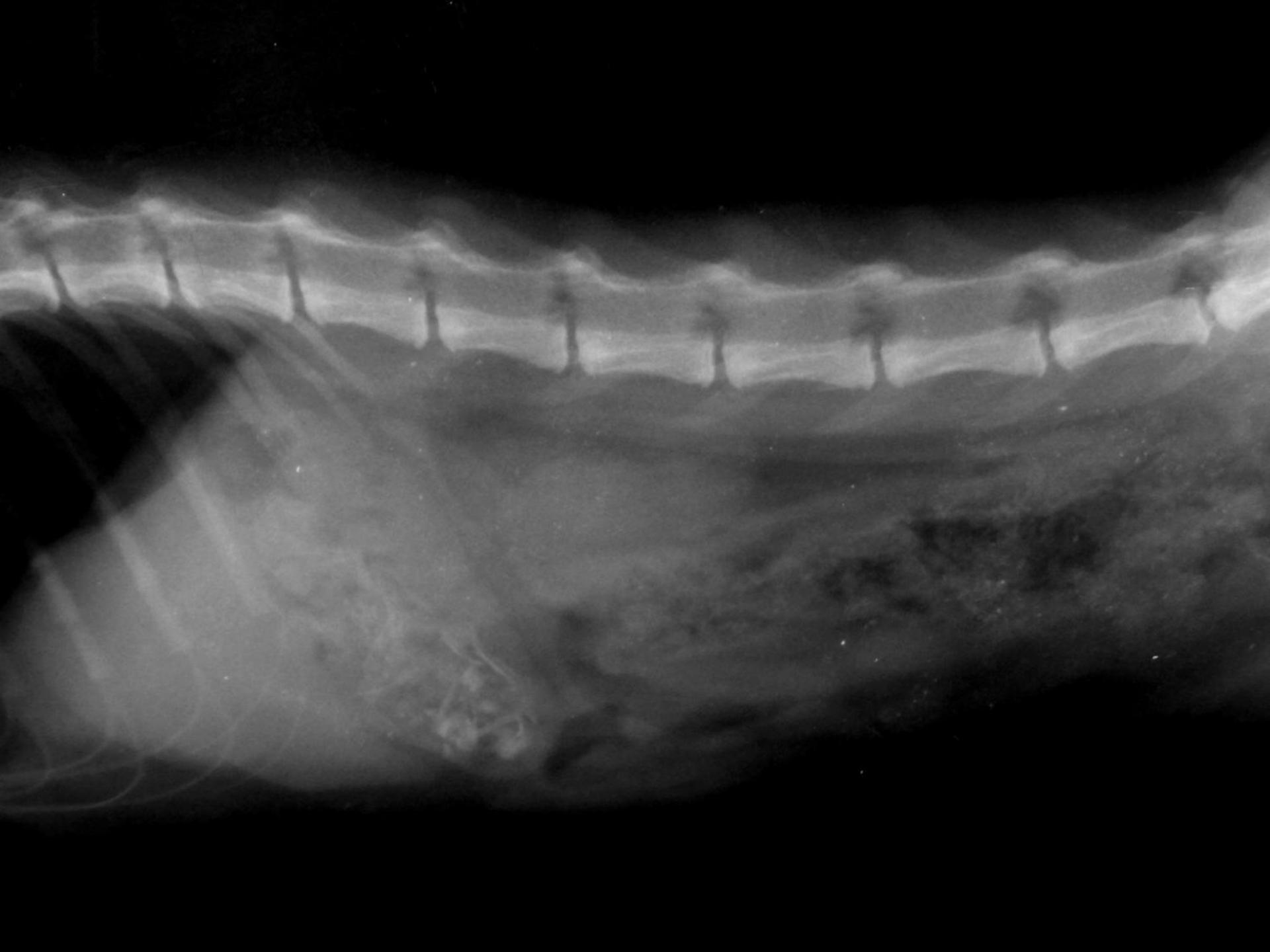

Rumen



