



Available online freely at www.isisn.org

Bioscience Research

Print ISSN: 1811-9506 Online ISSN: 2218-3973

Journal by Innovative Scientific Information & Services Network



RESEARCH ARTICLE

BIOSCIENCE RESEARCH, 2019 16(3): 000-000.

OPEN ACCESS

Mycoplasma haemolamae infection in *Camelus dromedarius* in Egypt.

Azza M. Tawfek¹ and Hussein M. Galal²

¹Department of Clinical Pathology, Faculty of veterinary Medicine, Cairo University, Giza, **Egypt.**

²Department of Microbiology, Faculty of veterinary Medicine, Cairo University, Giza, **Egypt**

*Correspondence: dr.azza.cp@gmail.com Accepted: 00 Nov 2019 Published online: 00 Nov 2019

This study was conducted on (82) collected blood samples from camels which obtained from abattoirs of Cairo governorate to study the presence of *Mycoplasma Haemolamae* which revealed that 31 (37.8 %) camels were infected with *Mycoplasma haemolamae*. The blood samples were examined for hematological and serum biochemical alterations associated with infected camel and positive samples were confirmed by polymerase chain reaction.

Keywords: *Mycoplasma Haemolamae*, Hematological alterations, Serum biochemical changes, Camel, PCR

INTRODUCTION

Mycoplasma haemolamae is formerly known as Eperythrozoonosis in camelids (Susan et al. 2010). *Mycoplasma haemolamae* showed similarities to other *Mycoplasma* spp. including *Mycoplasma wenyonii*, *Mycoplasma suis* and *Mycoplasma haemofelis* according to DNA sequence analysis of the 16s small subunit ribosomal RNA gene so, it classified within the mycoplasma genus as haemotrophic mycoplasmas (haemoplasmas). (Messick et al. 2002) (Pentecost et al. 2012)

Mycoplasma haemolamae known with its tropism for the red blood cells of camelids, it is a small gram negative bacteria, without a cell wall (Foley and Pedersen, 2001), it bind to red blood cell membrane of infected animal and it's a sensitive bacteria to tetracycline (Hoelzle, 2008) (Messick, 2004). Generally appear as coccoid or ring-shaped organisms that are found adherent to the periphery of erythrocytes, or free in the background of the blood smear. (Susan et al. 2009)

Infection with *Mycoplasma haemolamae* has the capability to impact the camelid industry by generating chronically infected camels without

clinical signs of disease with weight loss and inappetance (Susan et al. 2011). The [obvious](#) clinical signs of disease are generally observed in calves, stressed or immunocompromised animals and can include recumbency associated with haemolytic anaemia which can lead to animal death or a mild long standing anaemia, infertility and suppression of animal immunity. (Hoelzle, 2008) (Almy et al. 2006).

The mode of infection with *Mycoplasma haemolamae* in camelids is not clearly known, but blood sucking arthropods such as ticks are highly suspected (Almy et al. 2006). Experimentally, transfusion of infected blood with *Mycoplasma haemolamae* transmits this organism to the animal resulting in parasitemia. (Delgado and Timenetsky, 2001)

Mycoplasma haemolamae is widely spread all over the world and the prevalence rates with PCR based assays showing a range of 9.3-19.3% for camelids in South part of America and a prevalence of 18.6% of the overall population (Pentecost et al. 2012). Diagnosis was basically dependent on cytological evaluation of blood smears with molecular (PCR) based testing for

Mycoplasma haemolamae (Pentecost et al. 2012). These PCR assays overt accurate identification of infected animals regardless of the presence of clinical signs (Kaufmann et al. 2010).

Our study aimed to assess the hematological and biochemical alterations associated with *Mycoplasma Haemolamae* in naturally infected camels in Egypt, with subsequently confirmation using PCR technique

MATERIALS AND METHODS

Animals:

Eighty-two blood samples were collected from camels which obtained from abattoirs of Cairo governorate. We collect two types of blood samples from (Jugular vein). The first one collected in EDTA for hemogram evaluation and PCR assessment. The second one was collected in plain centrifuge tube for clot and serum separation for studding of clinico-biochemical alterations.

Hematological examinations:

Hematological studies including erythrogram (red blood cell count, hematocrit and hemoglobin measurement), while Leucogram including total leucocyte count and differential leucocytic count (Feldman et al. 2000).

Biochemical examinations:

Serum biochemical evaluation for alterations in the level of glucose, serum total proteins and albumin (Dumas and Biggs, 1972), creatinine (Tabacco et al., 1979) and BUN concentrations (Fabiny and Ertingshausen, 1971), evaluation for changes occurs in some liver enzymatic activities as alanine amino transferase (ALT) (Reitman and Frankel, 1957), aspartate amino transferase (AST) (Tietz, 1986), alkaline phosphatase (ALP) (Dumas and Biggs 1972) with gamma glutamyl transferase (GGT) (Doumas et al. 1973) all tested with reagent kits supplied by StanBio Laboratories incorporation, USA.

Reference strain

The reference sample of *Mycoplasma haemolamae* was collected from cases of chronic anaemia in camels and identified by PCR in Microbiology Department, Faculty of Veterinary medicine, Cairo University.

PCR analysis

DNA extraction.

Qiagen DNA blood minikit (Qiagen) according to the manufacturer's instructions were used for DNA extraction from EDTA- blood samples. DNA concentration and degree of its purity was measured using absorbance ratio between 260/280 nm (Nanodrop, Thermo Scientific, USA).

PCR assays.

Extracted DNA from examined samples was tested for the presence of *Mycoplasma haemolamae*. 1000-bp fragment of the 16S rRNA gene was amplified using oligonucleotides 16s munivF (5'-AGA CTC CTA CGG GAG GCA GCA-3') and 16s munivR (5'-ACT AGC GAT TCC GAC TTC ATG-3') according to Alberto et al. (2006). Amplification was performed in a DNA thermalcycler-Perkin Elmer/Cetus Resarch, USA. For 16S rRNA gene PCR, the initial denaturation was performed at 94°C for 9 min, followed by 35 cycles at 94°C for 45 s, 60°C for 60 s, and 72°C for 90 s, with a final extension at 72°C for 5 min. The amplicons were electrophoresed in 2% agarose gel incorporated with ethidium bromide and visualized using a UV transilluminator.

Statistical analysis:

Mean and standard error of mean (Mean±SE) were determined. The difference in means was tested for significance by using Statistics by Student's t test according to Sendecor and Cochran (1982).

RESULTS

Table 1: Hematological parameters of camel *Mycoplasma haemolamae* negative and positive groups.

Hematological parameters	<i>Mycoplasma haemollama</i> negative	<i>Mycoplasma haemollama</i> positive
PCV(%)	34.66 ±2.18	26.37± 2.25*
Hb (g/dl)	10.33±2.02	8.72±1.64*
RBCs(×10 ⁹ /µl)	11.03 ±1.28	8.60 ±1.25*
MCV(FI)	31.4 ± 3.08	29.59±2.10*
MCHC (g%)	39.45 ± 3.91	28.03 ±1.14*
TLC(×10 ³ /µl)	9.86±1.05	13.95 ±1.07*
Neutrophil (×10 ³ /µl)	7.25 ±3.43	9.03 ±2.34*
Lymphocyte (×10 ³ /µl)	1.57 ± 0.24	3.42 ± 0.15*
Monocyte (×10 ³ /µl)	0.60 ±0. 04	0.76 ±0. 08
Eosinophil (×10 ³ /µl)	0.43 ±0.03	0.52 ±0.06

* represents significantly different between *Mycoplasma haemolamae* negative and positive groups at probability P< 0.05.

Table 2: Serum biochemical parameters of camel *Mycoplasma haemolamae* negative and positive groups.

Biochemical parameters	<i>Mycoplasma haemolamae</i> negative	<i>Mycoplasma haemolamae</i> positive
Glucose (mg/dl)	76.25 ± 6.25	39.58 ± 4.15*
T.protein (g/dl)	9.56 ± 1.15	6.28 ± 2.13*
Albumin(g/dl)	4.54 ± 0.30	2.34 ± 0.53*
globulins(g/dl)	4.62 ± 0.56	3.95 ± 1.08
A/G	0.93 ± 0.32	0.59 ± 0.11*
AST(U/L)	80.28 ± 23.71	79.7 ± 21.43
ALT(U/L)	23.1 ± 4.57	22.82 ± 3.71
ALP(U/L)	49.95 ± 11.14	47.89 ± 15.02
GGT(U/L)	24.36 ± 5.38	25.46 ± 6.54
BUN(mg/dl)	46.58 ± 8.11	49.21 ± 6.97
Creatinine(mg/dl)	1.72 ± 0.32	1.58 ± 0.26

* represents significantly different between *Mycoplasma Haemolamae* negative and positive groups at probability $P < 0.05$.

Hematology

Examination of 82 camels using Giemsa-stained blood smears revealed that 31 (37.8 %) camels were infected with *Mycoplasma haemolamae*.

Numerous small, epicellular and coccoid to ring shaped structures consistent in appearance with *Mycoplasma haemolamae* were present on the surface of infected red blood cells or freely in the background single or in clusters (Fig 1, 2).

Mean values of the hemogram of camel groups are illustrated in table (1). Comparing the

mean values of *Mycoplasma haemolamae* positive group of camels with those values of *Mycoplasma haemolamae* negative group, PCV, Hb concentration, RBCs count and red blood cell indices (MCV and MCHC) values showed significant decreases. Microscopical examination of the stained blood film showed macrocytosis, poikilocytosis, anisocytosis (Fig.3) with nucleated erythrocytes in positive group. Additionally, leucocytosis, neutrophilia with lymphocytosis were noticed in *Mycoplasma haemolamae* positive group.

PCR detection of *Mycoplasma* spp

Of 31 hematologically positive samples collected from camels 100% were positive for the presence of 16S rRNA gene of *Mycoplasma* spp. (Fig. 4a &b)

Results of different biochemical parameters:

Statistical analysis of different biochemical parameters in serum of camel groups are illustrated in table (2). Comparing the mean values of *Mycoplasma haemolamae* positive group with those values of *Mycoplasma haemolamae* negative group exhibited significant hypoglycemia, hypoproteinemia, hypoalbuminemia with decrease in A/G ratio and insignificant changes in both hepatic biomarkers as well as renal biomarkers.

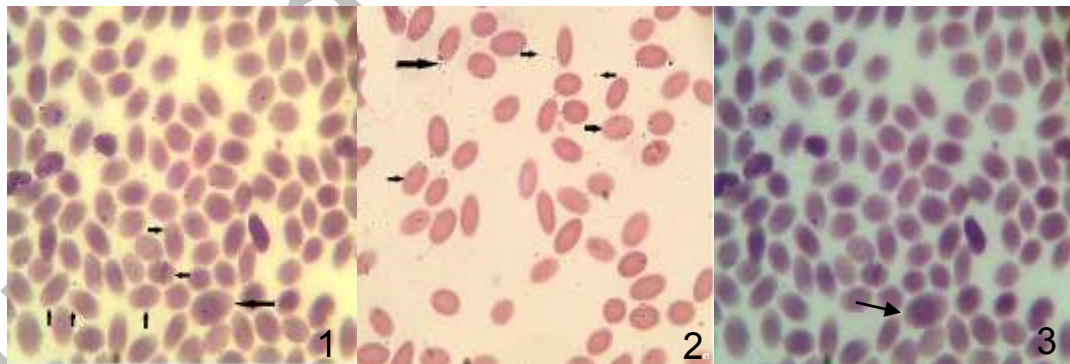

Figure. 1 & 2 Light micrograph of *Mycoplasma haemolamae* found individually and in chains surrounding and on the surface of red cells. Note the rod-shaped, spherical, and ring shaped forms. Fig. 3 Light micrograph of *Mycoplasma haemolamae* showed macrocytosis (black arrow), poikilocytosis and anisocytosis

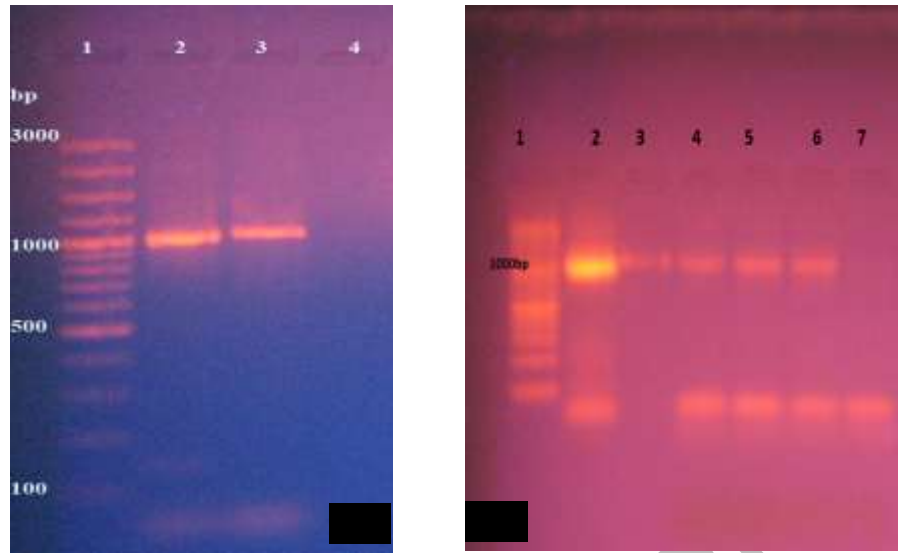

Fig. 4 Gel electrophoresis of *Mycoplasma* spp. 16S rRNA PCR

Lane 1(a&b): Size marker (in base pairs, bp).lane 2(a), Lanes 3-6(b) positive samples. Lanes 3(a) and 2 (b) positive controls. Lanes 4(a) and 7(b) negative controls

Discussion:

Hemoplasmas silently infecting animals and lead to disease only in stressed conditions (Messick, 2004). In our study, thirty one (37.8%) from eighty two examined camels was found infected with *Mycoplasma haemolamae*. Most of the positive animals appear to be subclinically infected without any clinical signs. The infection turned to clinical as the infected animal lies under any stress factors or as result of secondary infection (Crosse et al., 2012). In recent researches the infection rate was 29 % in alpacas in England (Crosse et al. 2012), 18.4 % in Peruvian alpacas and llamas, 9.26 % in Chilean alpacas (Susan et al. 2010) with 12 % reported in llamas in the USA (McLaughlin et al., 1990).

Diagnosis of Hemoplasmas was firstly depending on microscopic examination of stained blood film during acute phase of infection with marked bacteremia (almost all of red blood cells being infected). However, the sensitivity of a blood film examination is mostly less than 20% in cases of chronic infection, stain precipitates and Howell-Jolly bodies in examined blood film effect on the specificity of a blood smear examination (Maggi et al., 2013) but in our study all cytologically positive samples are PCR positive with 100%.

Hemotropic mycoplasmas are the causative agents of infectious anemia in many vertebrate

animals worldwide (Willi et al., 2006), by colonise and replicate on red blood cells which may decreased life span of erythrocytes causing severe anemia in acute infected animals (Ana et al. 2012), or due to changes occurred in erythrocyte that stimulate the host immune response leading to hemolysis of infected cells (Lascola et al., 2009). Hematological parameters showed microcytic hypochromic mild regenerative anemia in *Mycoplasma haemolamae* positive group as *Mycoplasma haemolamae* considered as a nutrient scavenger that parasitize the erythrocytes of the infected camels that can lead to haemolysis of RBC's secondary to colonization and replication of *Mycoplasma haemolamae* on RBC's (Crosse et al., 2012).

Bacteraemia with *Mycoplasma haemolamae* was identified by cytological evaluation of blood smears of infected animals and observed as numerous coccoid and ring shaped, epicellular, basophilic organisms that attach to the surface of host erythrocytes and freely in the background. Significant leukocytosis with lymphocytosis was observed in infected camels which may be attributed to ability of mycoplasmas to establish chronic infections and produce super antigens, which bind directly to major histocompatibility complex molecules which stimulate large numbers of lymphocytes (Cole and Alkins, 1991, Messick, 2004).

Infected camels showed significant hypoglycemia, hypoproteinemia as well as hypoalbuminemia. Hypoglycaemia may be result when glucose utilization by mycoplasma is greater than gluconeogenesis by infected animal (Almy et al. 2006), or due to exaggeration for the glycolytic activity of infected erythrocyte (Sutton, 1977). Hypoglycemia usually come in parallel to *Mycoplasma* infection in many species including camelids (McLaughlin et al. 1990) and lambs (Burkhard and Garry, 2004).

Moreover, hypoproteinemia is common finding in diseased camels especially with long standing disease process and decrease in albumin level is even more common due to the relative lack of alpha globulin, so decrease in one usually means decrease in the other (Cebra et al., 2014).

CONCLUSION

From the present study, it is concluded that mycoplasma is clearly noticed though cytological examination of infected blood film but it's in need for more advanced techniques, as PCR amplification and sequencing of DNA, which facilitated the diagnosis for mycoplasma haemolamae infection.

CONFLICT OF INTEREST

The authors declared that present study was performed in absence of any conflict of interest.

ACKNOWLEDGEMENT

[Add acknowledgment here](#)

AUTHOR CONTRIBUTIONS

[Add contribution of each author \(with abbreviated name\) here. For example WEP designed and performed the experiments and also wrote the manuscript. EW, OA, and IDJ performed animal treatments, flow cytometry experiments, tissue collection, and data analysis. AS and MR designed experiments and reviewed the manuscript. All authors read and approved the final version.](#)

Copyrights: © 2019 @ author (s).

This is an open access article distributed under the terms of the [Creative Commons Attribution License \(CC BY 4.0\)](#), which permits unrestricted use, distribution, and reproduction in any medium, provided the original author(s) and source are credited and that the original publication in this journal is cited, in accordance with accepted academic practice. No use, distribution or

reproduction is permitted which does not comply with these terms.

REFERENCES

- Alberto A, Addis MF, Cheessa B, Cubaddu T, Profiti M, Rosati S, Ruiu A, Pittau M, 2006. Molecular and antigenic characterization of a *Mycoplasma bovis* strain causing an outbreak of infectious kerato-conjunctivitis. *J.vet.diagn.Invest.*18:41-51.
- Almy FS, Ladd SM, Sponenberg DP, Crisman, MV, Messick JB, 2006. *Mycoplasma haemolamae* infection in a 4-day-old cria: support for in utero transmission by use of a polymerase chain reaction assay. *The Canadian veterinary journal.* 47:229-233.
- Ana MSG, Balazs T, Andrea PS, Naila CN, Janice EK, Joanne BM, 2012. Genome sequence of 'Candidatus *Mycoplasma haemolamae*' strain purdue, a red blood cell pathogen of alpacas (*Vicugna pacos*) and llamas (*Lama glama*). *J Bacteriol.*194 (22):6312–6313.
- Burkhard MJ and Garry F, 2004. Artifactual hypoglycemia associated with hemotrophic mycoplasma infection in a lamb. *Vet Clin Pathol.* 33(4): 244-248.
- Cebra C, Anderson DE, Tibary A, Van Saun RJ, Johnson LW, 2014. *Llama and Alpaca Care Medicine, Surgery, Reproduction, Nutrition, and Herd Health*, Ed 1. 2014 Saunders Elsevier Inc.
- Cole BC and Alkins CL, 1991. The *Mycoplasma* arthritis T-cell mitogen, MAM: a model superantigen. *Immunol Today.* 12: 271-276.
- Crosse P, Ayling R, Whitehead C, Szlodovits B, English K, Bradley D., Solano-Gallego L, 2012. First detection of 'Candidatus *Mycoplasma haemolamae*' infection in alpacas in England. *Veterinary Record*, <http://veterinaryrecord.bmj.com>.
- Delgado MO, Timenetsky J, 2001. Immunoblot profiles of sera from laboratory rats naturally infected with *Mycoplasma pulmonis* and technicians exposed to infected animal facilities. *Braz J Microbiol.* 32(4): 301-304.
- Doumas BT, Biggs HG, 1972. *Standard methods of clinical chemistry.* Academic Press New York. 7: 175.
- Doumas BT, Perry BW, Sasse EA, Straumfjord JV, 1973. *Clinical Chemistry.* 19: 984-993.
- Fabiny DL, Ertingshausen G, 1971. Automated reaction-rate method for determination of serum creatinine. *Clinical Chemistry.* 17: 696-700.

- Feldman BF, Zinkl JG, Jain NC, 2000. Schalm's Veterinary Hematology, Ed 5. Lea and Febiger Philadelphia, U.S.A.
- Foley JE, Pedersen NC, 2001. Candidatus *Mycoplasma haemominutum*, a low-virulence eperythrocytic parasite of cats. International journal of systematic and evolutionary microbiology. 51:815-817.
- Hoelzle LE, 2008. Haemotrophic mycoplasmas: Recent advances in *Mycoplasma suis*. Veterinary Microbiology. 130(3-4): 215-226.
- Kaufmann C, Meli ML, Hofmann-Lehmann R et al, 2010. First detection of "Candidatus *Mycoplasma haemolamae*" in South American Camelids of Switzerland and evaluation of prevalence. Berliner und Munchener tierarztliche Wochenschrift. 123:477- 481.
- Lascola K, Vandis M, Bain P, Bedenice D, 2009. Concurrent Infection with *Anaplasma phagocytophilum* and *Mycoplasma haemolamae* in a Young Alpaca. J Vet Intern Med. 23:379-382.
- Maggi RG, Sarah M C, Chelsea L T, Patricia E M, Mozayeni BR, Edward B B, 2013. Infection with Hemotropic *Mycoplasma* Species in Patients with or without Extensive Arthropod or Animal Contact. Journal of Clinical Microbiology. 51(10):3237-3241.
- McLaughlin BG, Evans CN, McLaughlin PS, 1990. An Eperythrozoon-like parasite in llamas. Journal of the American Veterinary Medical Association. 197:1170-1175.
- Messick JB, 2004. Hemotropic mycoplasmas (hemoplasmas): a review and new insights into pathogenic potential. Veterinary Clinical Pathology. 33 (1): 2-13.
- Messick JB, Walker PG, Raphael W, et al, 2002. Candidatus *mycoplasma haemodidelphidis* sp. nov., 'Candidatus *mycoplasma haemolamae*' sp. nov. and *Mycoplasma haemocanis* comb. nov., haemotrophic parasites from a naturally infected opossum (*Didelphis virginiana*), alpaca (*Lama pacos*) and dog (*Canis familiaris*): phylogenetic and secondary structural relatedness of their 16S rRNA genes to other mycoplasmas. International journal of systematic and evolutionary microbiology. 52:693-698.
- Pentecost RL, Marsh AE, Niehaus AJ, Daleccio J, Daniels JB, Rajala-Schultz PJ, Lakrtiz J, 2012. Vertical transmission of *Mycoplasma haemolamae* in alpacas (*Vicugna pacos*). Small Ruminant Research. 106 (2-3):181-188.
- Reitman S and Frankel S, 1957. A colorimetric method for determination of oxaloacetic transaminase and serum glutamic pyruvic transaminase. American Journal of Clinical Pathology. 28: 56-63.
- Sendecor GW and Cochran WG, 1982. Statistical Methods. Ed 6. Iowa Univ. Press, Ames, USA.
- Susan JT, Boeder LJ, Cebra CK. et al, 2009. Use of a polymerase chain reaction assay to study response to oxytetracycline treatment in experimental Candidatus *Mycoplasma haemolamae* infection in alpacas. Am J Vet Res .70:1102-1107.
- Susan JT, Boeder LJ, Lubbers S et al, 2011. Investigation of *Mycoplasma haemolamae* infection in crias born to infected dams. The Veterinary Record. 168:380a.
- Susan JT, Lisa B, Carolina R P, Virgilio A, 2010. Prevalence of *Mycoplasma haemolamae* infection in Peruvian and Chilean llamas and alpacas. J Vet Diagn Invest. 22:766-769.
- Sutton RH, 1977. The effect of Eperythrozoon ovis infection on the glucose level and some acid-base factors in the venous blood of sheep. Aust Vet J. 53 (10):478-481.
- Tabacco A, Meiattini F, Moda E, Tarli E, 1979. Simplified enzymic/colorimetric serum urea nitrogen determination. Clinical Chemistry. 25: 336-337.
- Tietz NW, 1986. Text Book of Clinical Chemistry. Philadelphia: WB Saunders.
- Willi B, Boretti FS, Baumgartner C, Cattori V, Meli ML, Doherr MG, Reusch CE, Hofmann-Lehmann R, 2006. Feline hemoplasmas in Switzerland: identification of a novel species, diagnosis, prevalence, and clinical importance. Schweiz Arch Tierheilkd. 148(3):139-140.